

# IMPLANT

PRE OPERATIVE PHOTOGRAPH- PARTIALLY EDENTULOUS 32



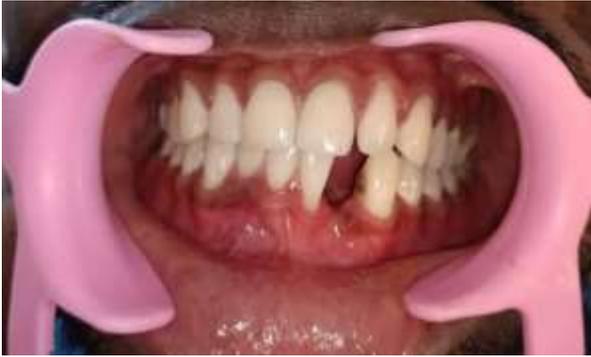

EXTRACTION OF 41, 31



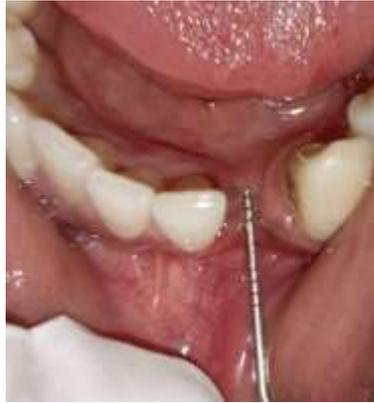

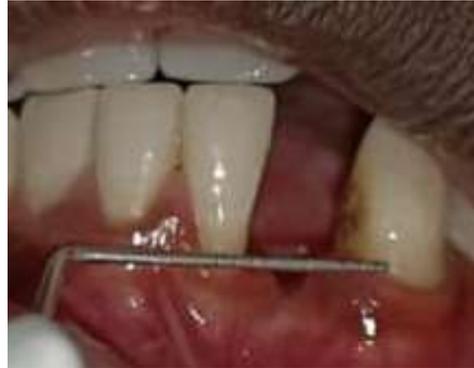

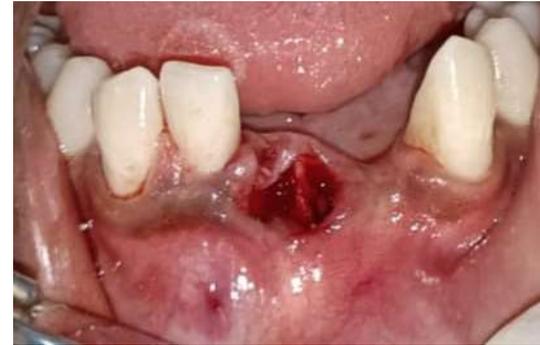

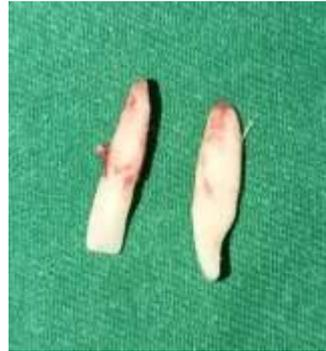

IMPLANT PLACEMENT DONE IN 41, 32



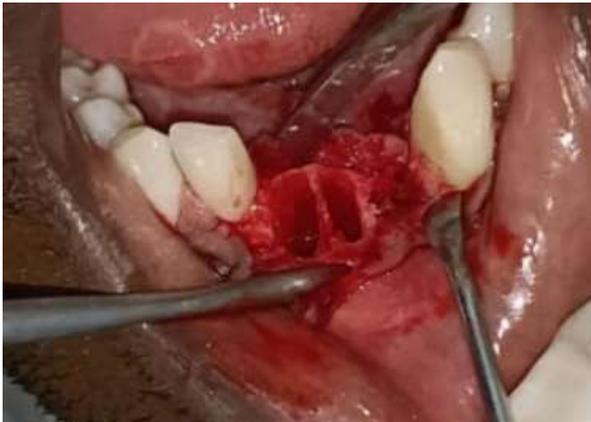

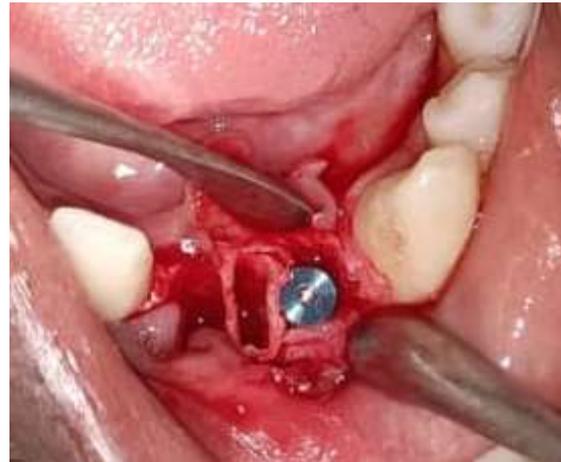

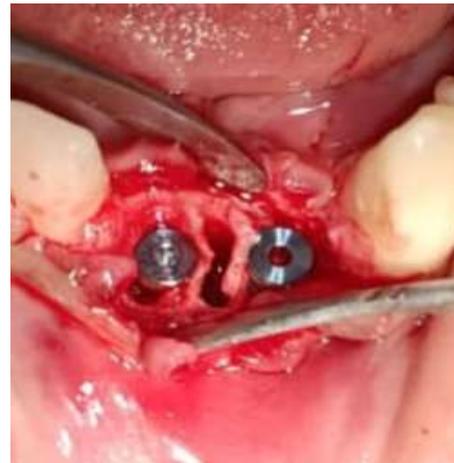

BONE GRAFTS PLACED



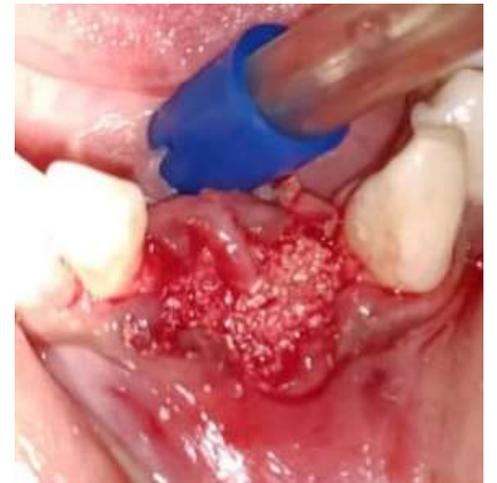

SUTURES PLACED



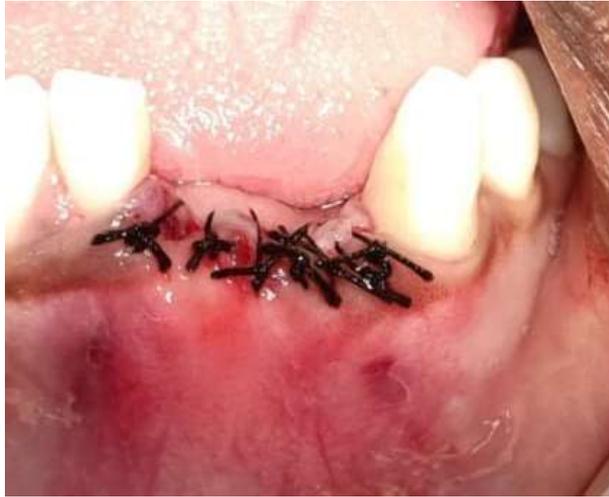

POST OPERATIVE RADIOGRAPH



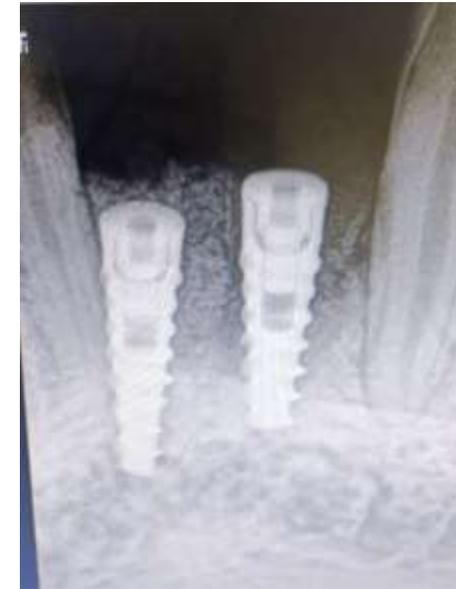

TEMPORARY CROWN GIVEN IN 41,31,32



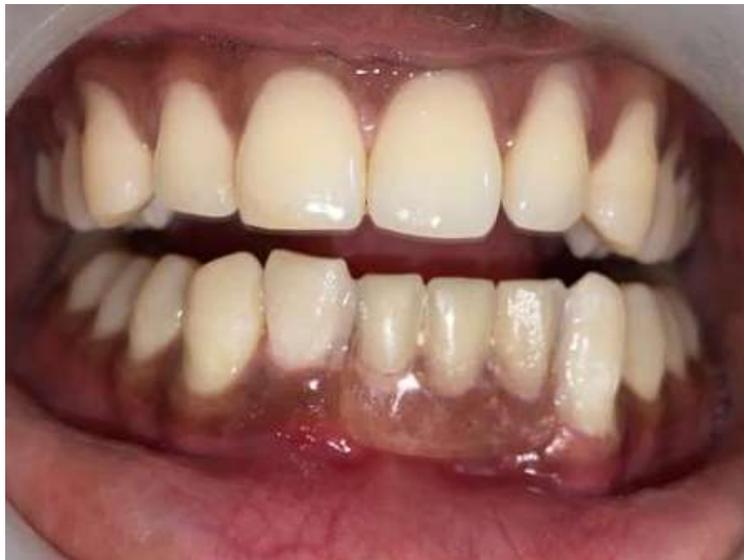

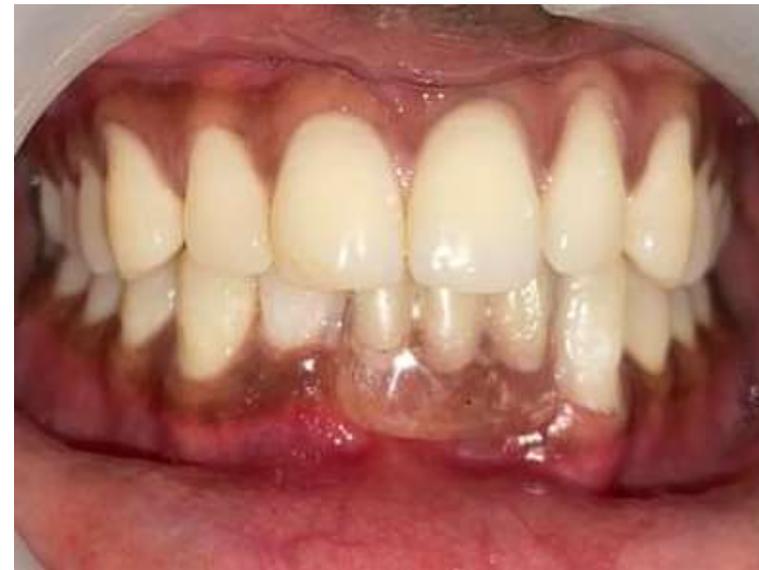

# RIDGE SPLIT WITH IMPLANT PLACEMENT



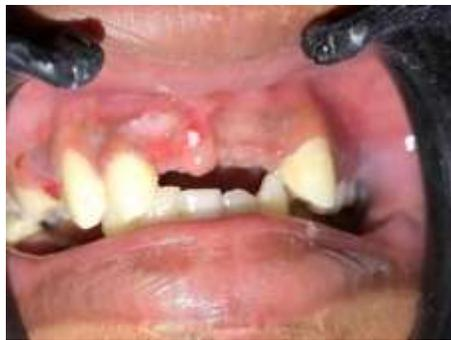

Pre operative image



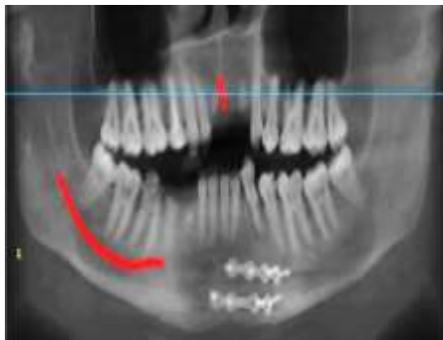

Pre operative radiograph



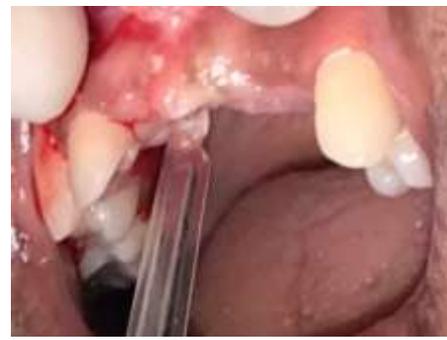

Crestal incision irt 11,21,22



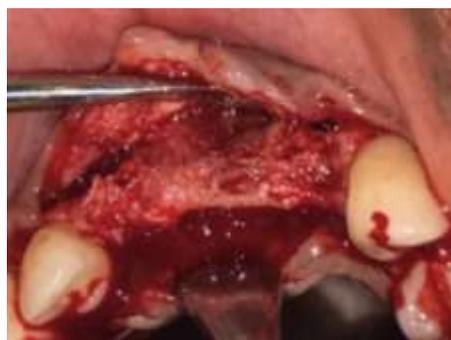

Full thickness flap elevated



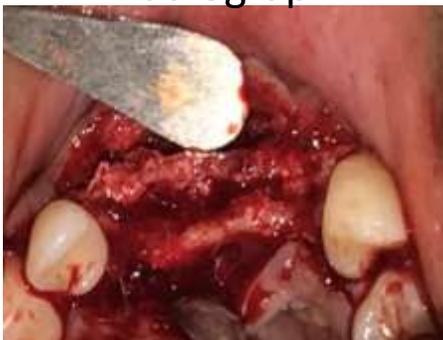

Ridge split done irt 11,21,22



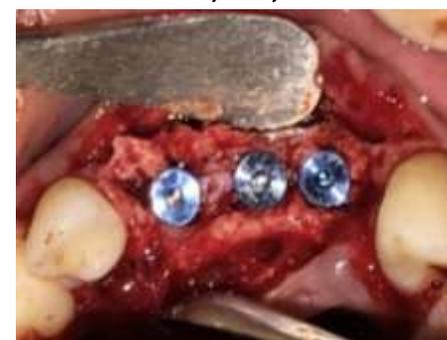

Three implants of size 3.75x13 placed



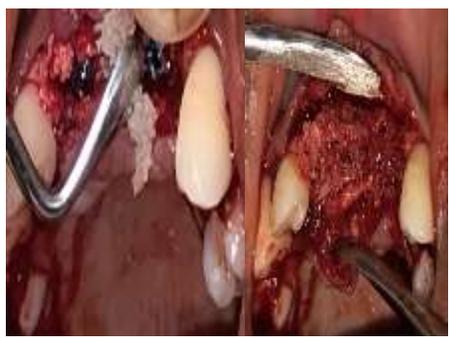

Allograft placed



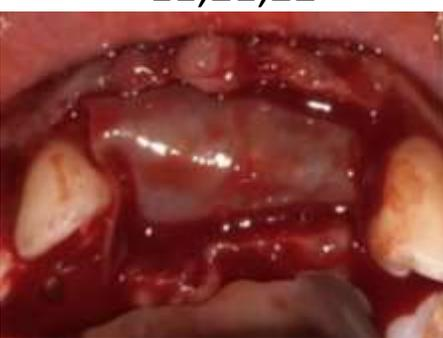

Resorbable collagen membrane placed



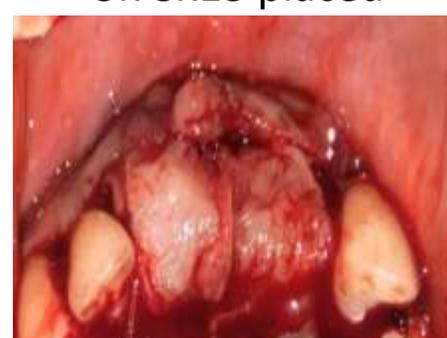

PRF placed irt 11,21,22



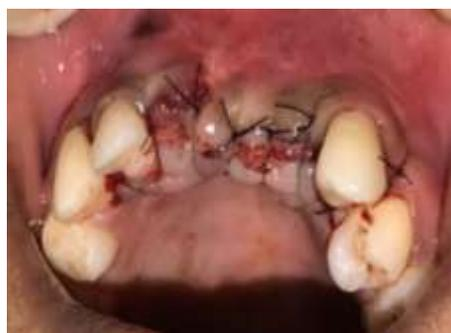

Sutures placed



Post operative radiograph



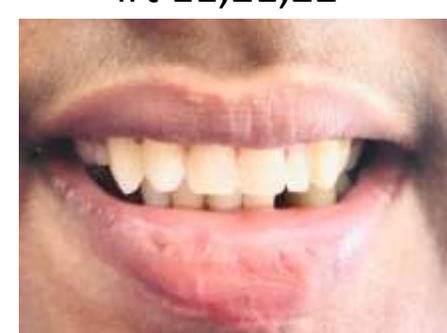

Temporary prosthesis given

# DIRECT SINUS LIFT WITH IMPLANT PLACEMENT



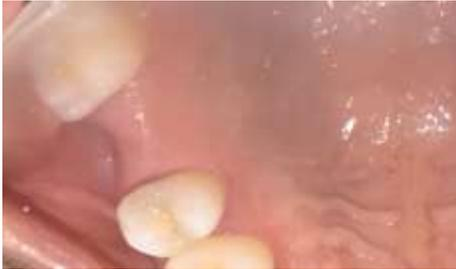

Pre operative image



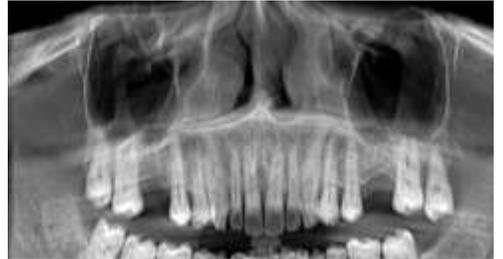

Pre operative radiograph



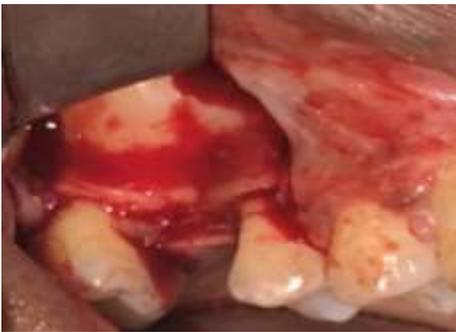

Full thickness flap elevated



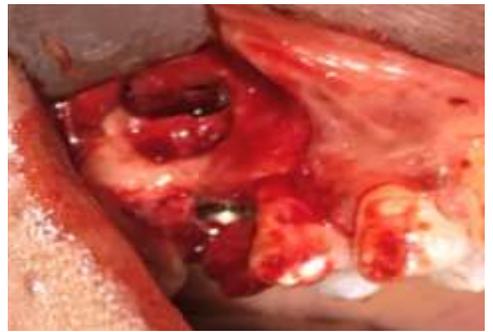

Sinus floor elevated



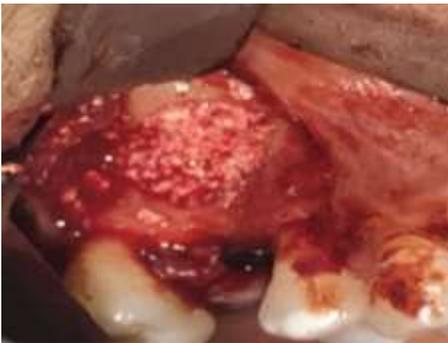

Bone graft placed



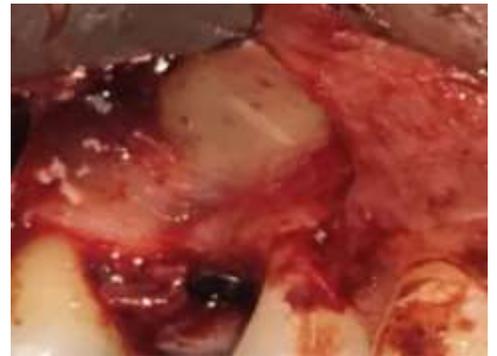

PRF placed



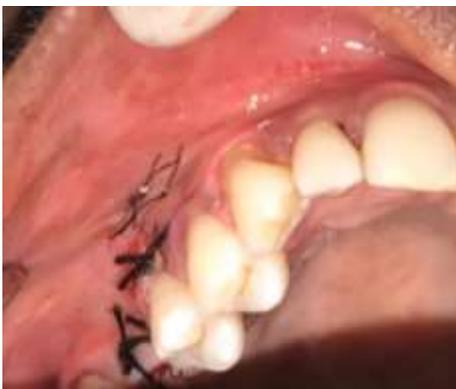

Sutures placed



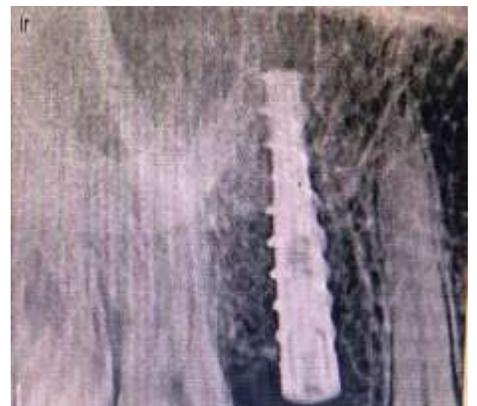

Post operative radiograph

# IMMEDIATE IMPLANT

preoperative photograph



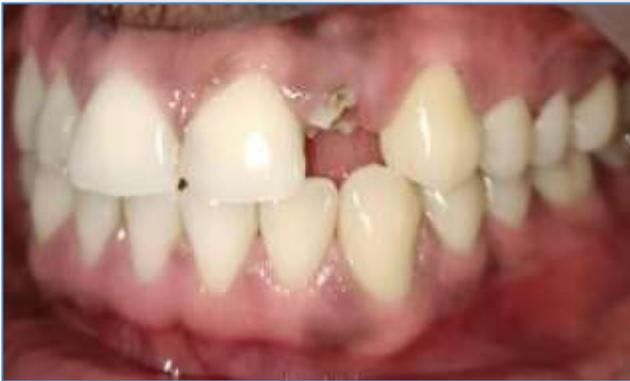

PREOPERATIVE RADIOGRAPH



ROOT STUMP 22



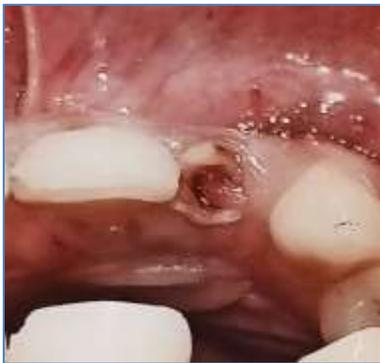

EXTRACTED 22



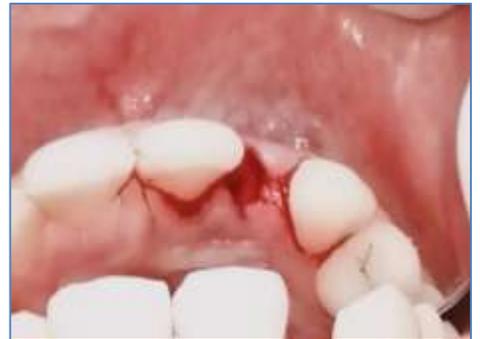

EXTRACTED TOOTH

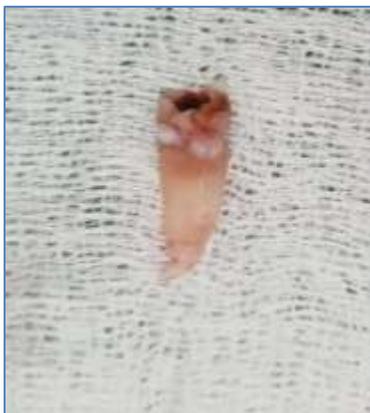

PILOT DRILL PLACED



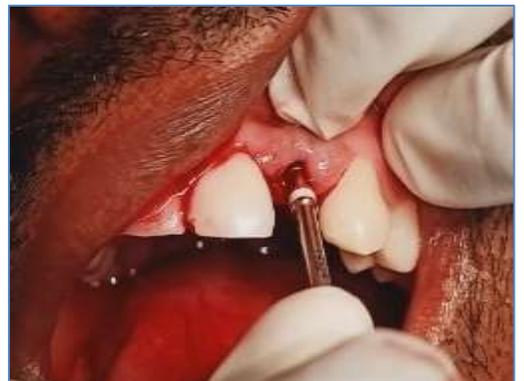

# IMMEDIATE IMPLANT

IMPLANT PLACED



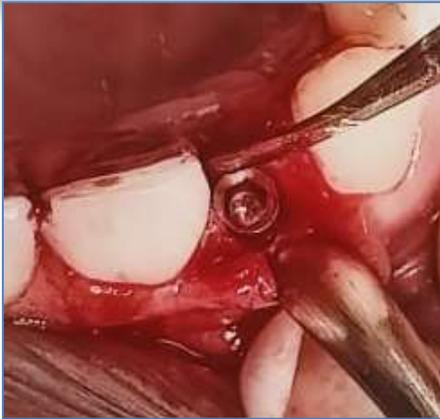

HEALING CAP PLACED



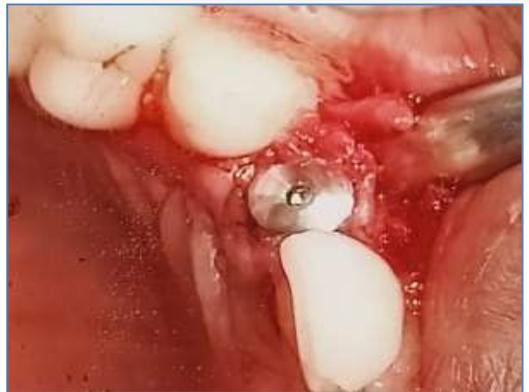

PRF PLACED



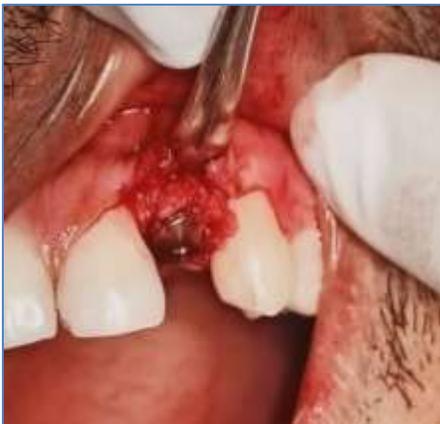

SUTURING DONE



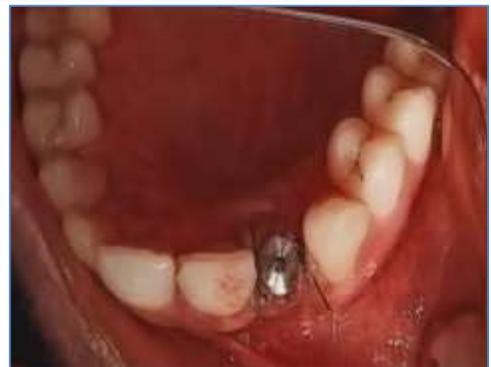

POST OPERATIVE RADIOGRAPH



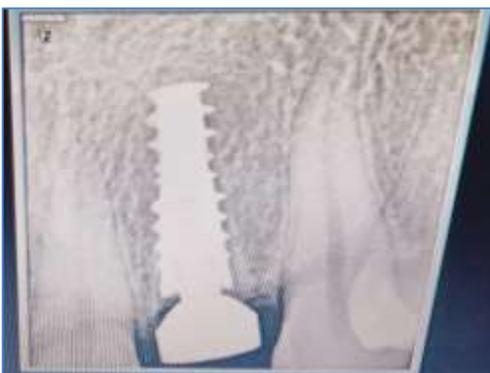

AFTER HEALING



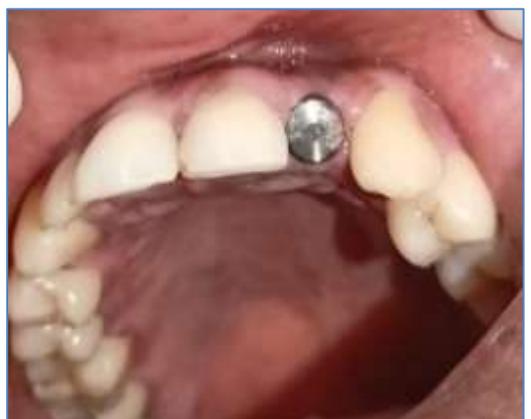

# IMMEDIATE IMPLANT

AFTER HEALING



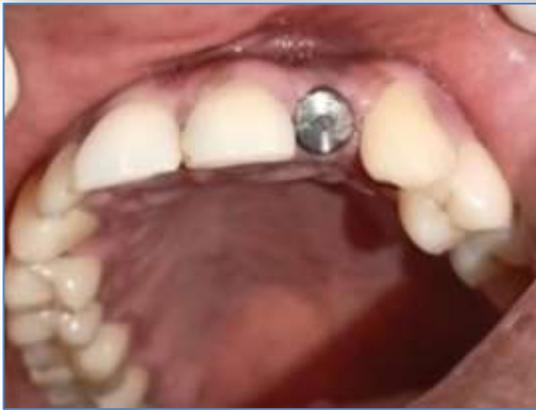

ABUTMENT PLACED  
BUCCAL VIEW



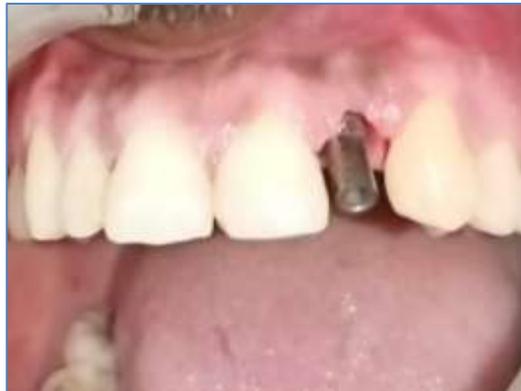

COMPOSITE PLACED



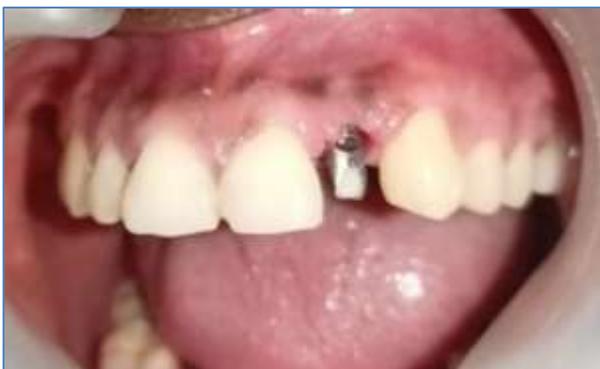

HEALING CAP REMOVED



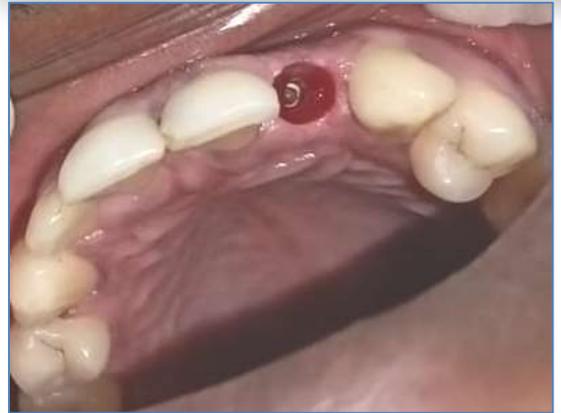

ABUTMENT PLACED  
OCCLUSAL VIEW



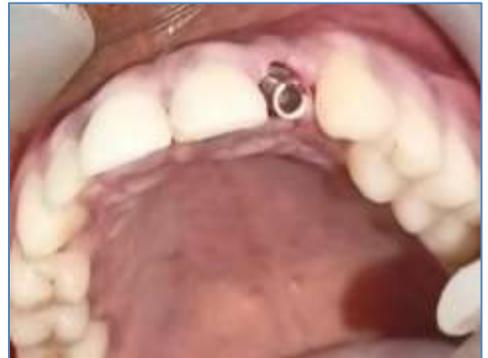

TEMPORARY CROWN  
PLACED



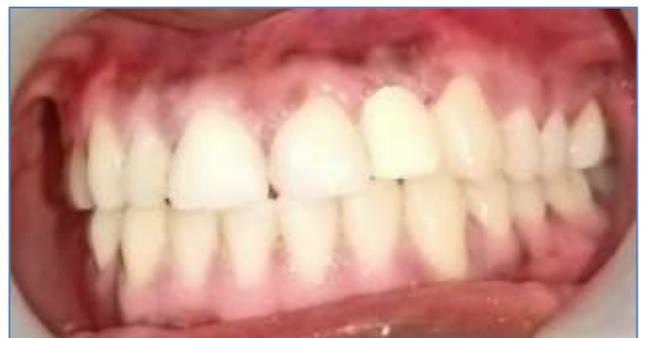

# MAXILLARY SINUS LIFT WITH IMPLANT

Preoperative photographs



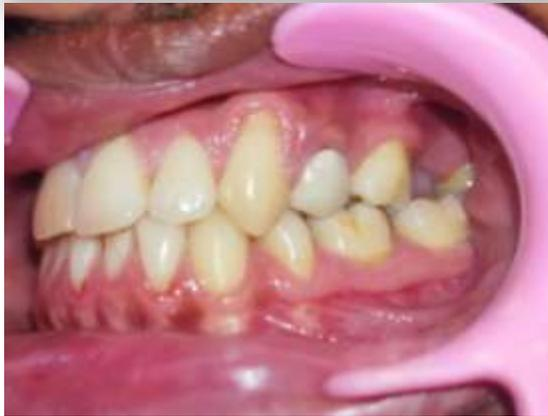

PREOPERATIVE IOPA



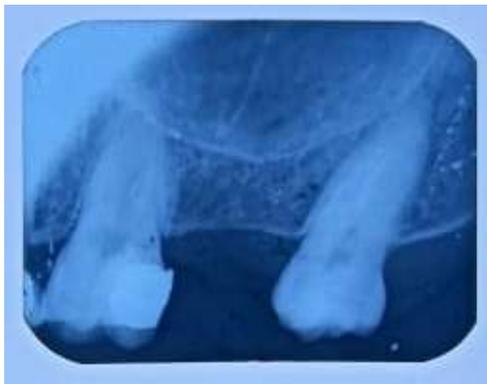

CRESTAL INCISION



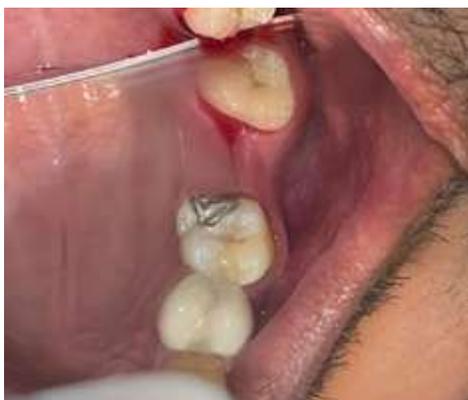

preoperative photograph



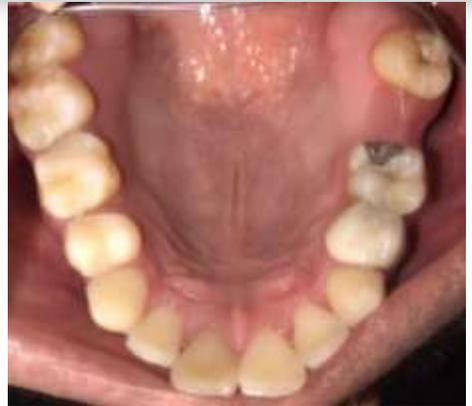

PREOPERATIVE CBCT



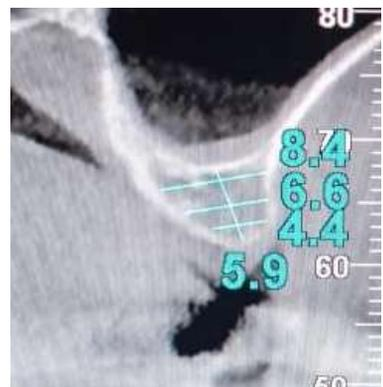

FLAP REFLECTION



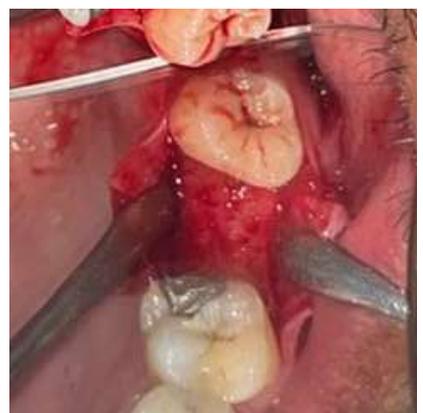

# MAXILLARY SINUS LIFT WITH IMPLANT

## INSTRUMENTS USED



SINUS LIFT KIT



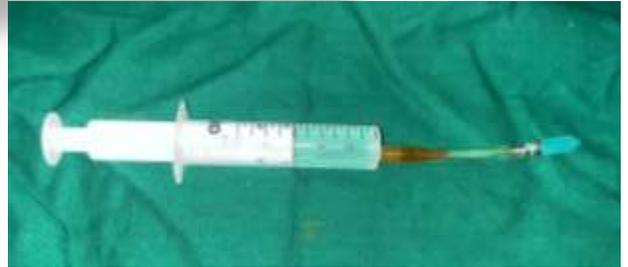

FIXOSS



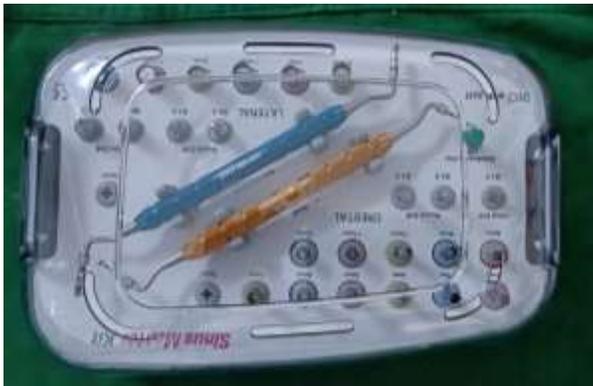

DRILLS



RVG



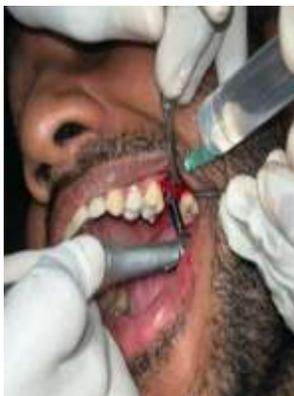

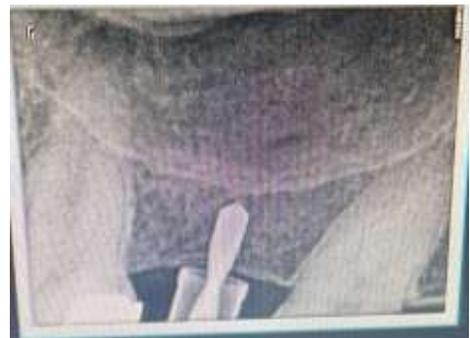

# MAXILLARY SINUS LIFT WITH IMPLANT

DRILLS



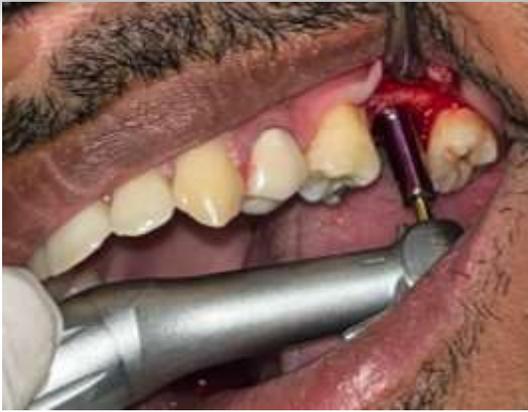

DRILLS



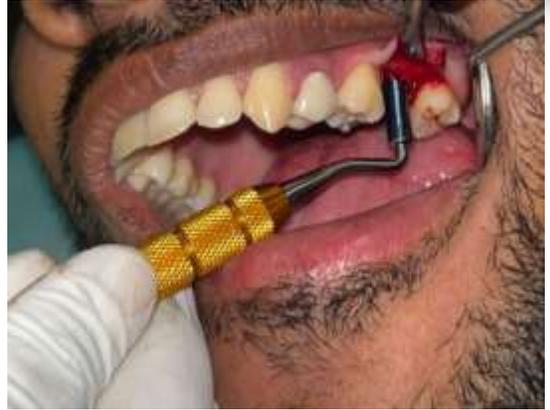

OSTEOTOME



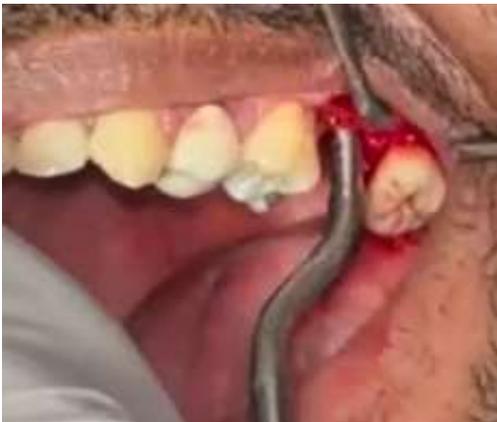

MALLET



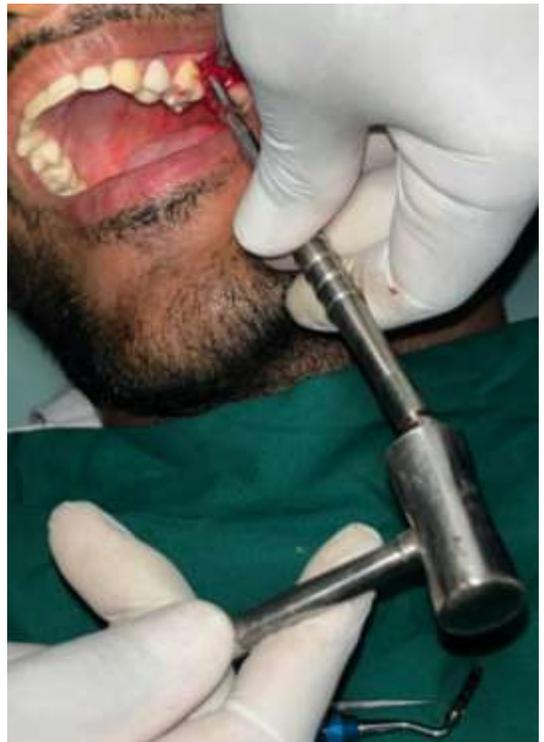

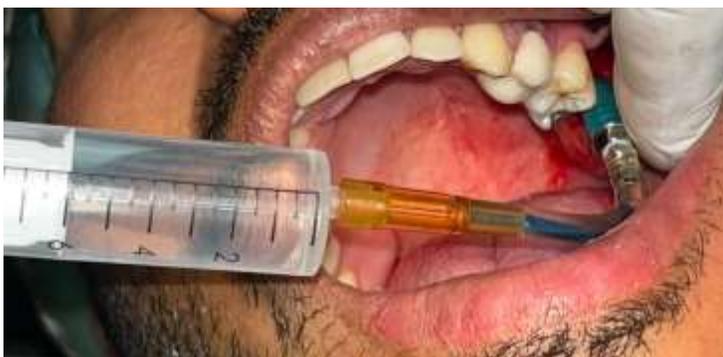

# MAXILLARY SINUS LIFT WITH IMPLANT

GRAFT



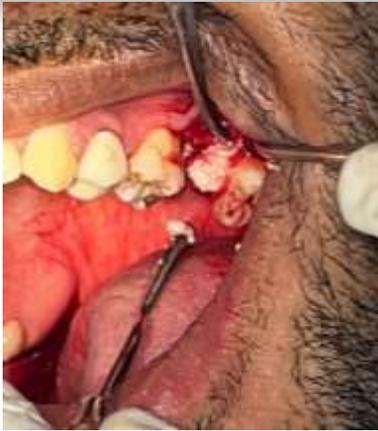

PLACING GRAFT



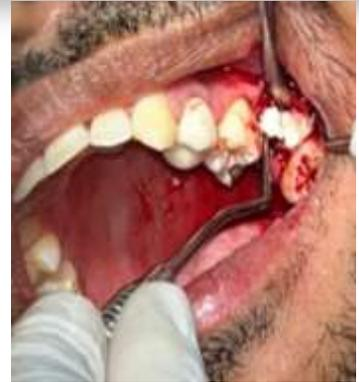

IMPLANT PLACEMENT



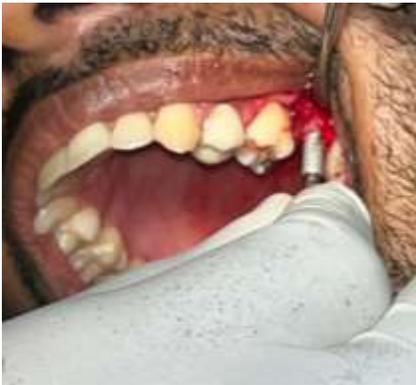

AFTER IMPLANT PLACEMENT



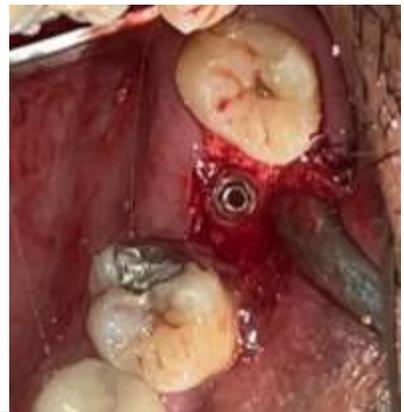

SUTURES AND POSTOPERATIVE RADIOGRAPHS



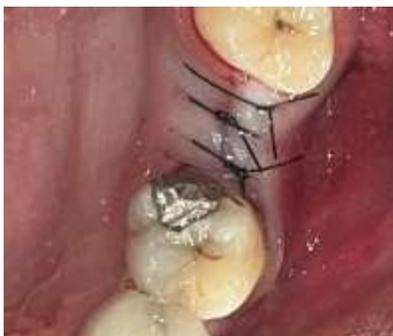

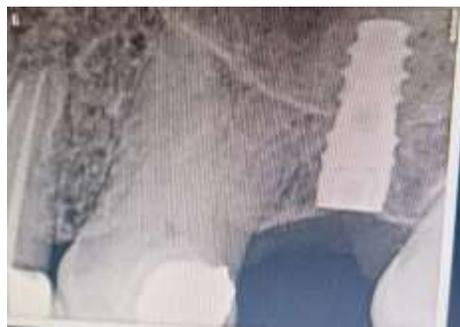

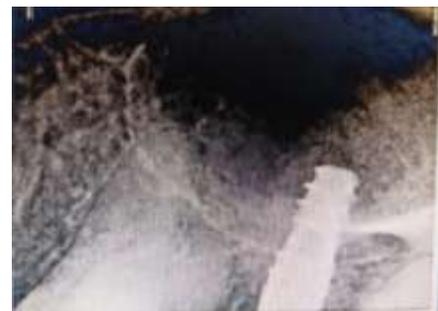

# INDIRECT SINUS LIFT PROCEDURE DONE IN RELATION TO PARTIALLY EDENTULOUS MAXILLARY POSTERIOR REGION

PRE OPERATIVE PHOTOGRAPH-  
PARTIALLY EDENTULOUS IN 24



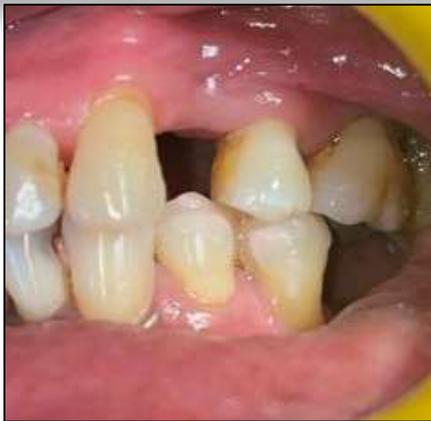

INCISION PLACED



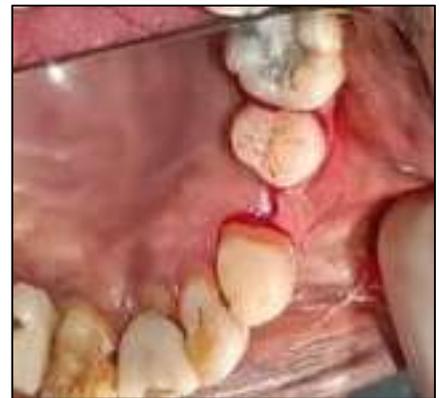

FLAP ELEVATED



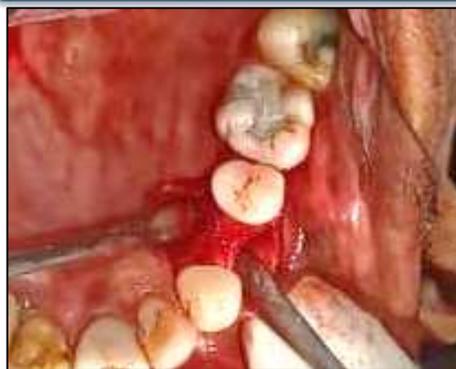

INDIRECT SINUS LIFT DONE  
USING OSTEOTOME



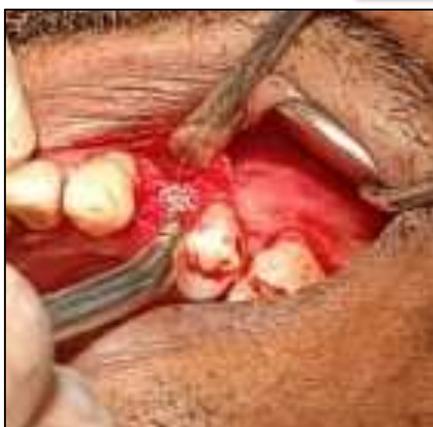

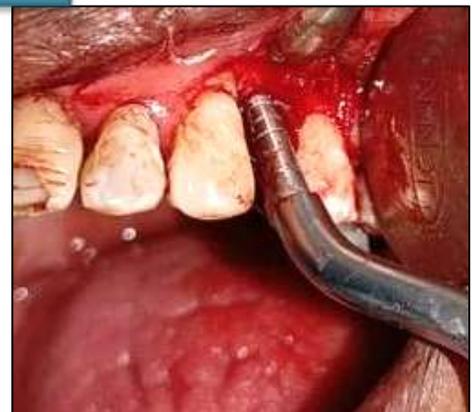

IMPLANT PLACED  
(3.75x10mm)



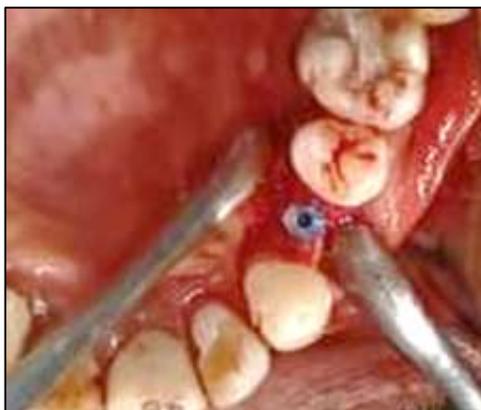

SUTURES PLACED



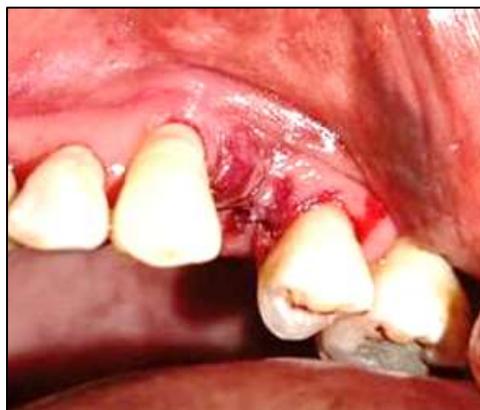

PRE OPERATIVE RADIOGRAPH



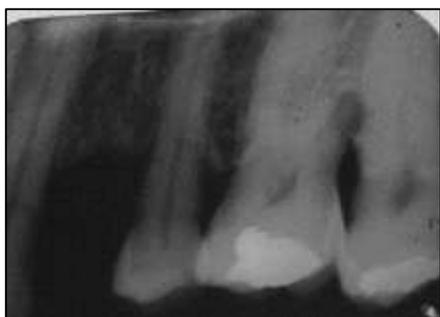

POST OPERATIVE RADIOGRAPH

