

Patient Name: Mr. Gaurav Sharma
28/M
Skeletal class II malocclusion

Preoperative



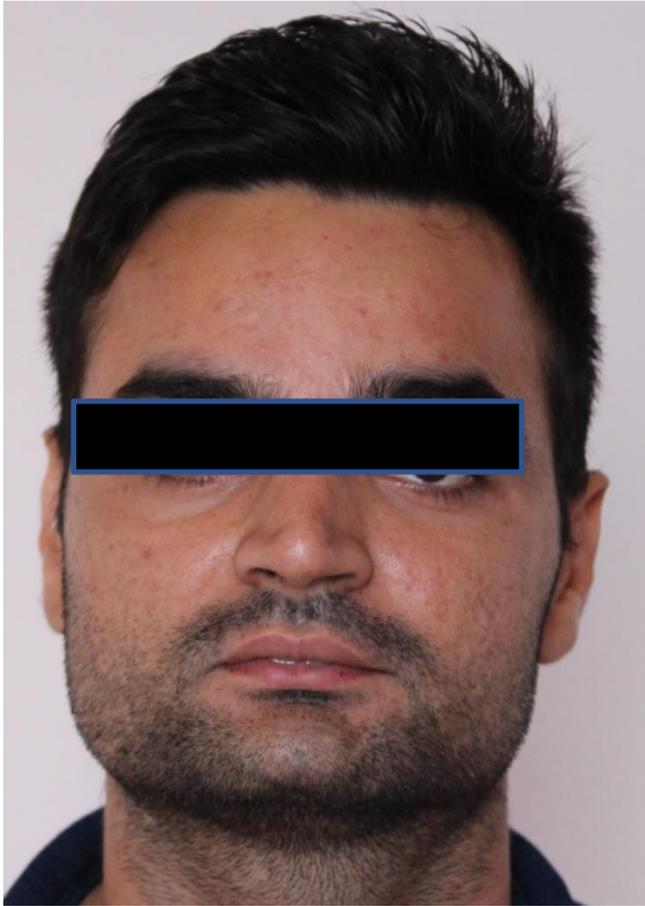

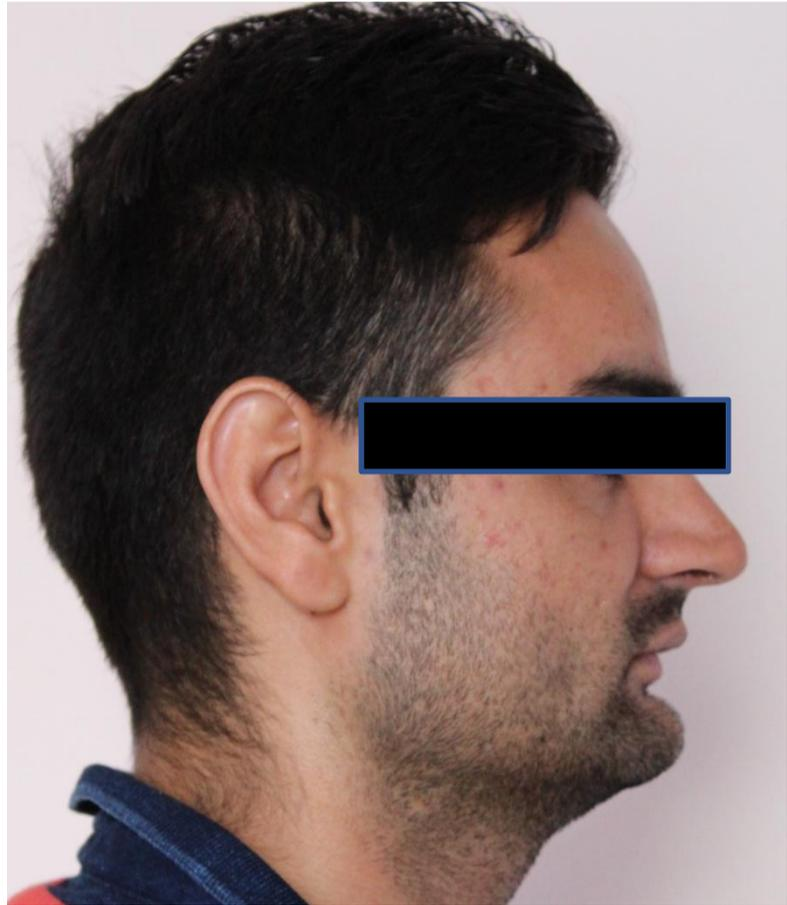

Prediction



Postoperative



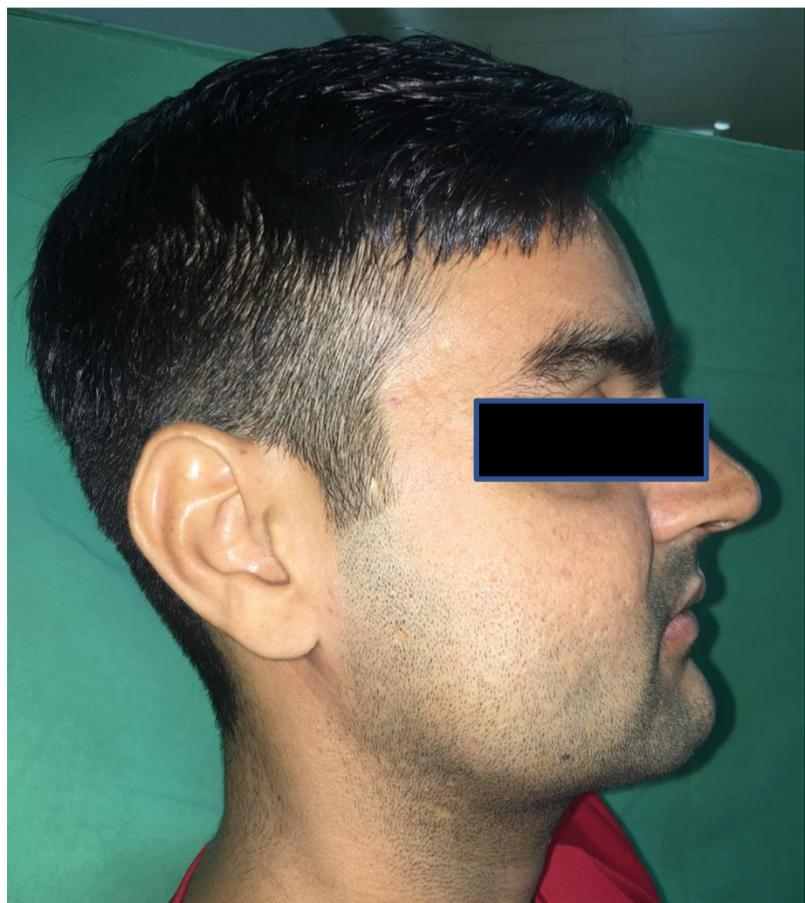

Preop occlusion



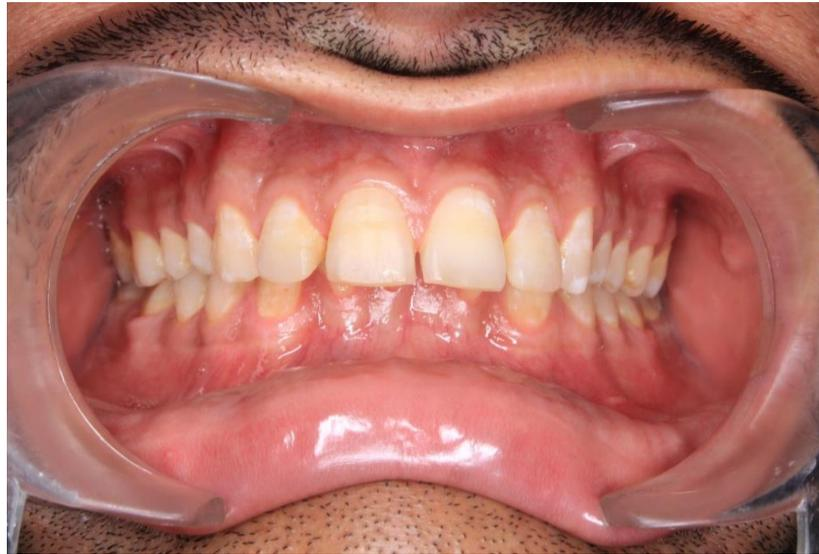

Post op Occlusion



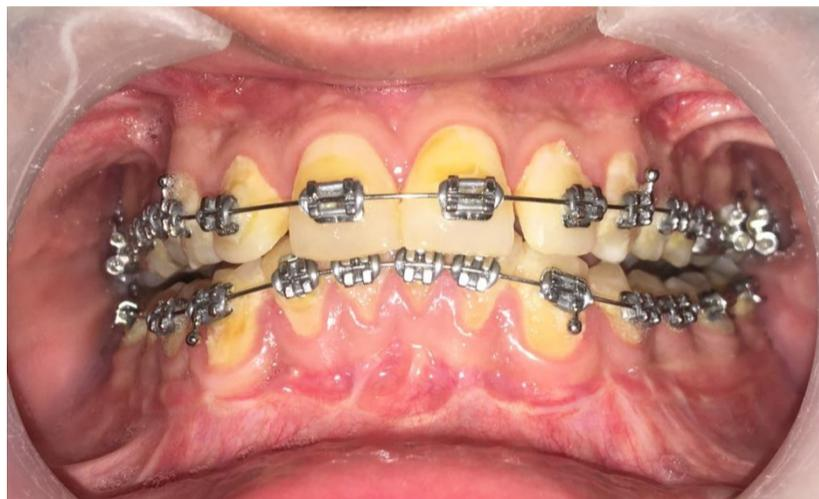

Lateral cephalogram



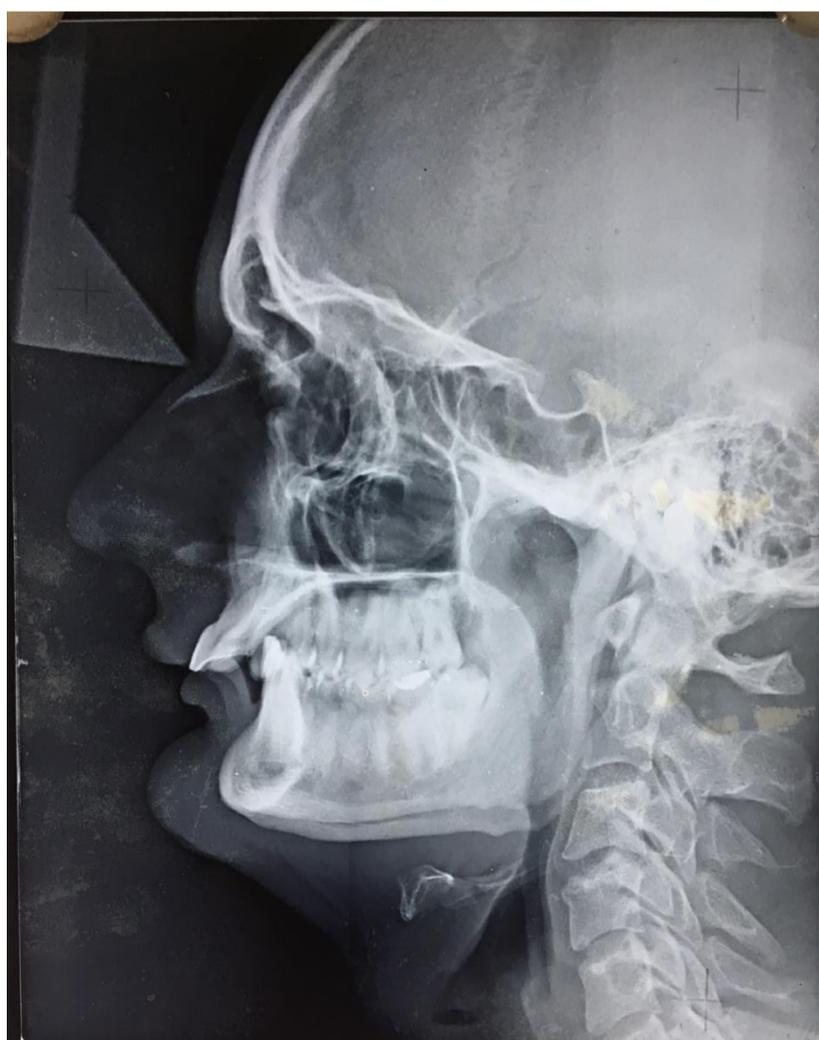

Intraoperative



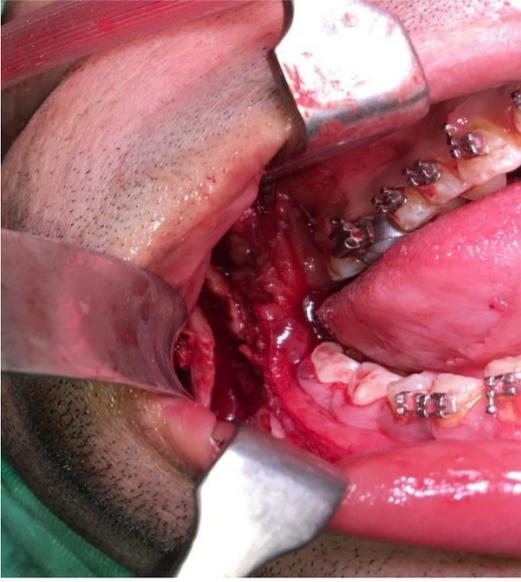

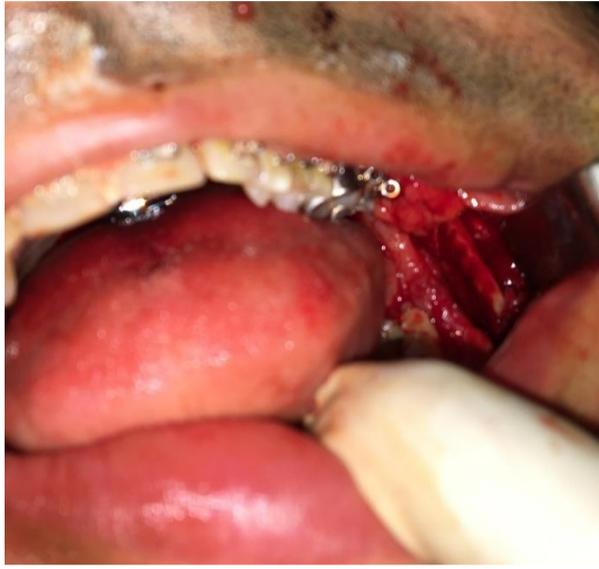

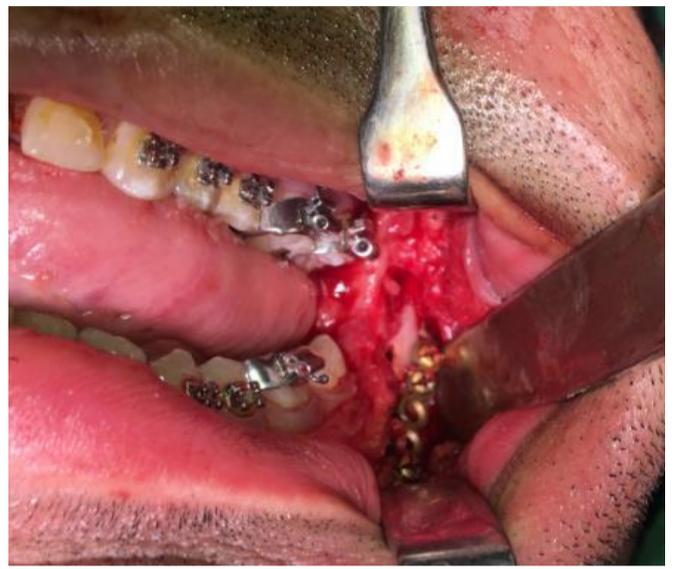

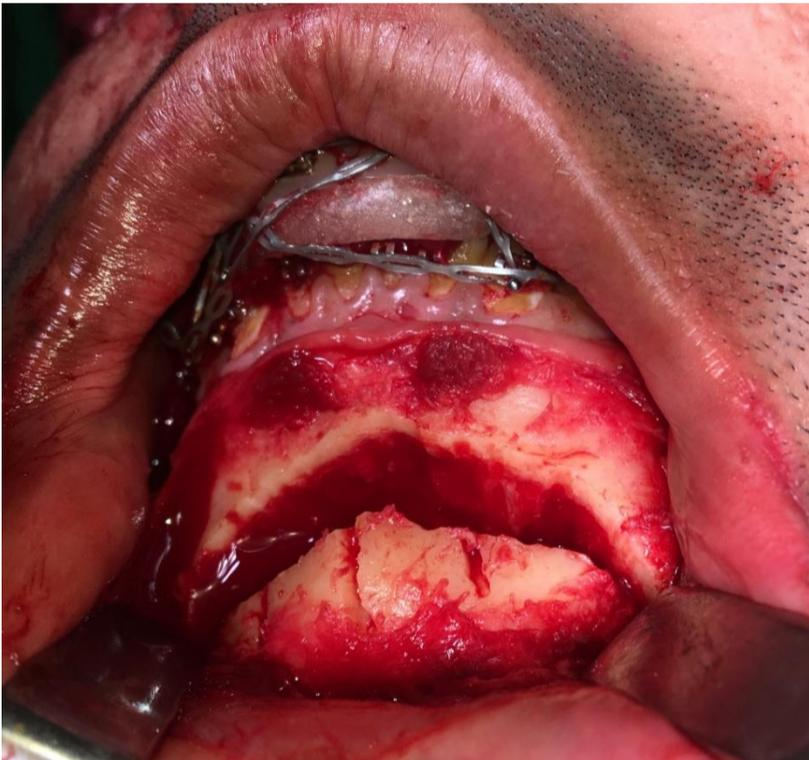

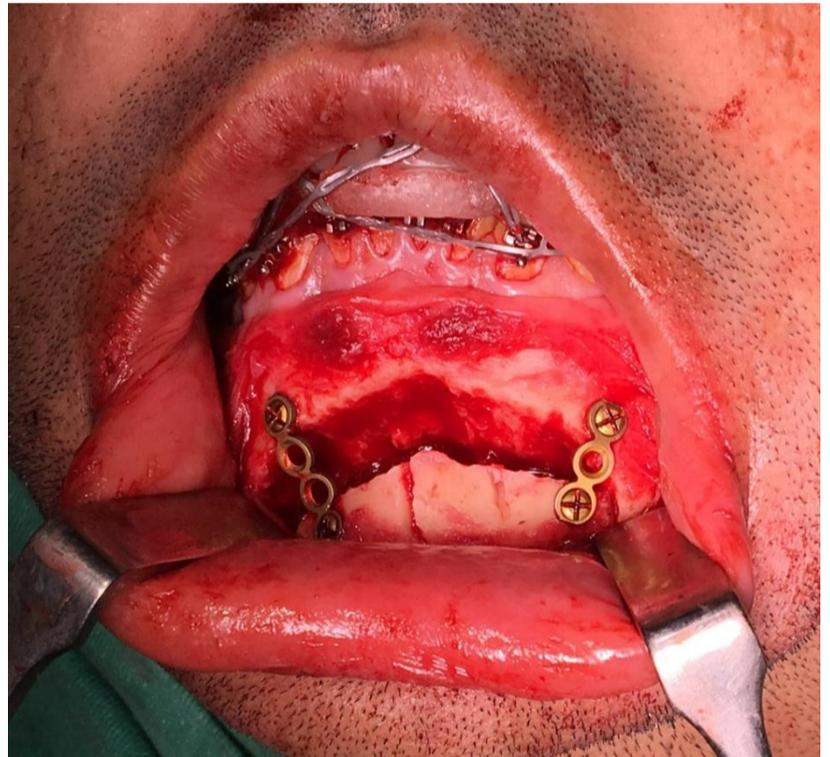

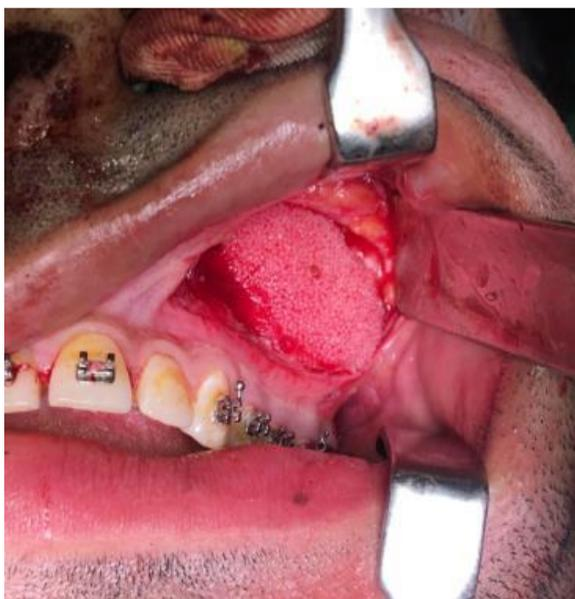

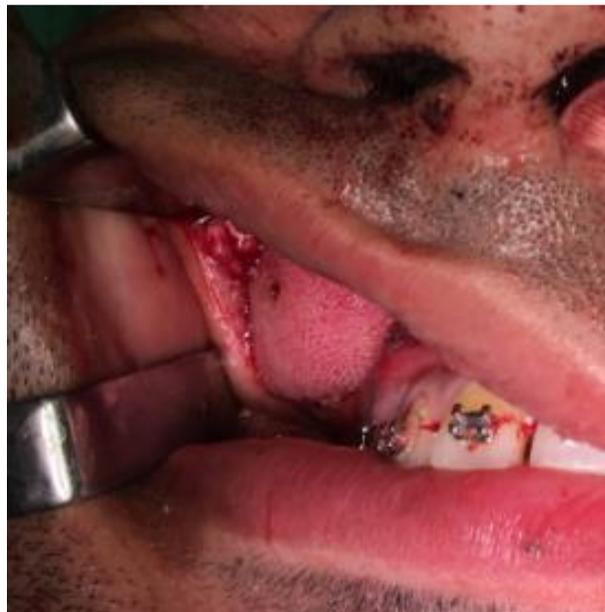

Patient Name : Mr. Sevam
25/M
Depressed Frontal Bone Fracture

preoperative



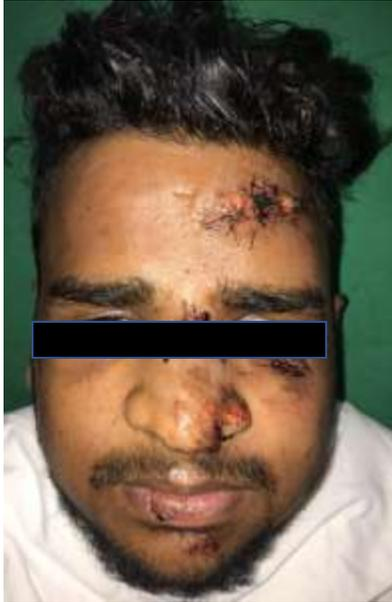

Postoperative



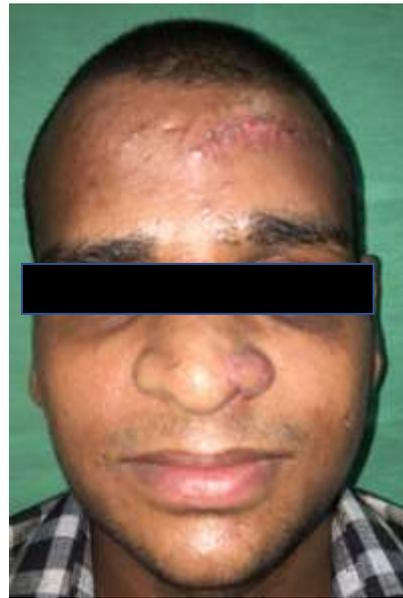

Radiographs



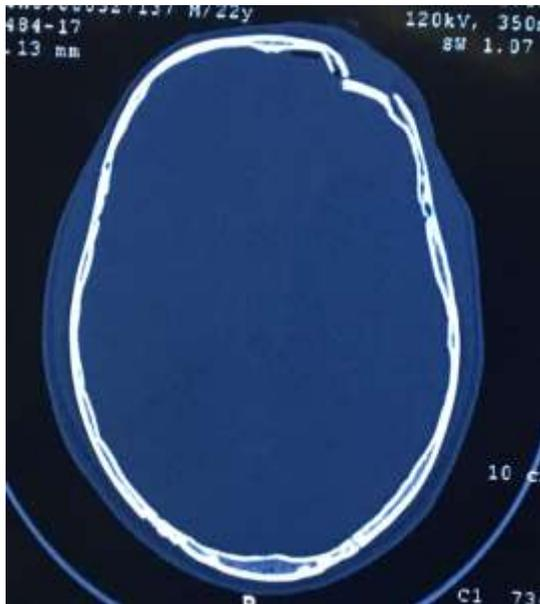

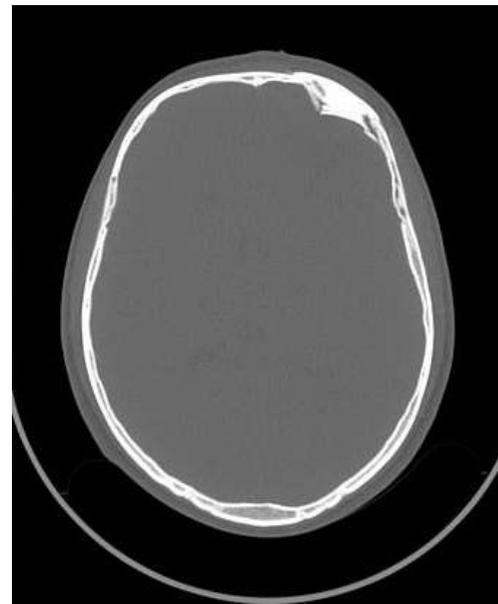

intraoperative



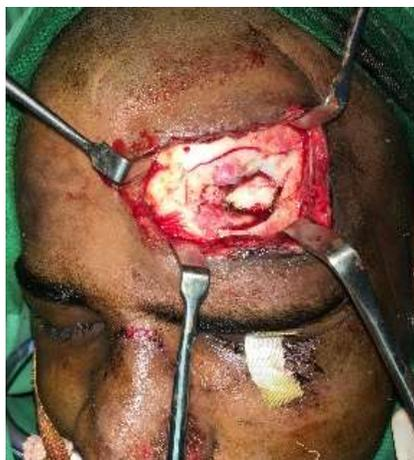

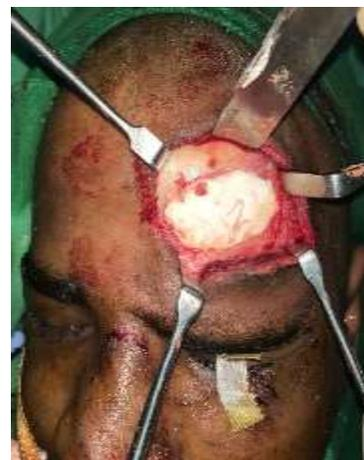

Patient Name: Abhishek

22/M

Implant placement with immediate loading

Preop



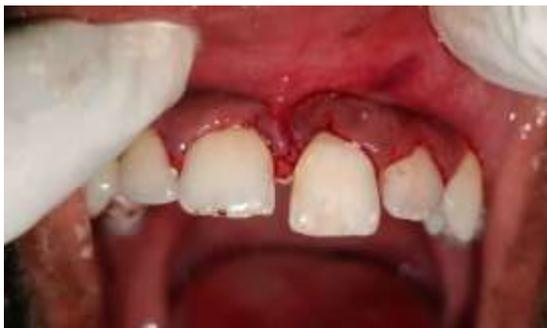

Postop



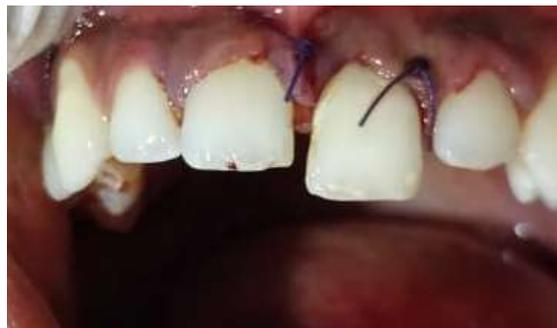

Radiographs



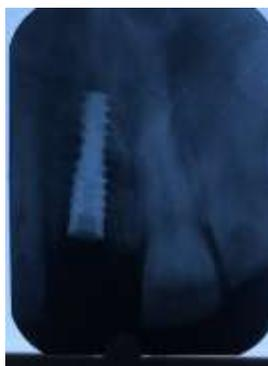

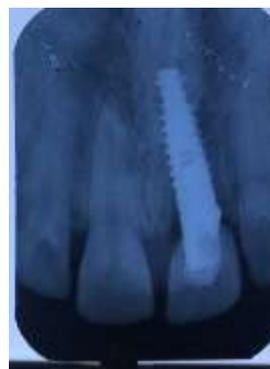

Implant placed



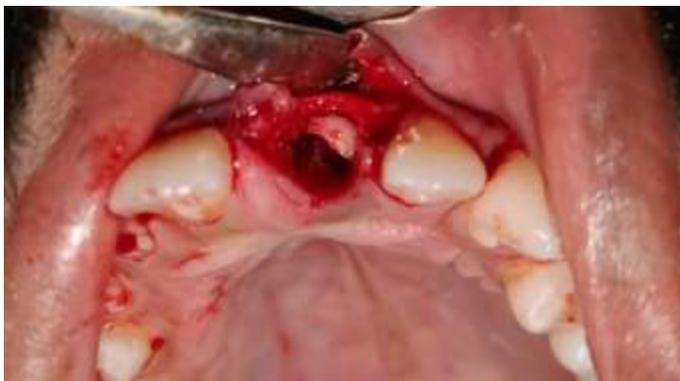

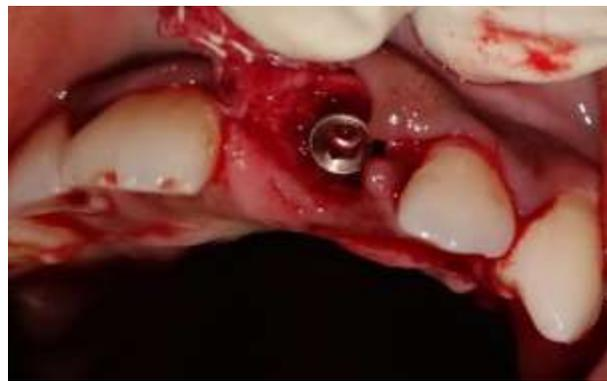

Abutment placed



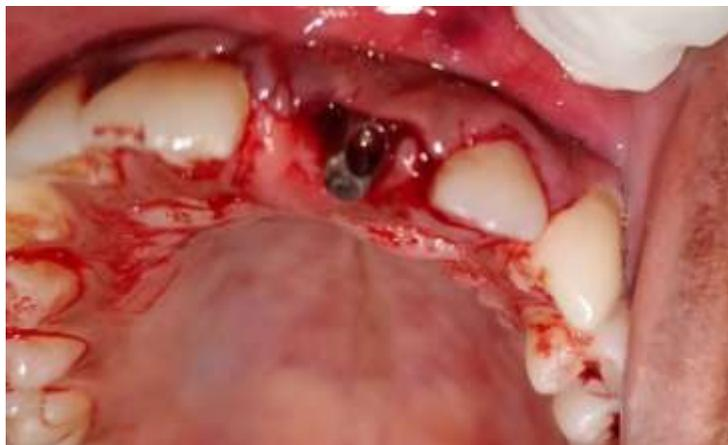

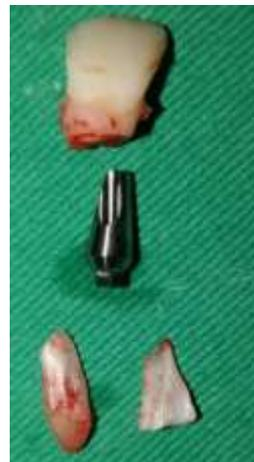

Patient name: Mrs Egammai
60/F
Ludwig/s angina

Preop



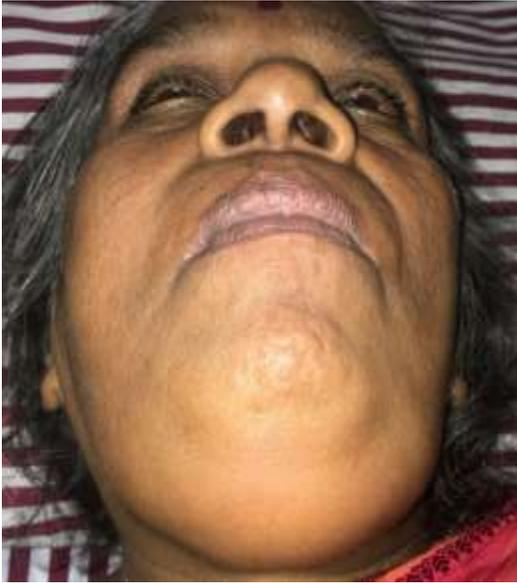

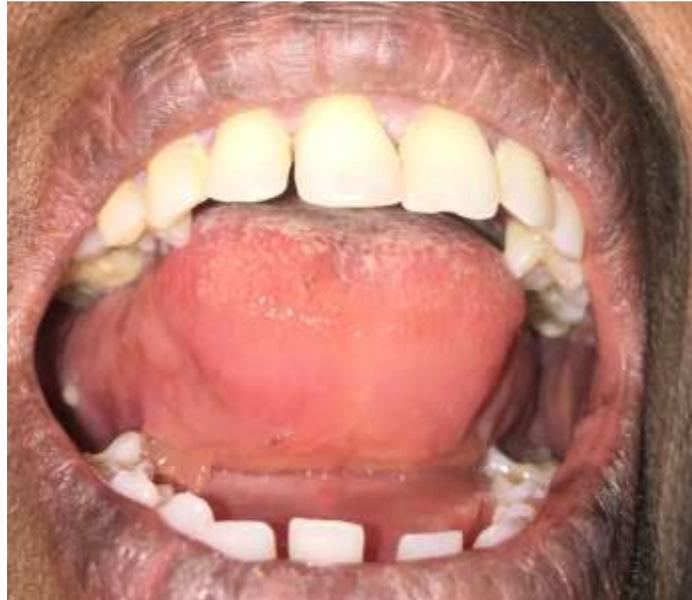

Intraop



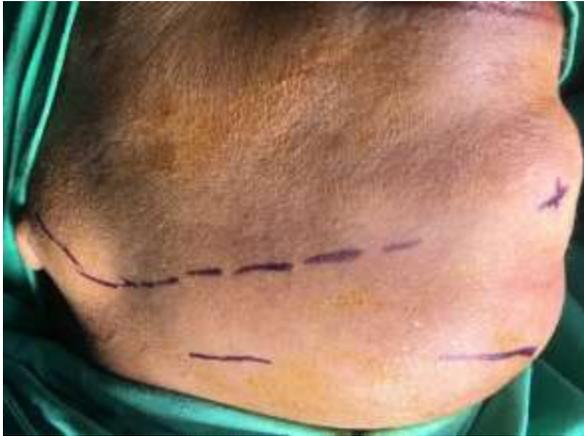

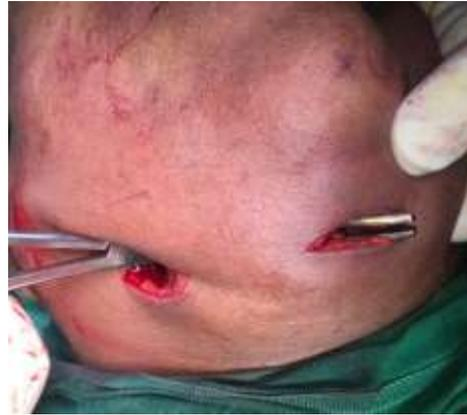

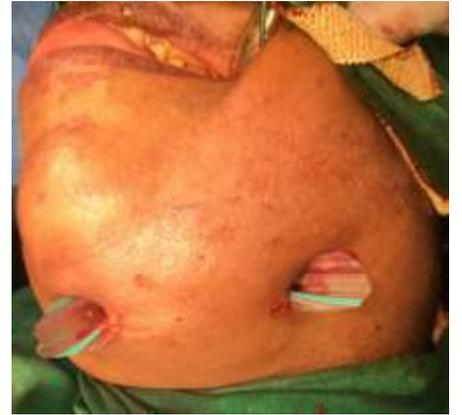

Postop



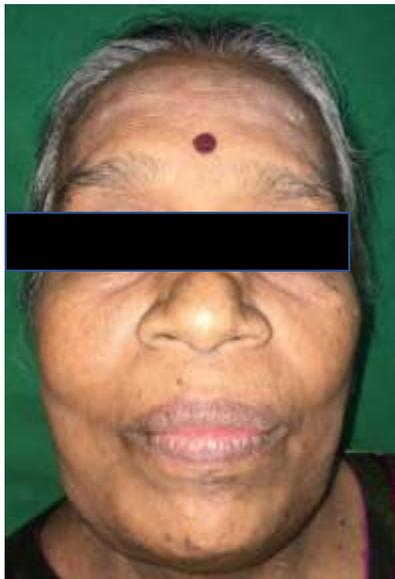

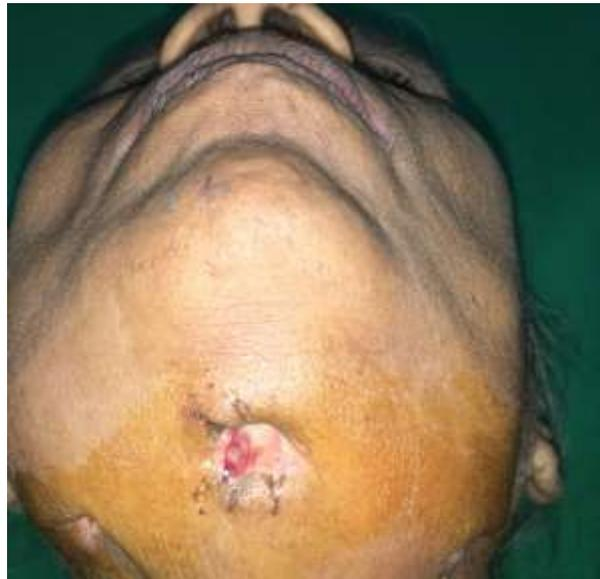

PATIENT NAME : Mr Kovardhanan

34/M

Lefort I, Right Subcondyle & Symphysis #

Preoperative



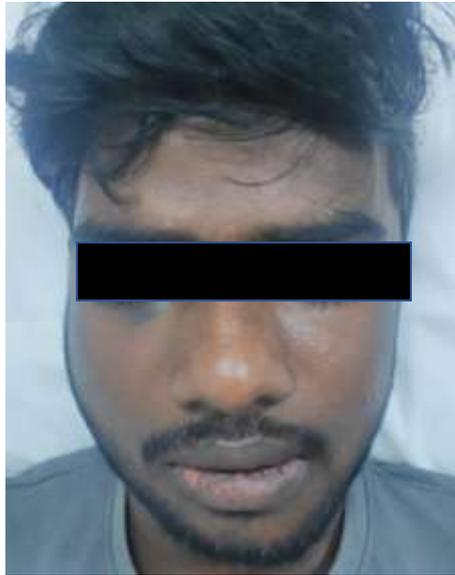

Postoperative



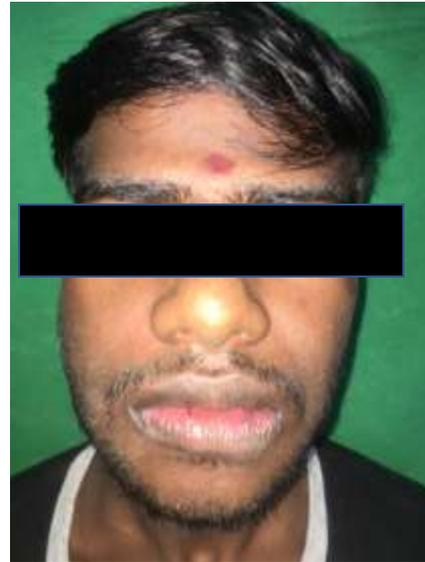

OCCLUSION PREOP & POSTOP



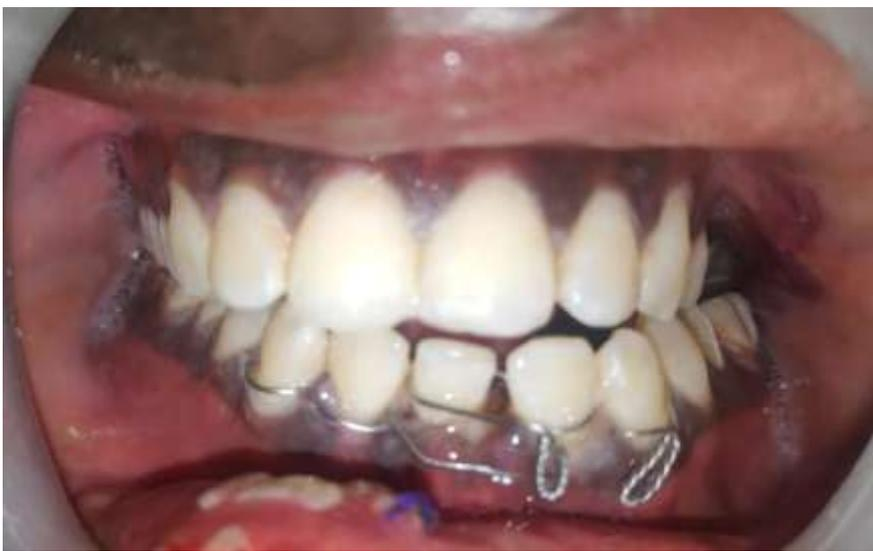

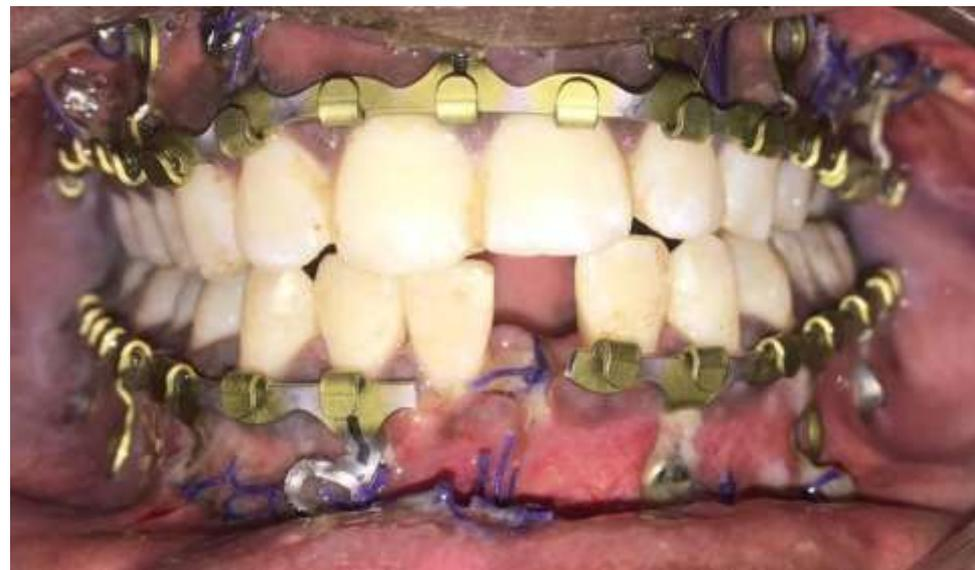

preop & postop Radiographs



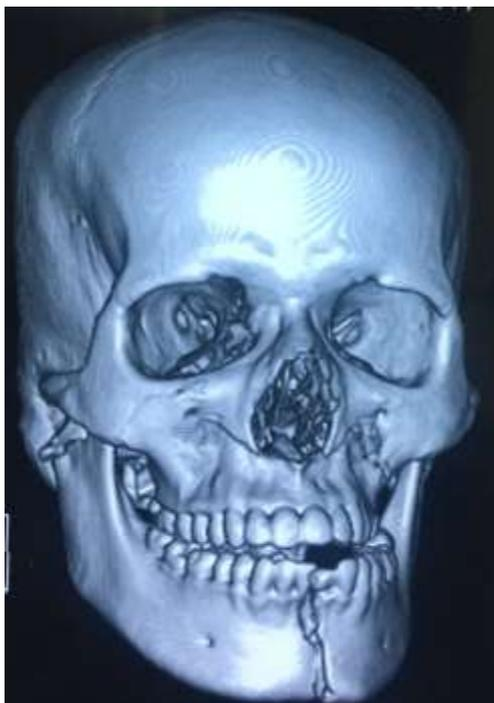

R



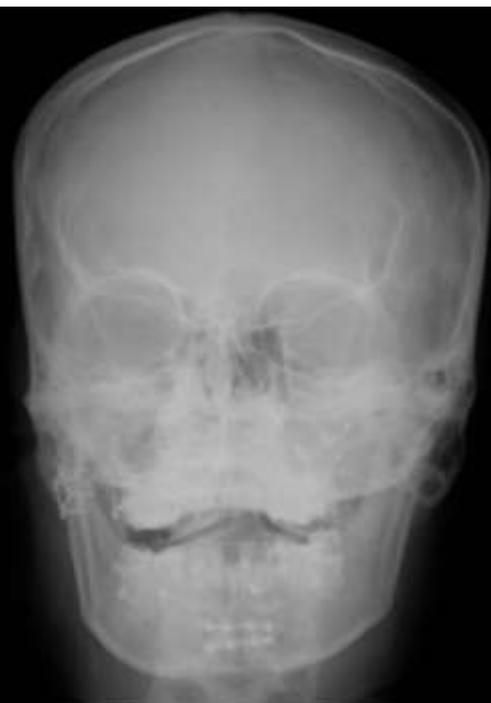

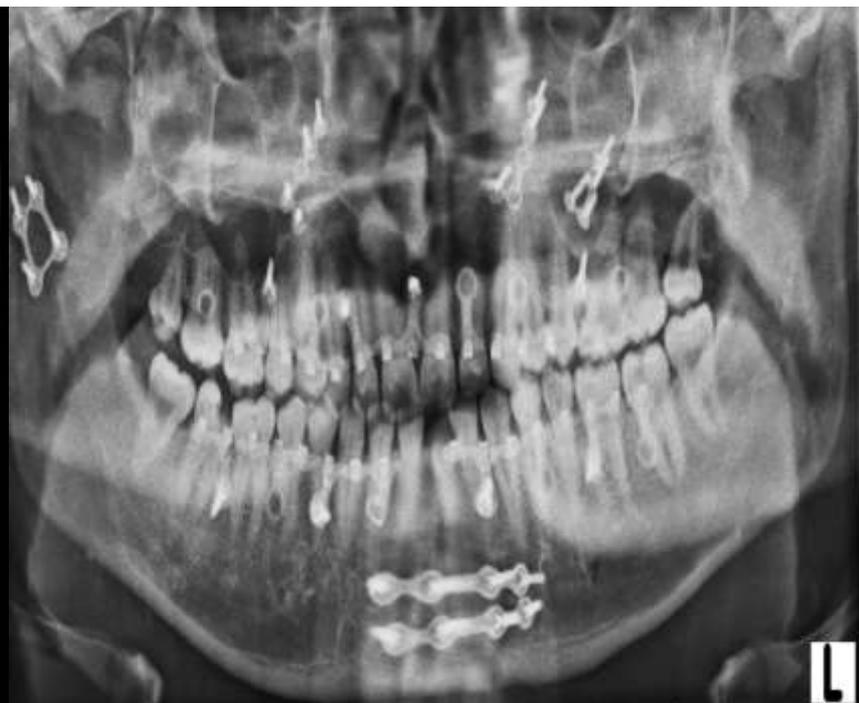

RIGHT SUBCONDYLE



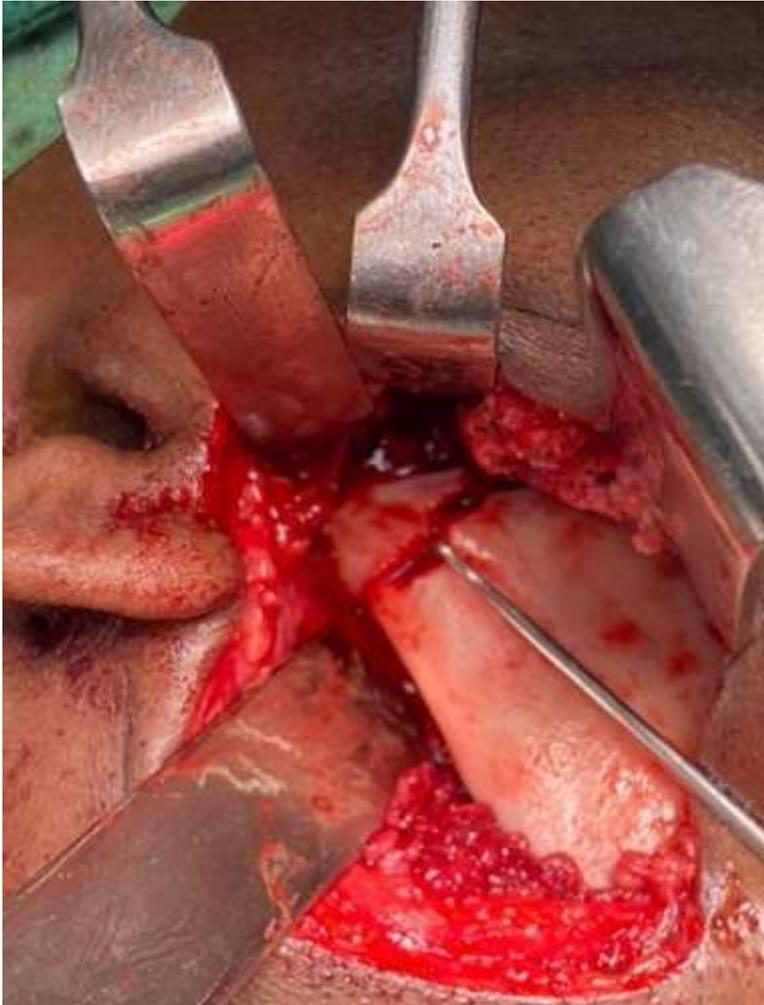

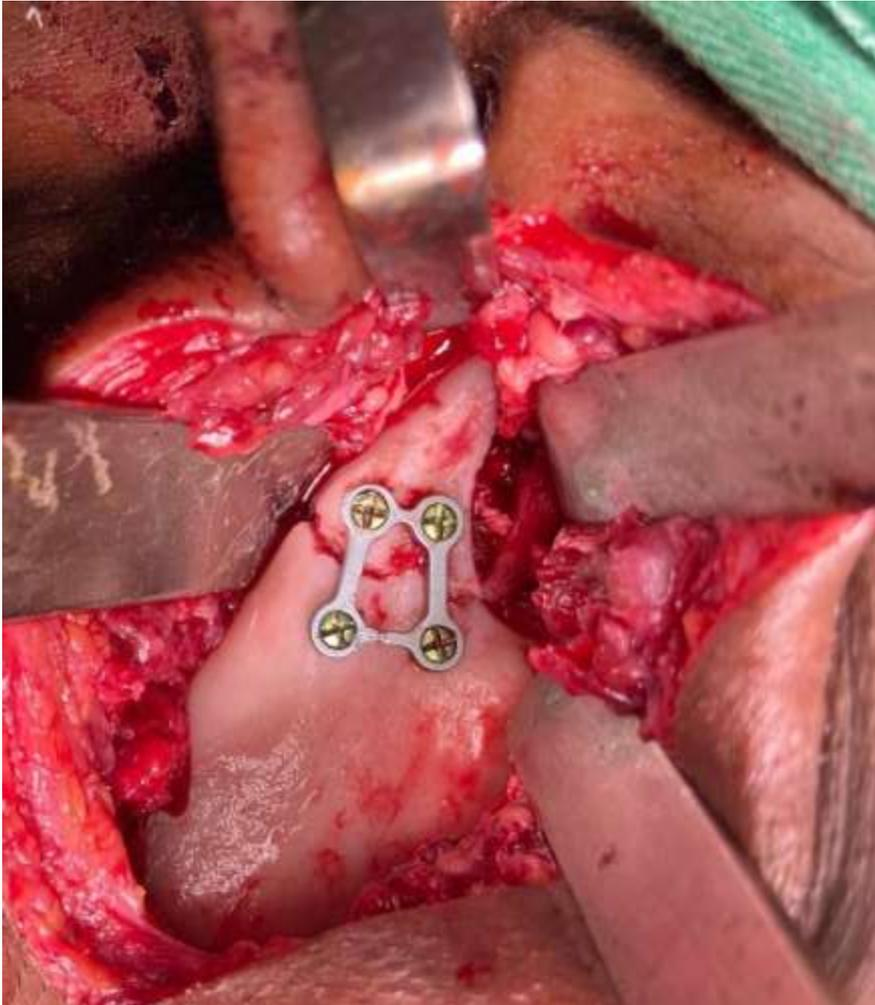

SYMPHYSIS



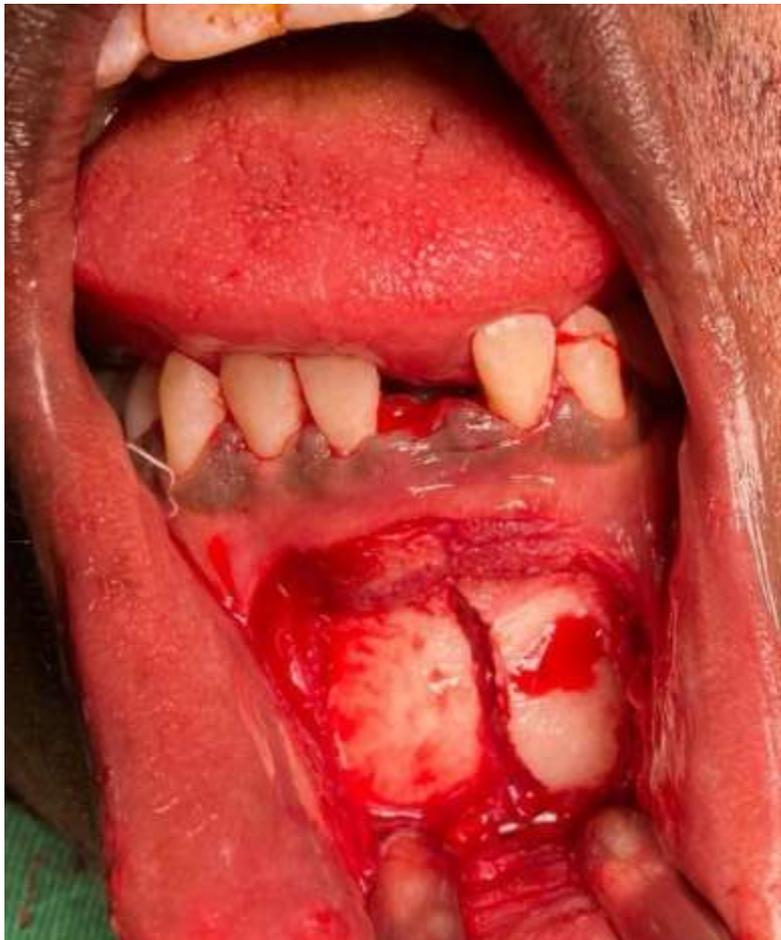

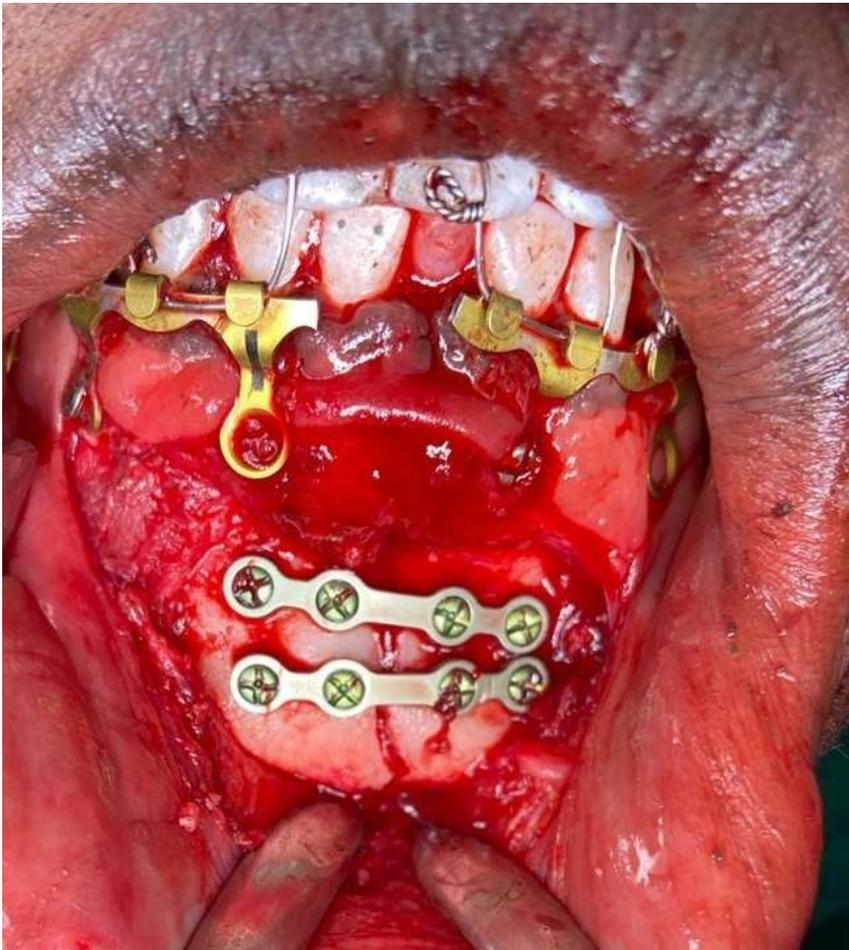

LEFORT I – LEFT SIDE



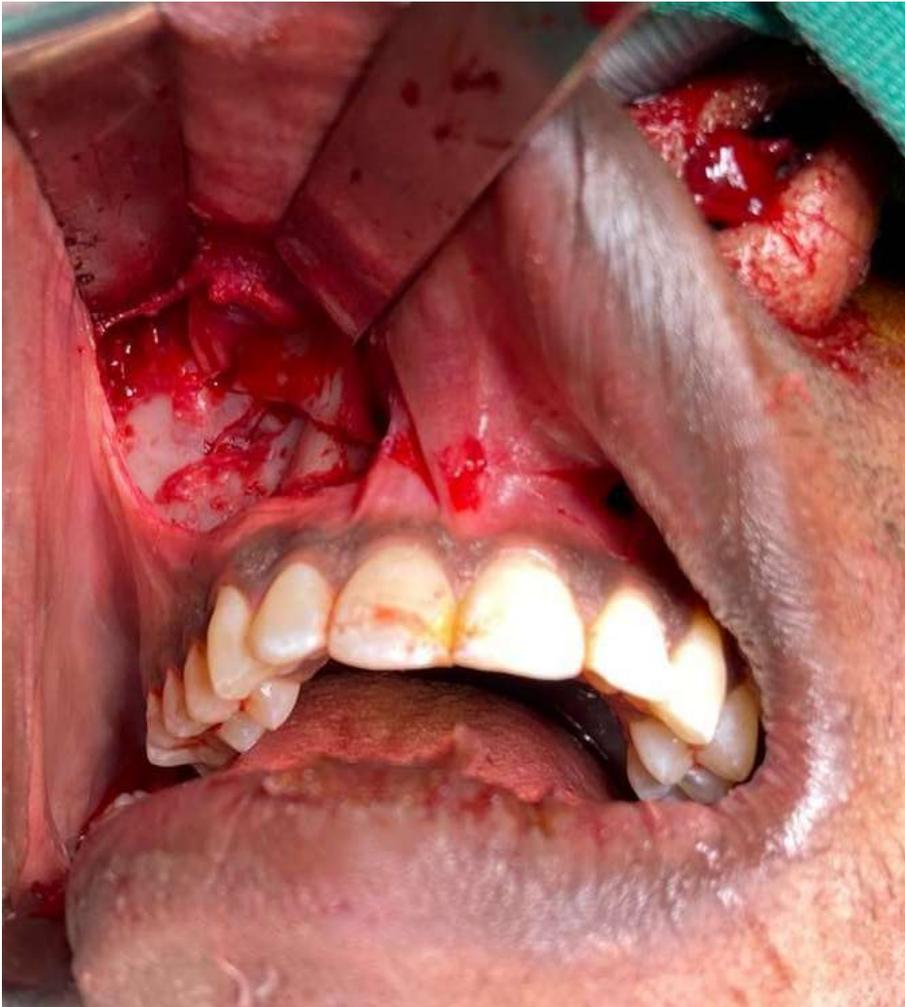

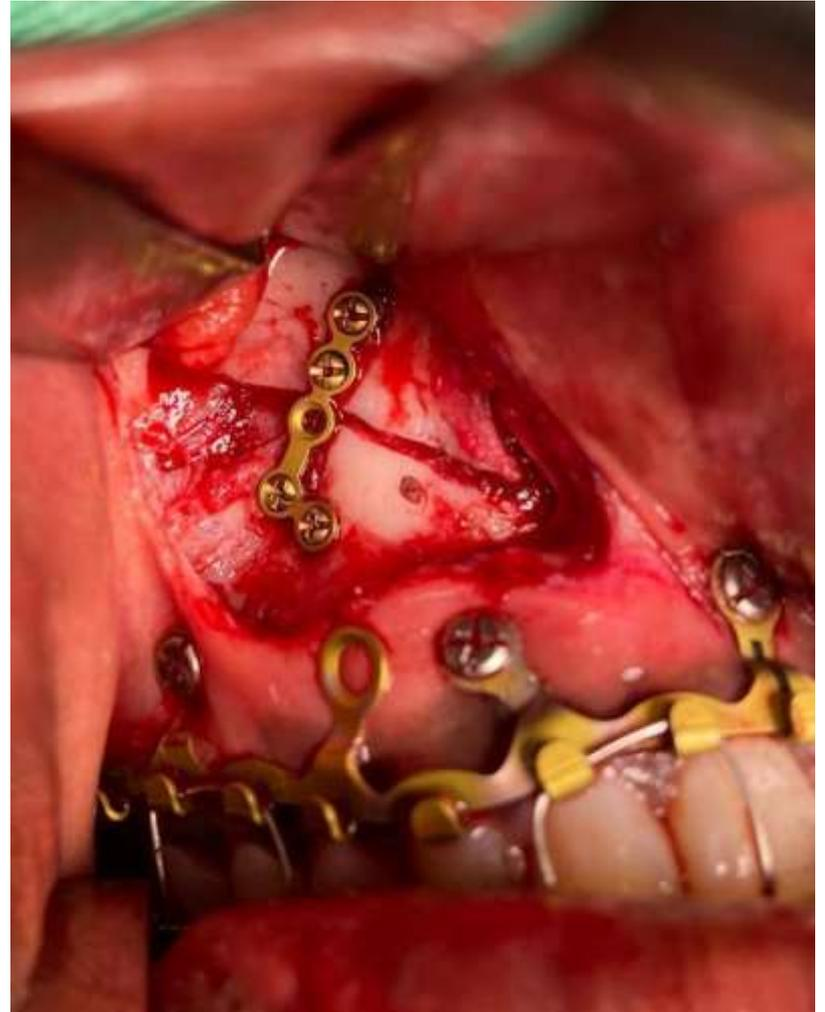

LEFORT I – RIGHT SIDE



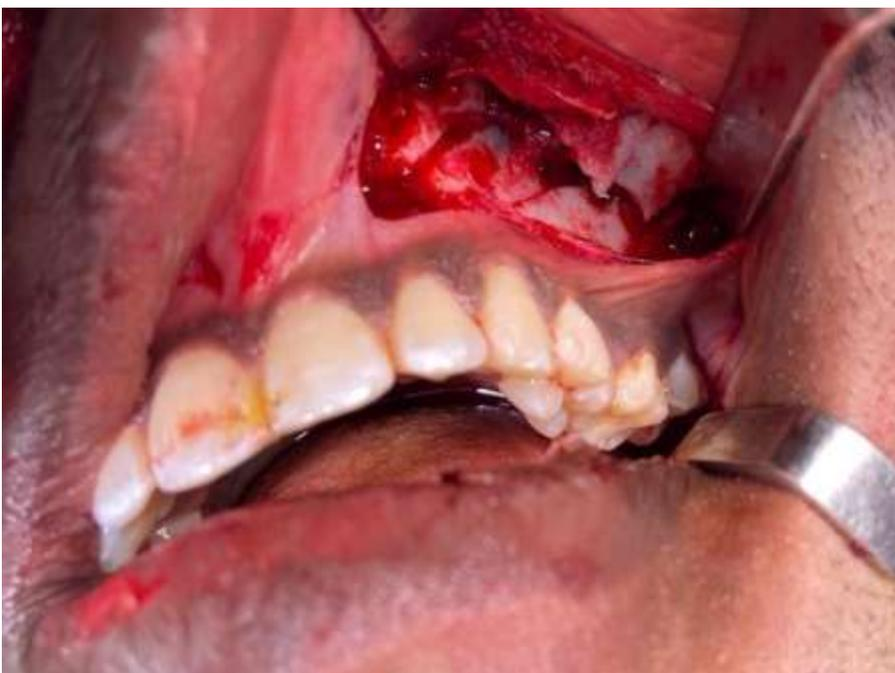

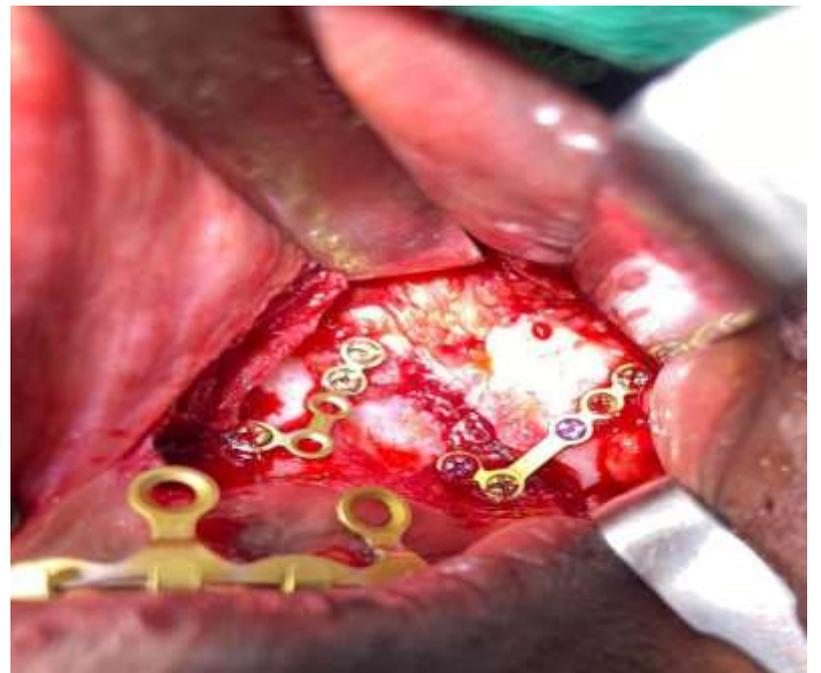

Patient name : Mr. Nagaraj
34/M
Right ZMC, Right Condyle, Right Coronoid

Preoperative Preop



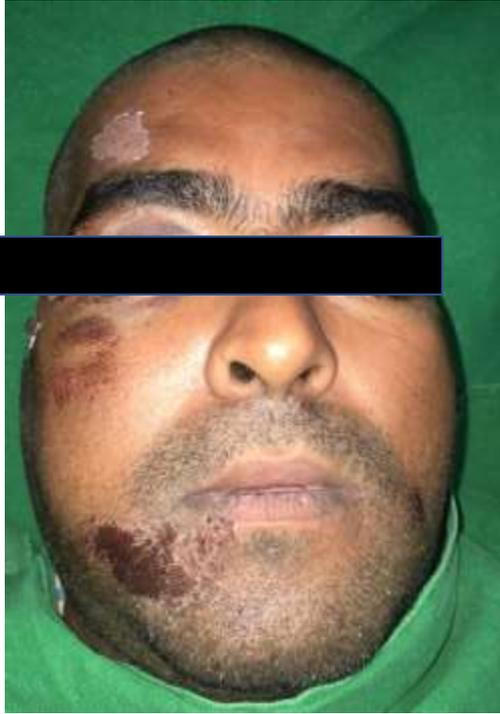

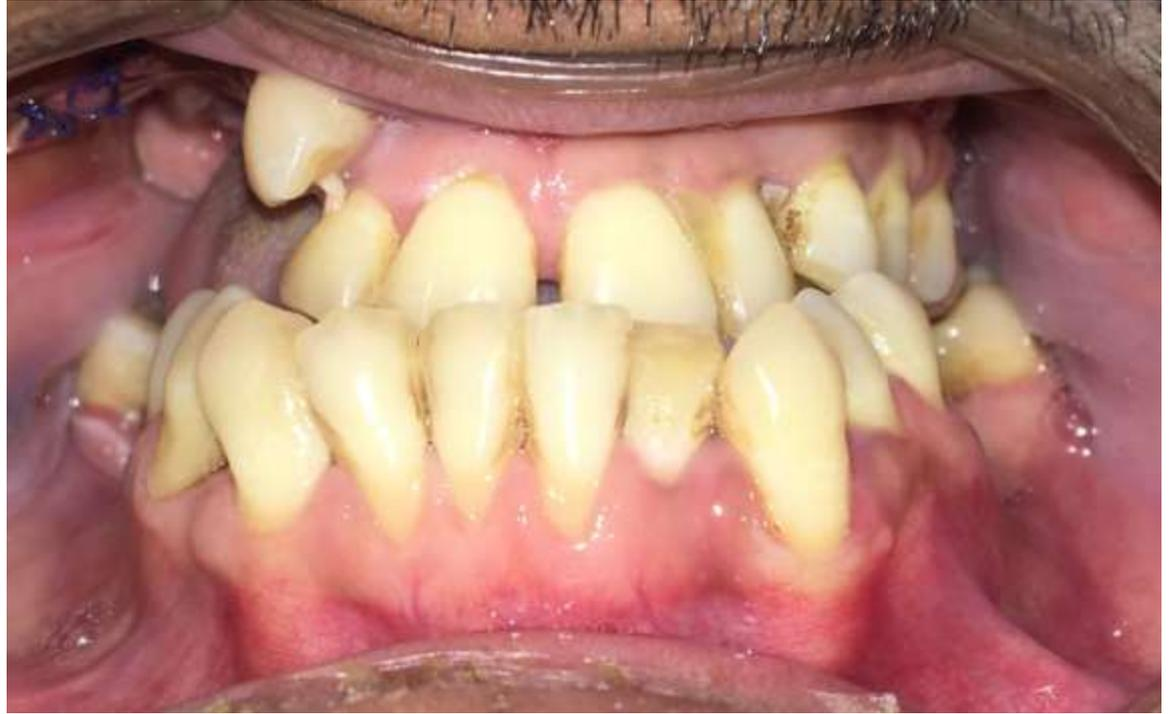

Preoperative



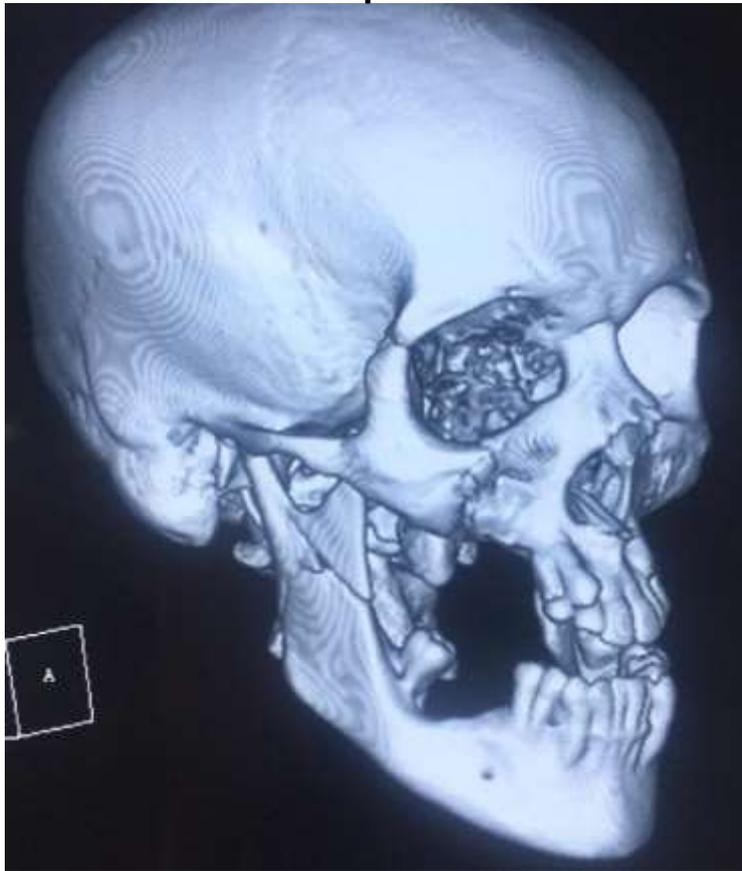

Postoperative



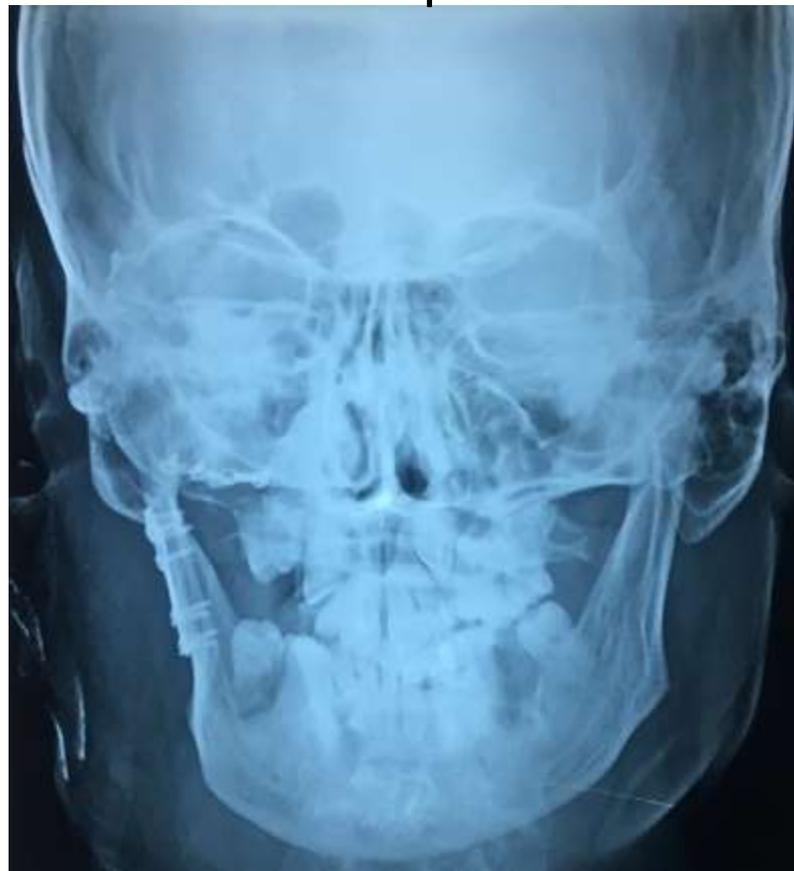

Intraoperative



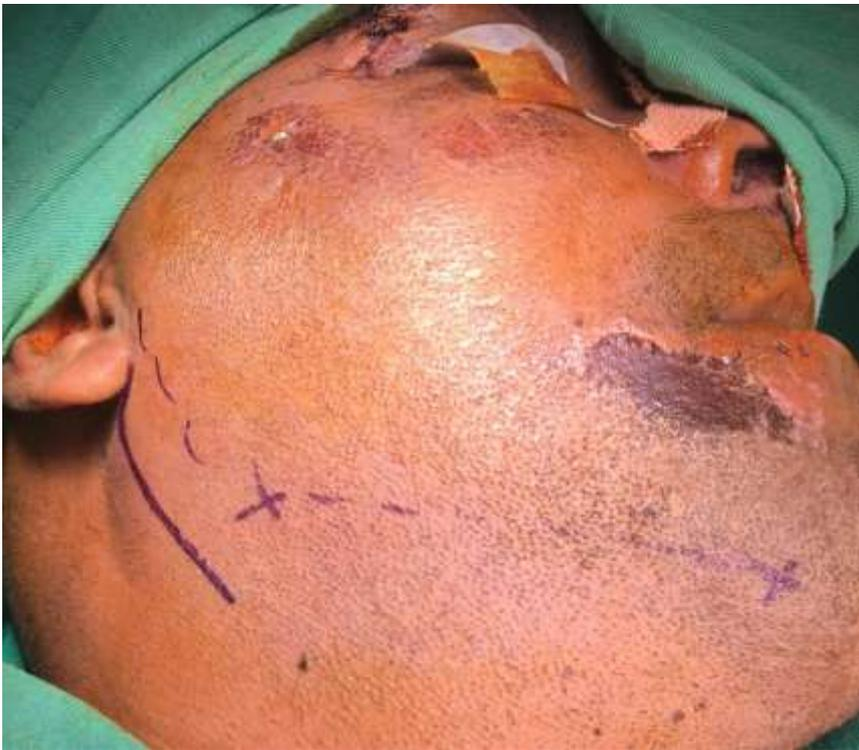

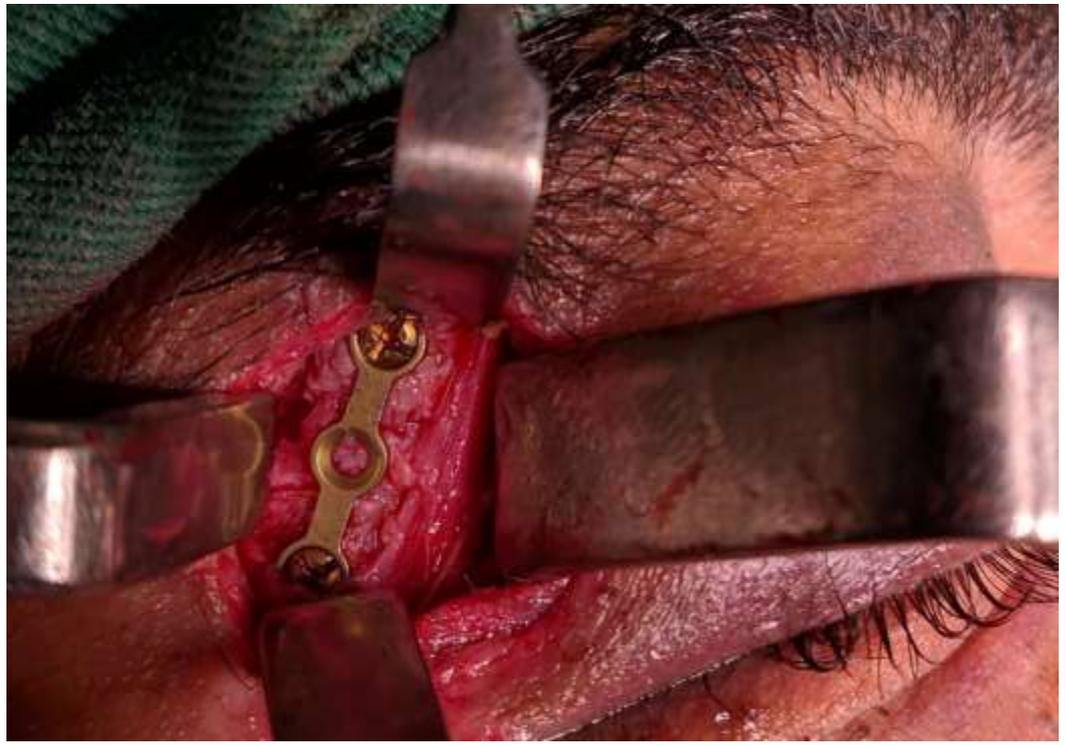

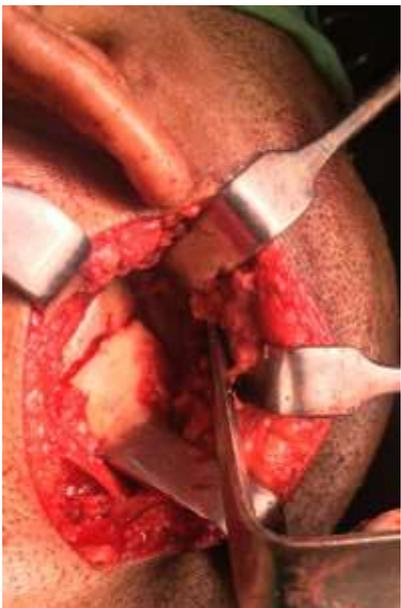

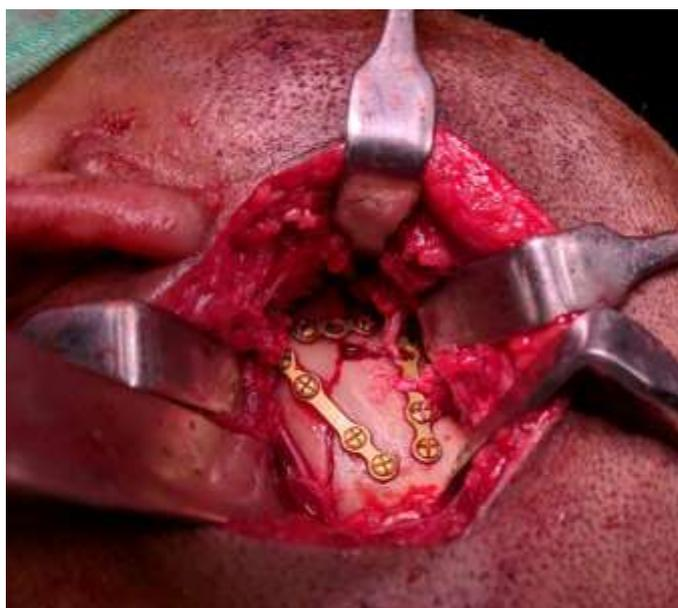

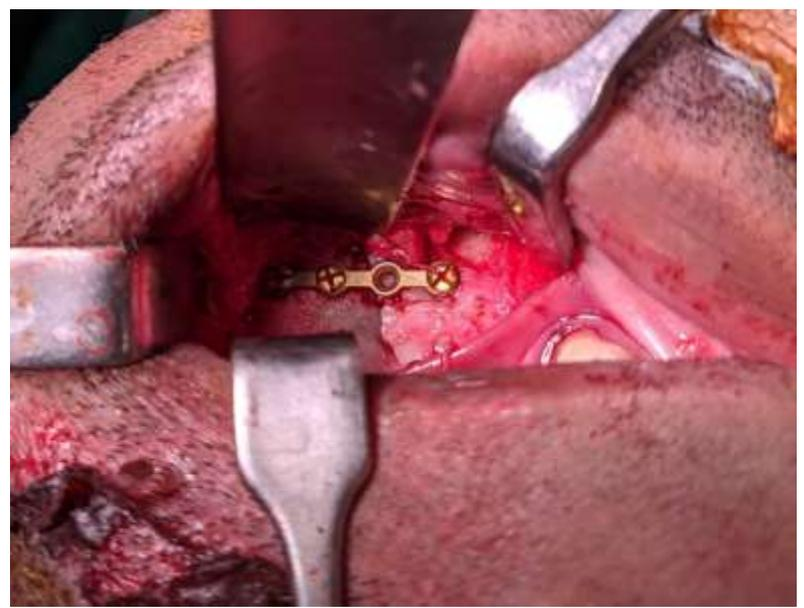

Postoperative



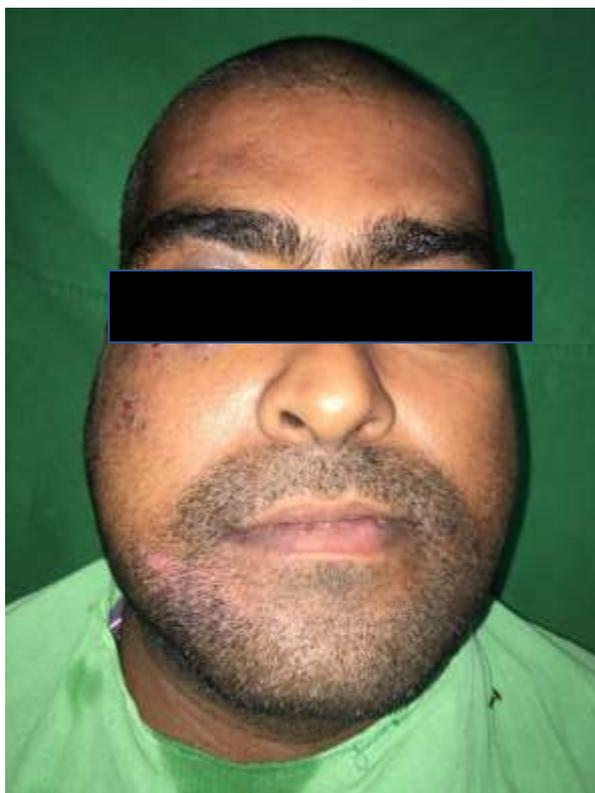

Patient name : Mr. Scott Smith
32/M
Mucocele



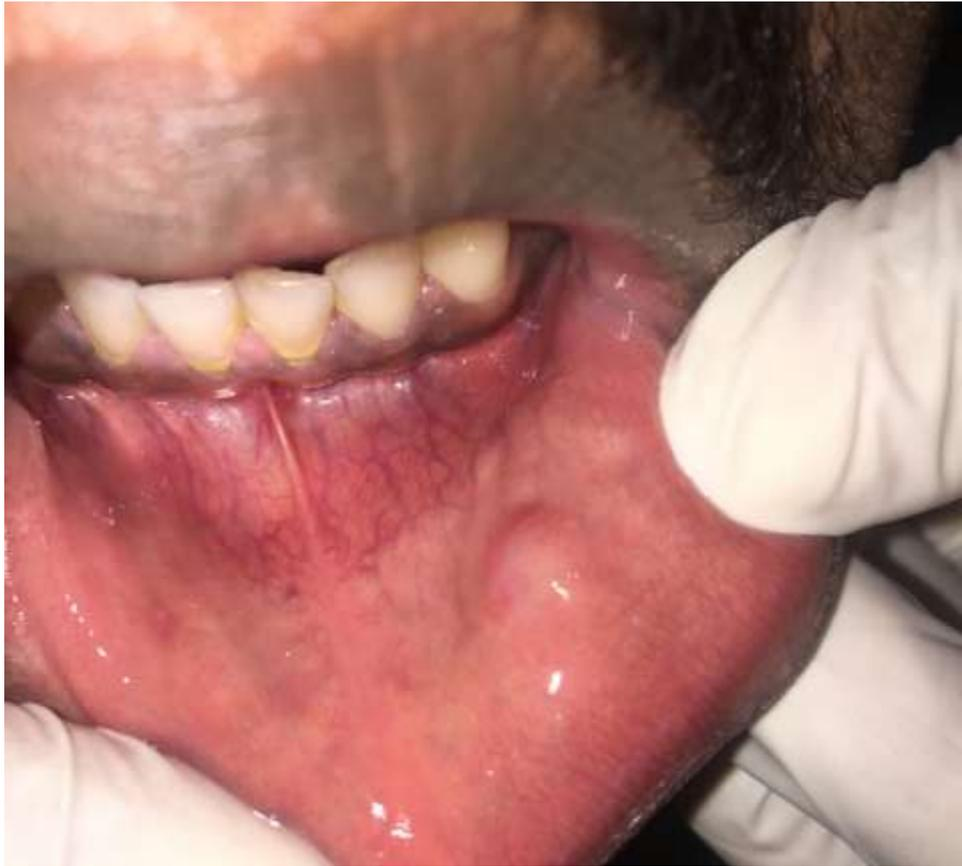

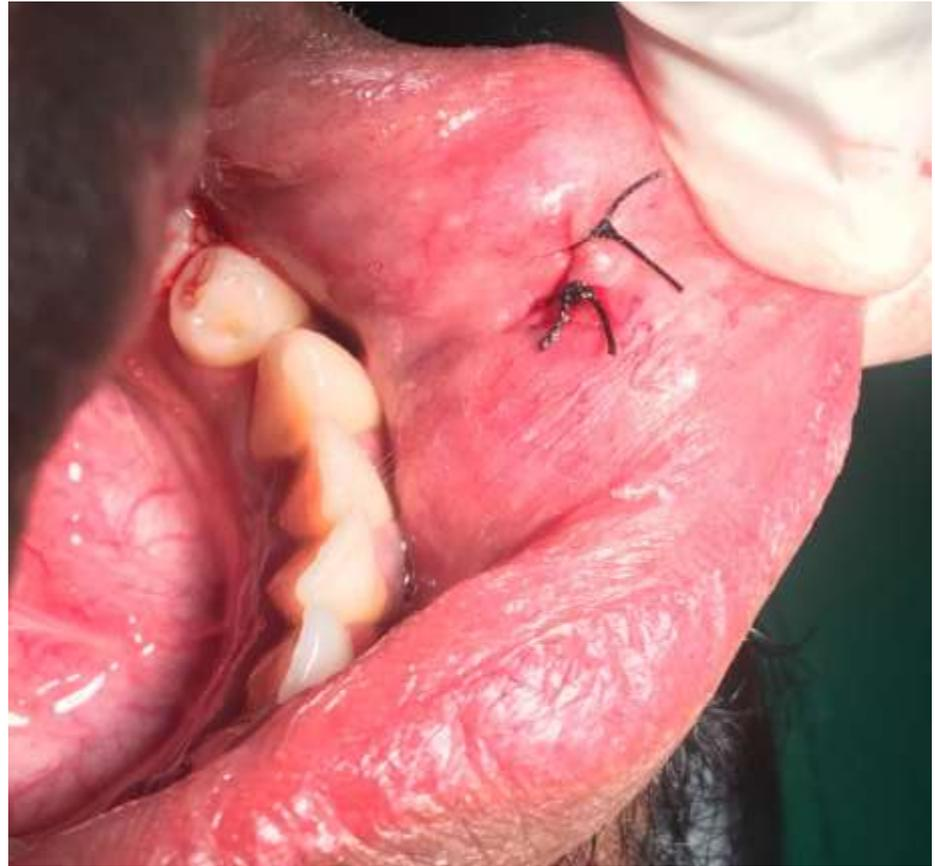

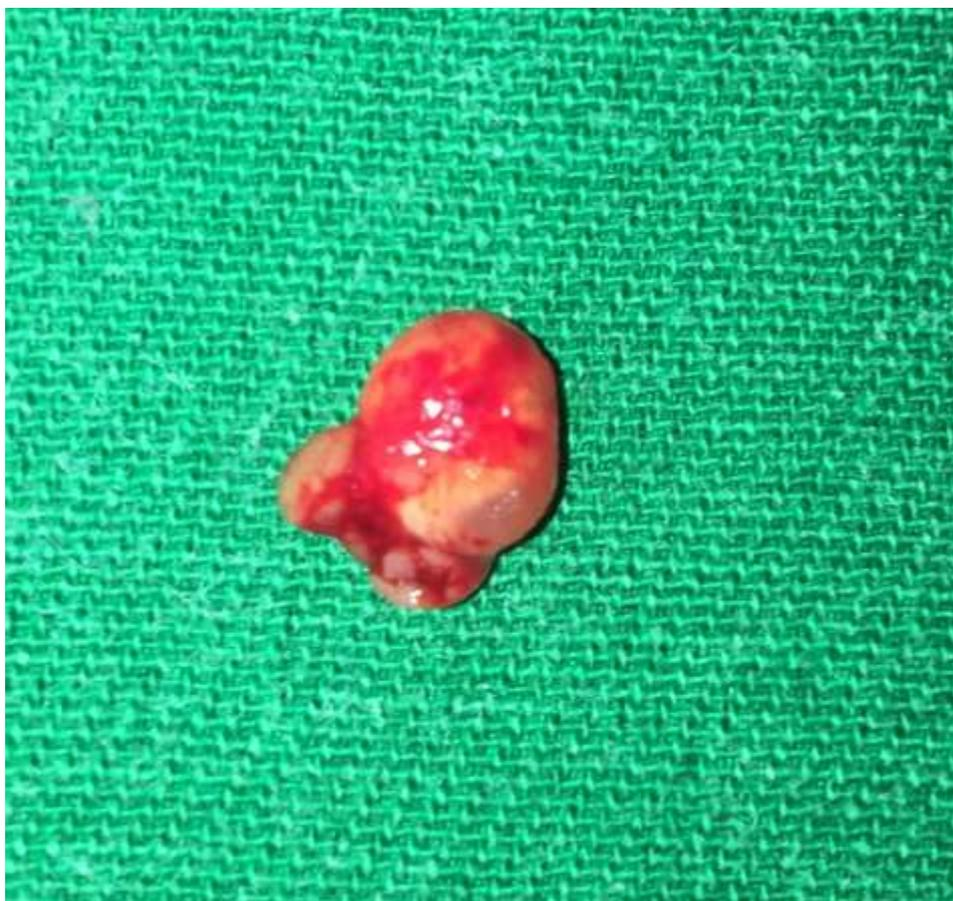

Patient name : Pugazhenth

35/M

Implant placement in 36

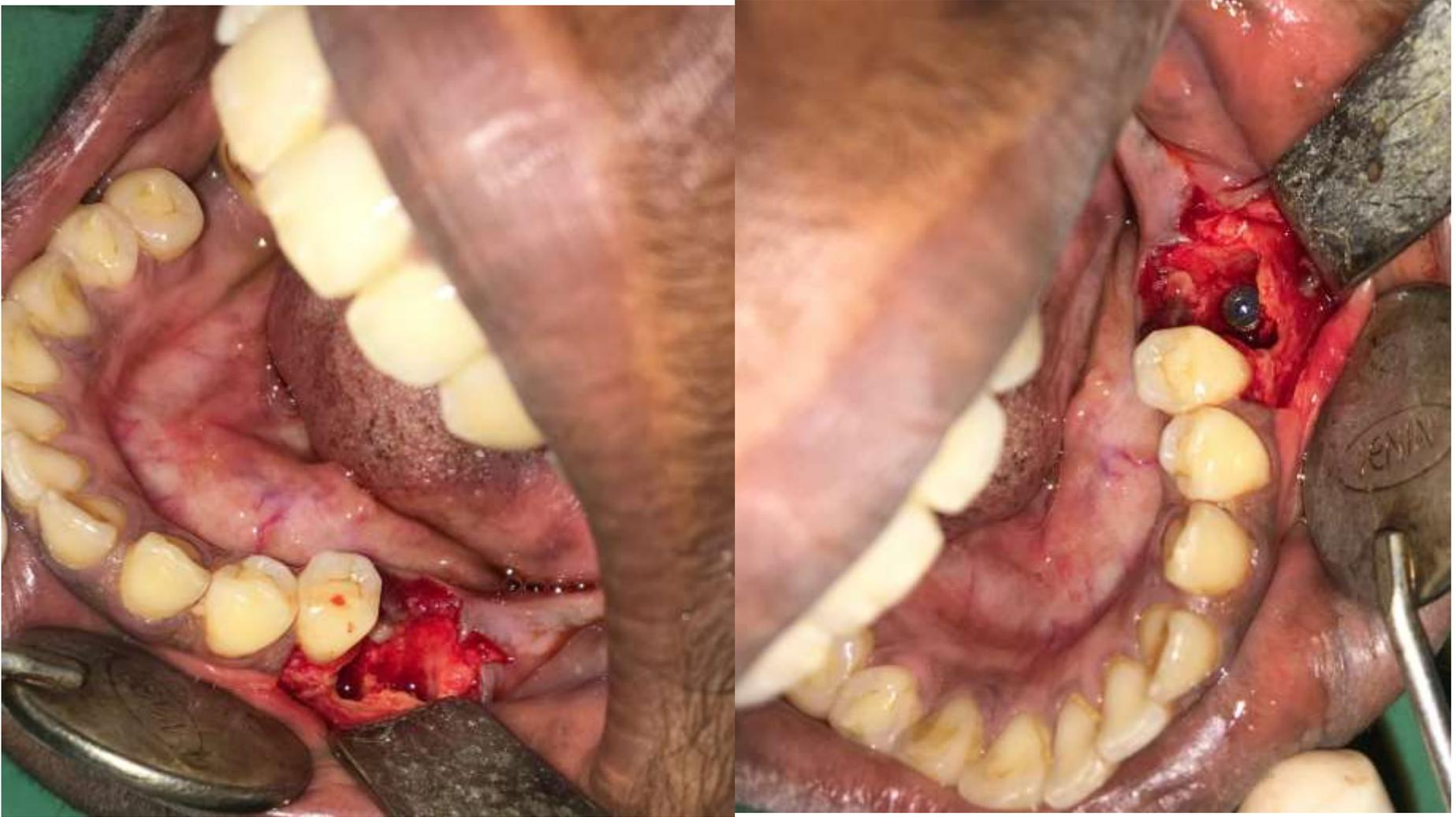

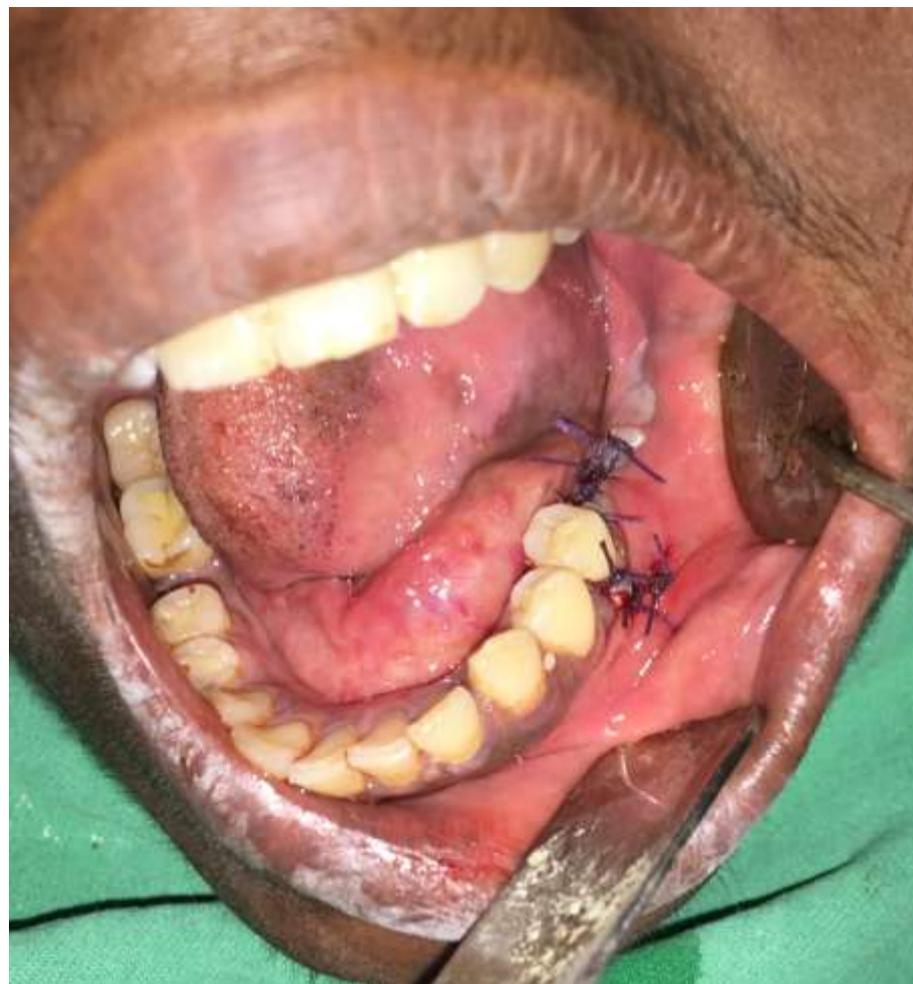

Patient name: Mr. Senthil Kumar
32/M
Implant placement in 41



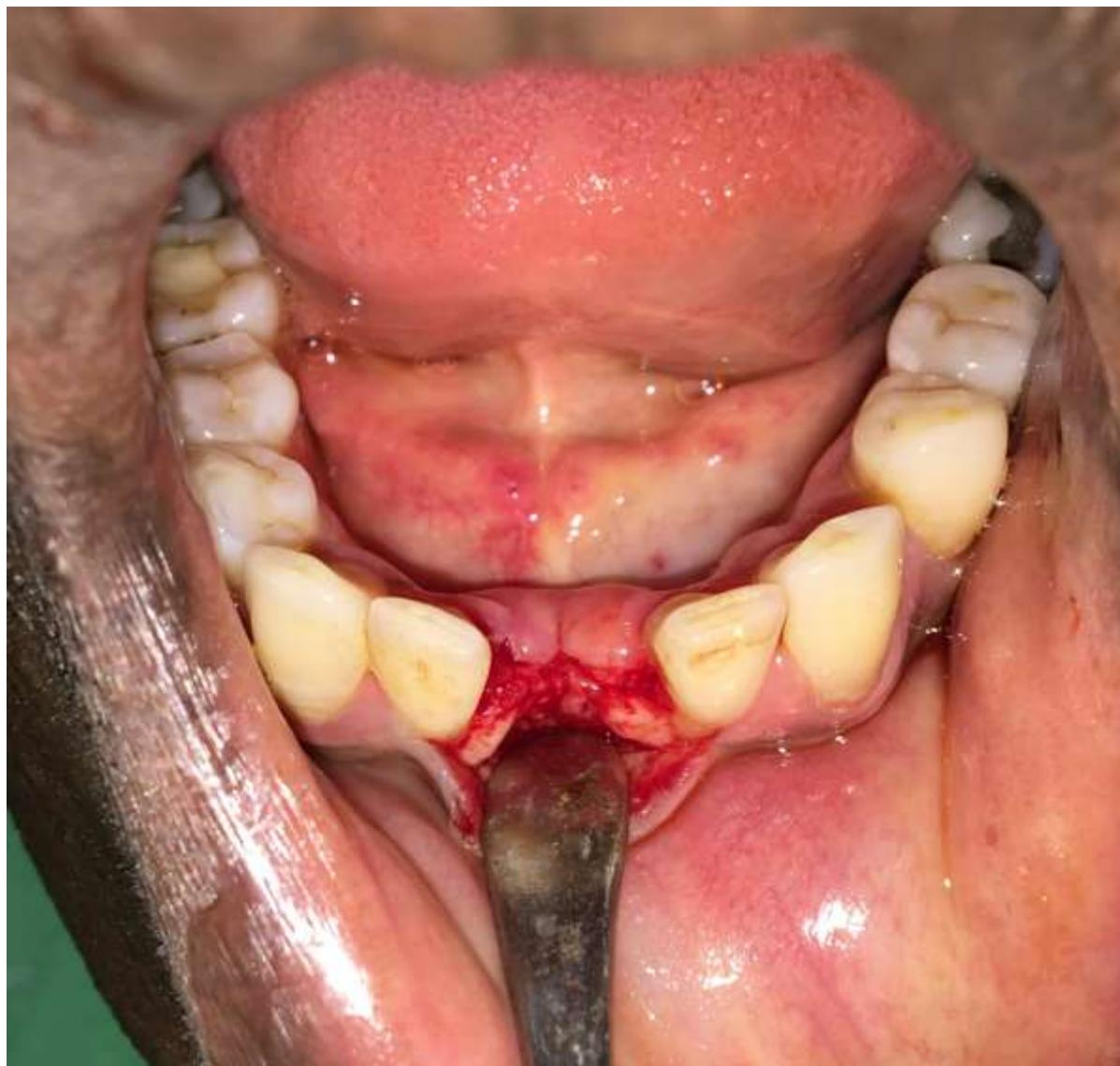

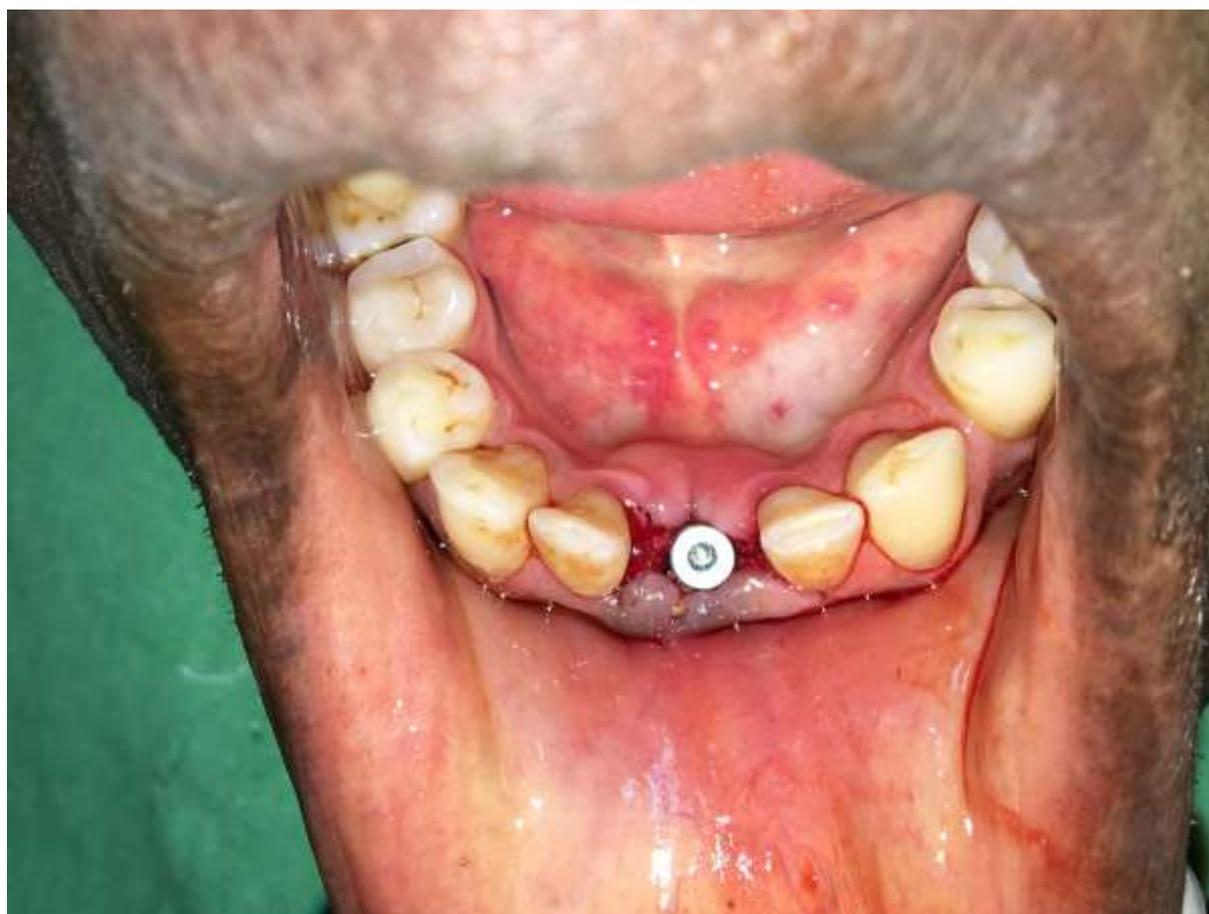

Patient name : Mr Kannan
34/M

Immediate implant placement in 36 region



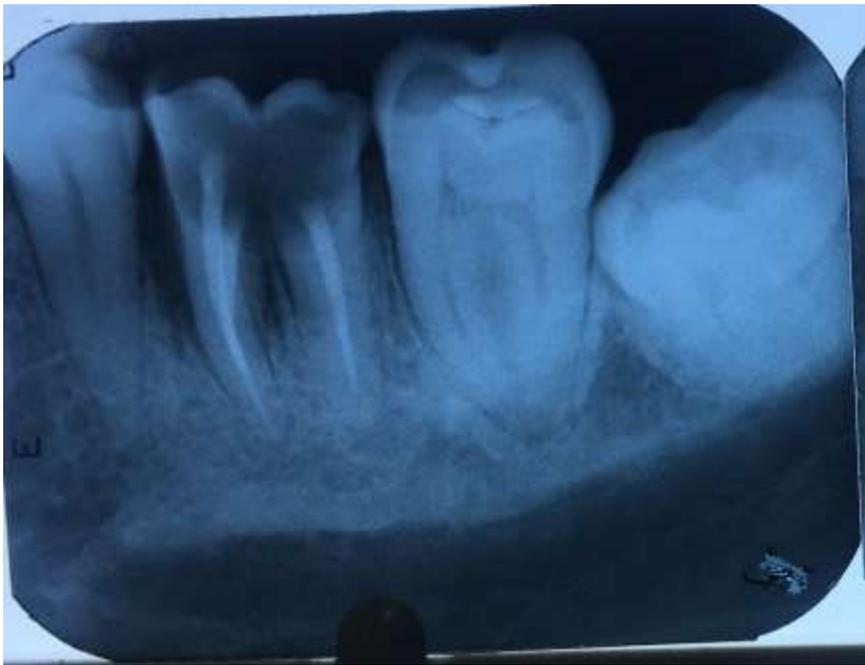

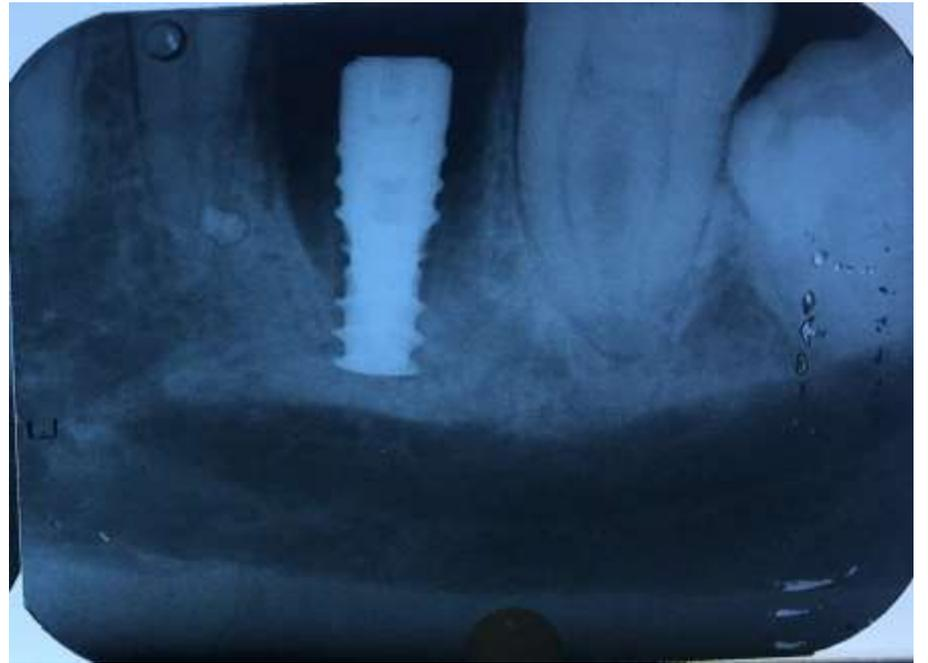

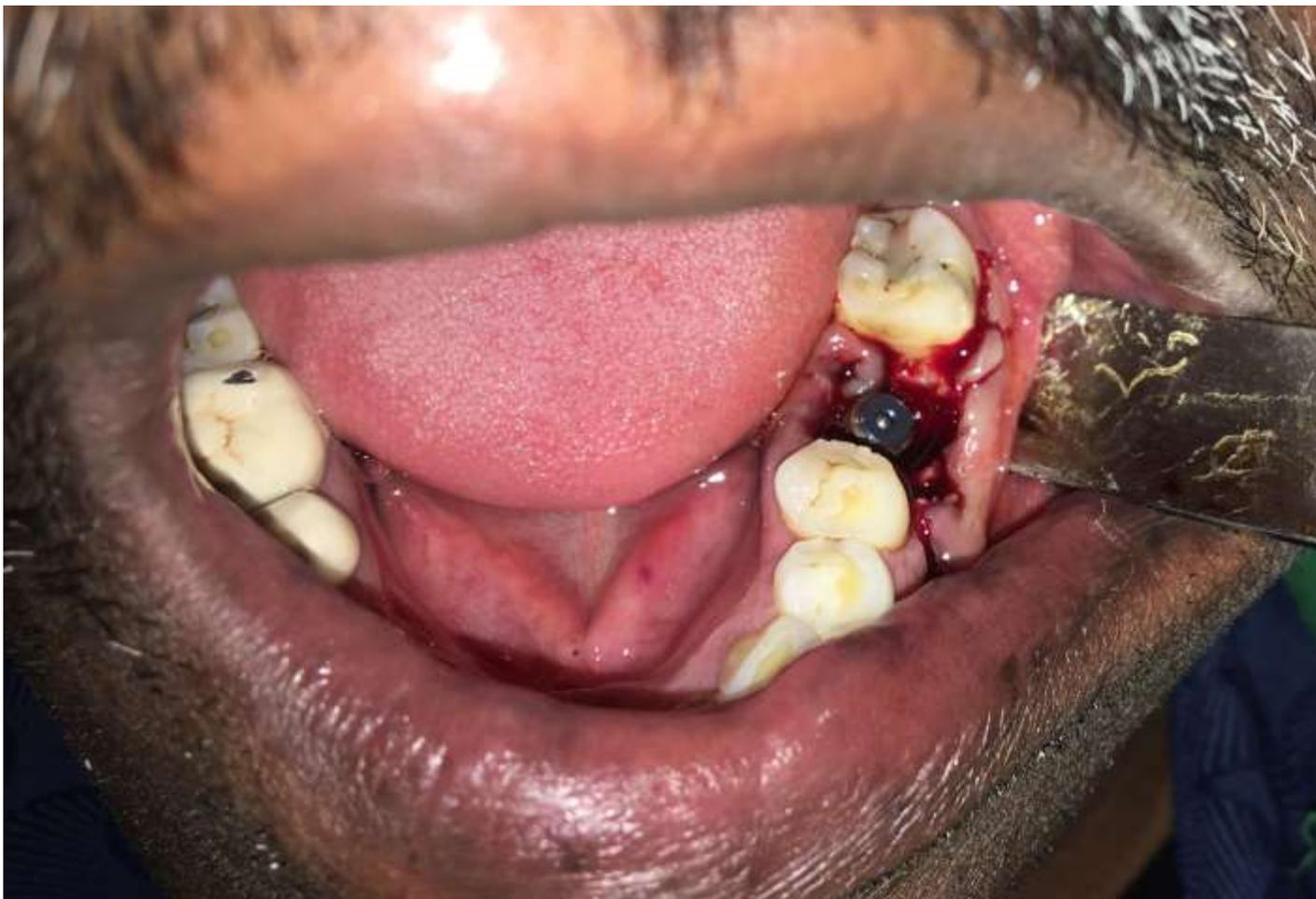

Patient name : Mr Naresh
22/M
Facial Assymetry

Preoperative



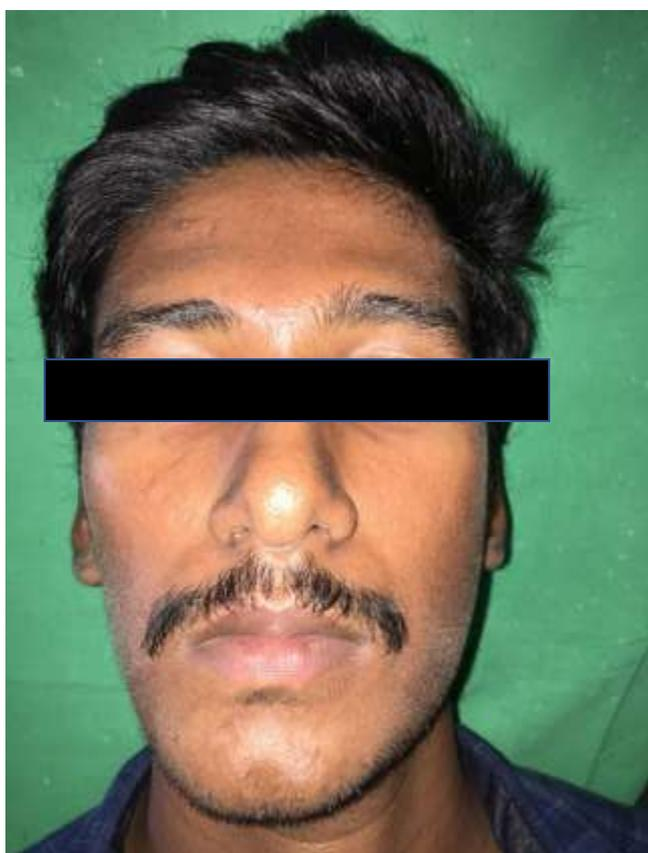

Postoperative



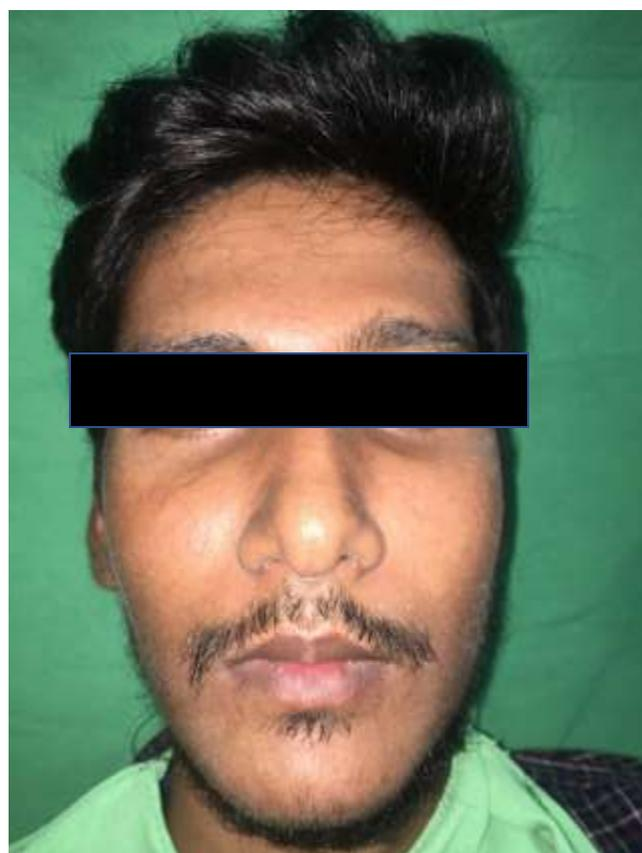

Radiographs



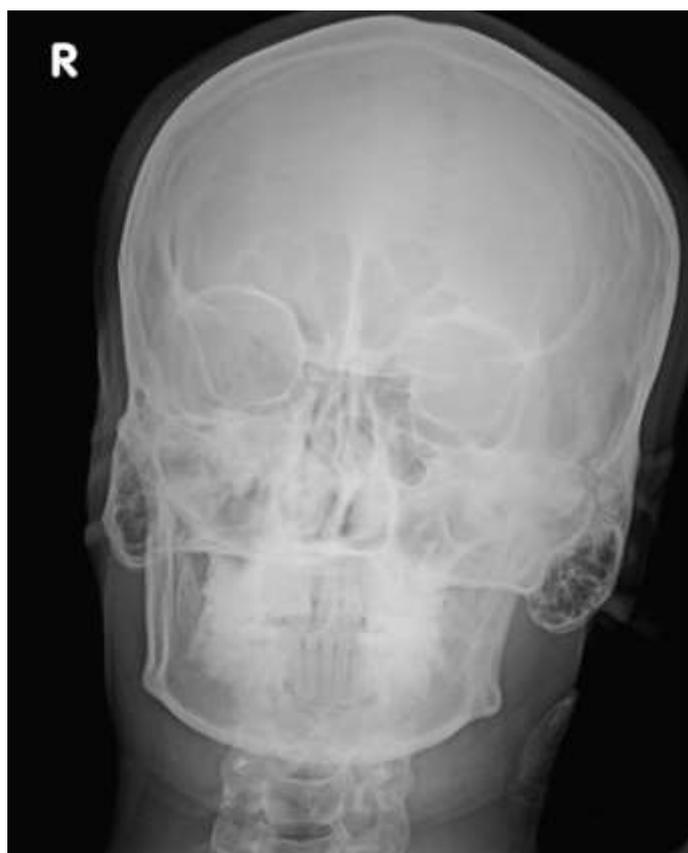

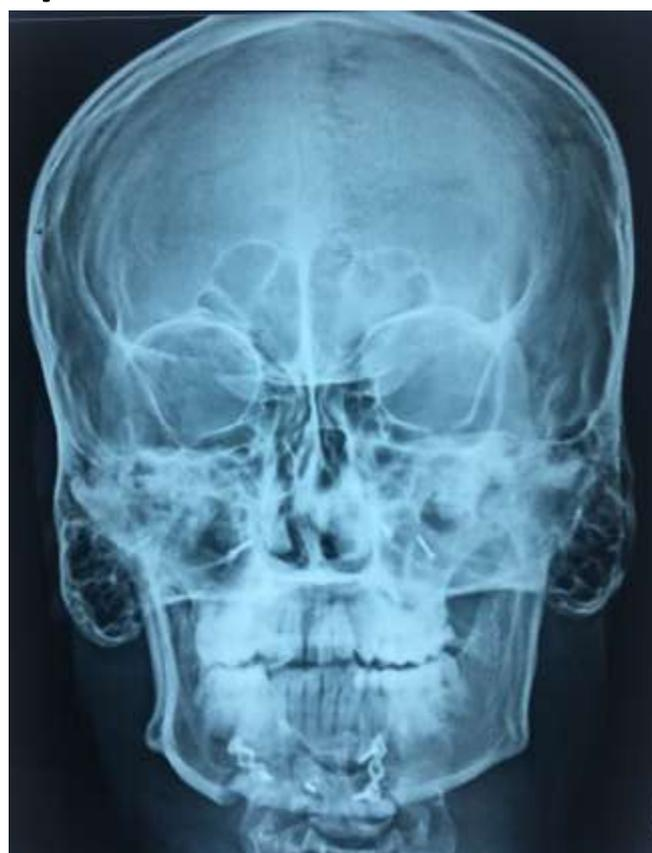

3D printing



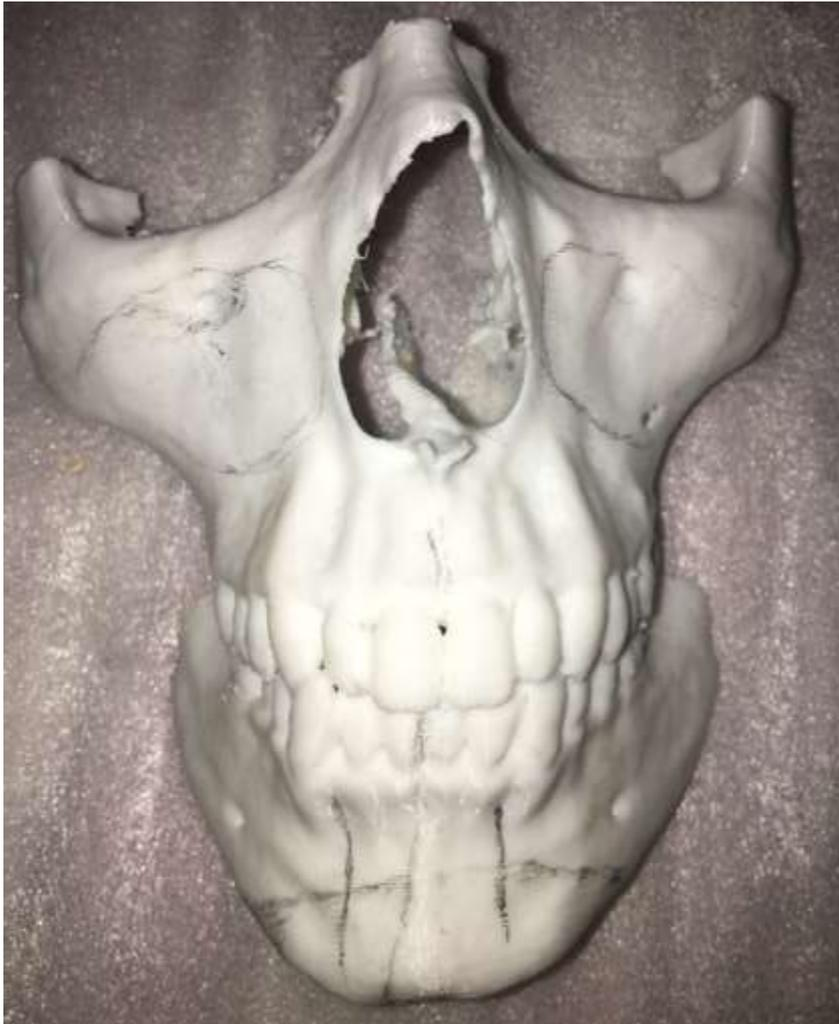

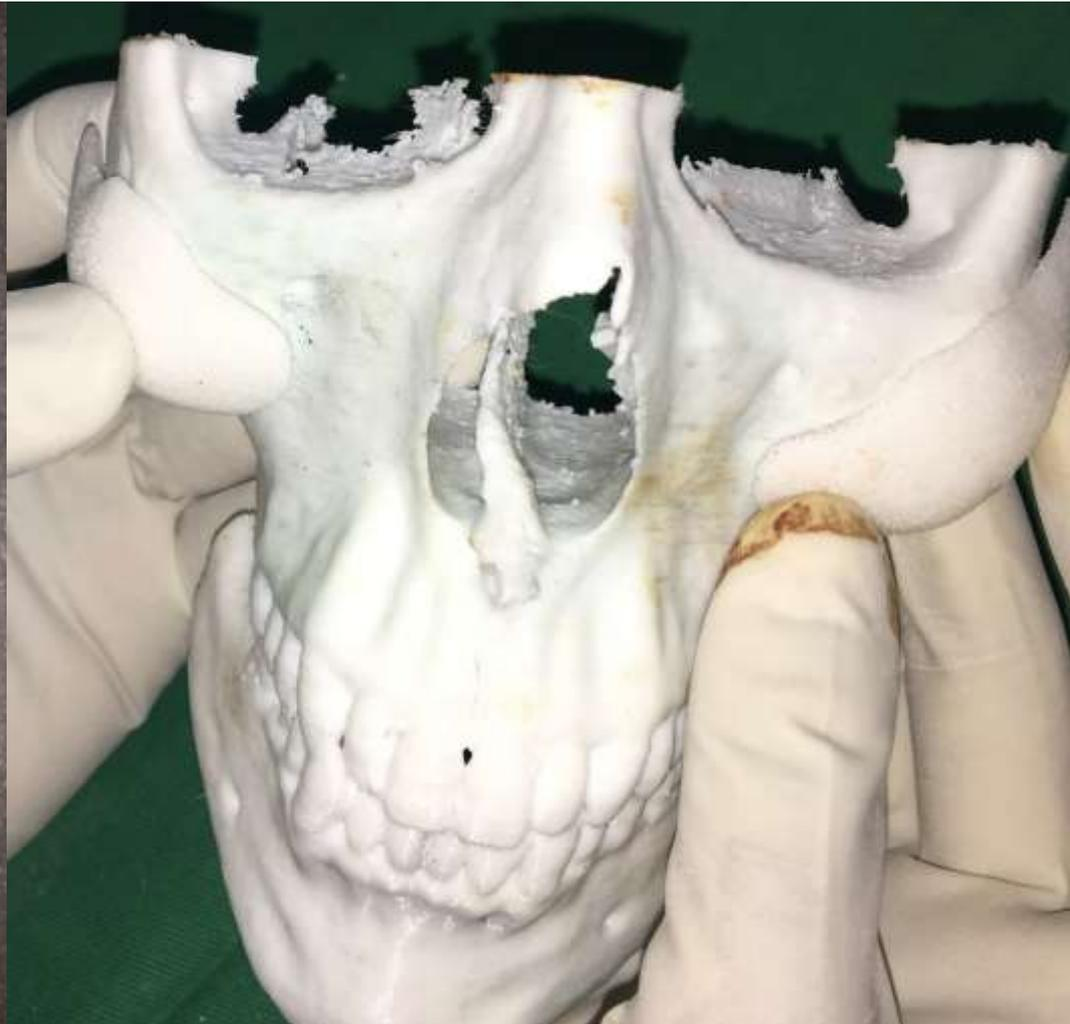

Genioplasty cuts



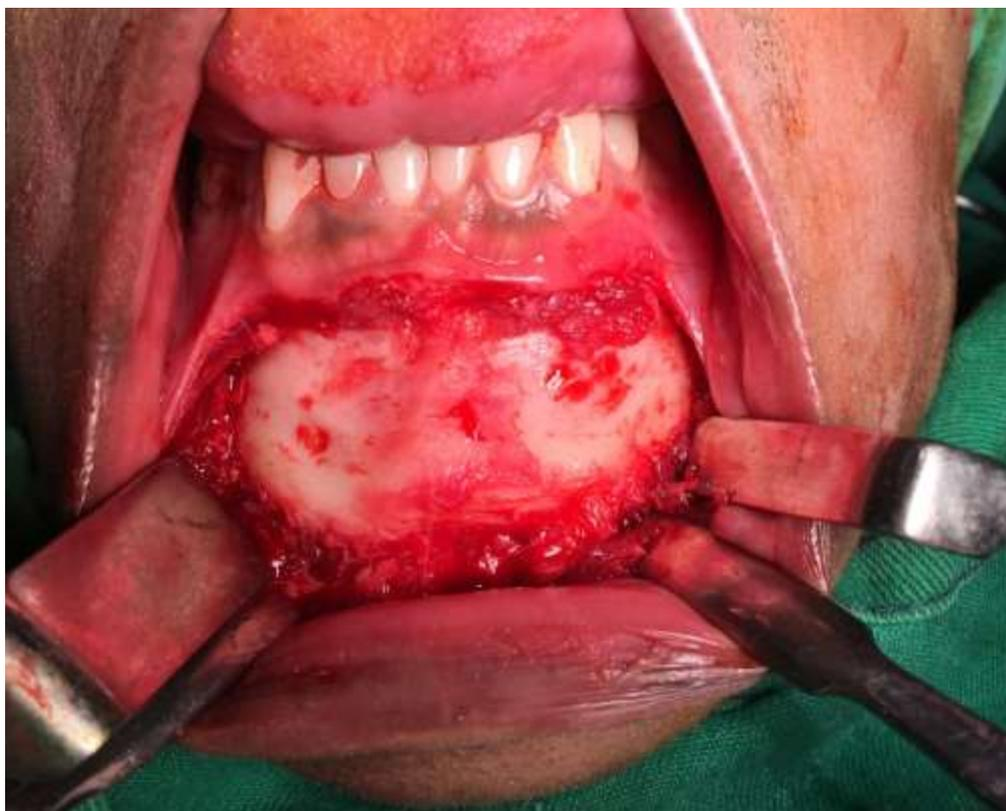

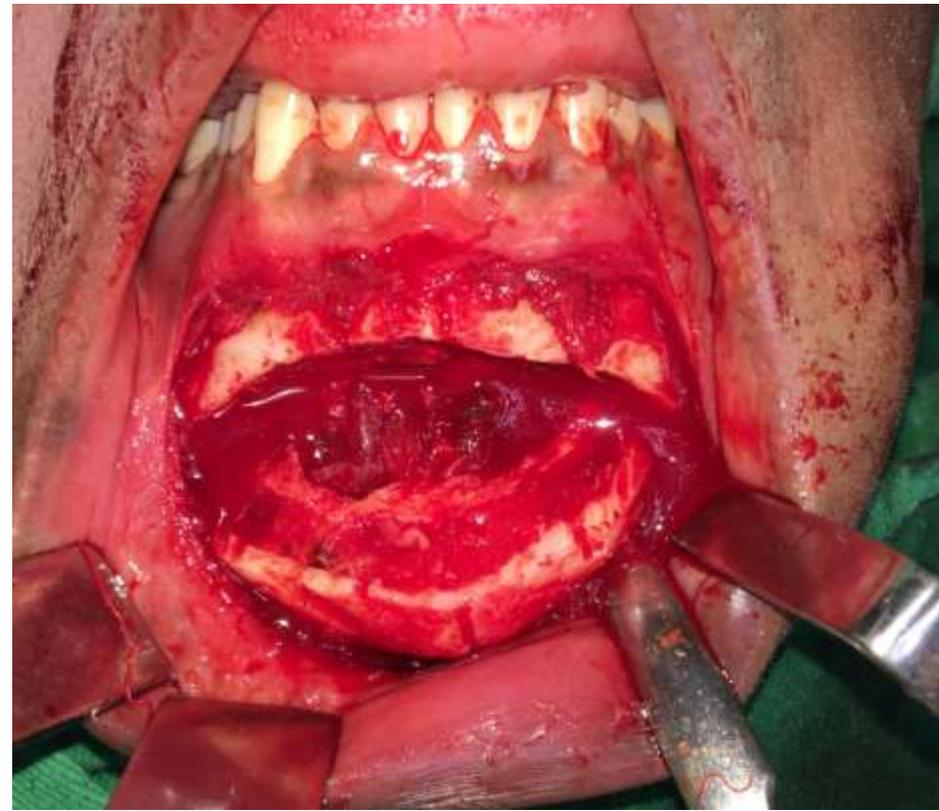

Symphysis repositioned and fixed



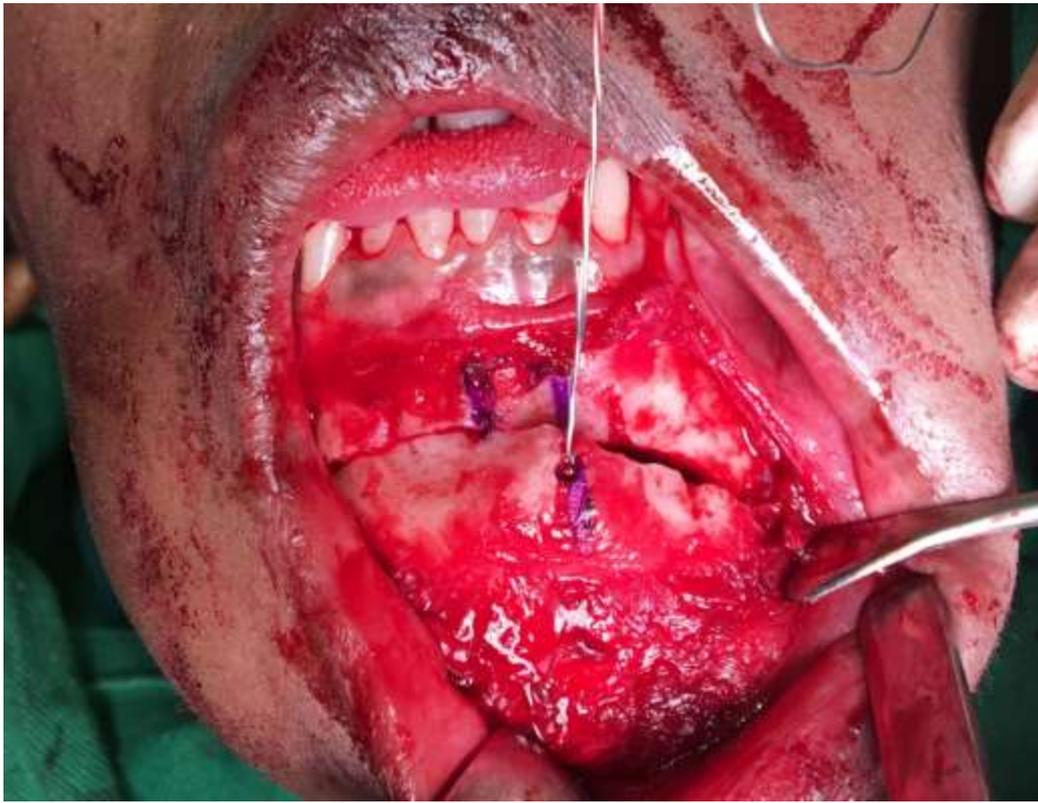

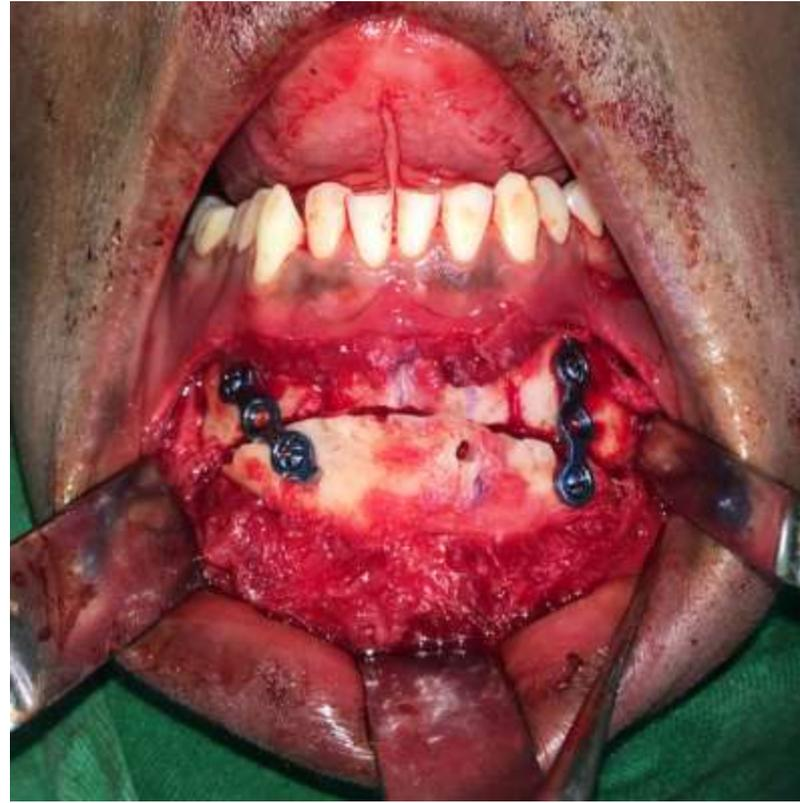

Malar augmentation



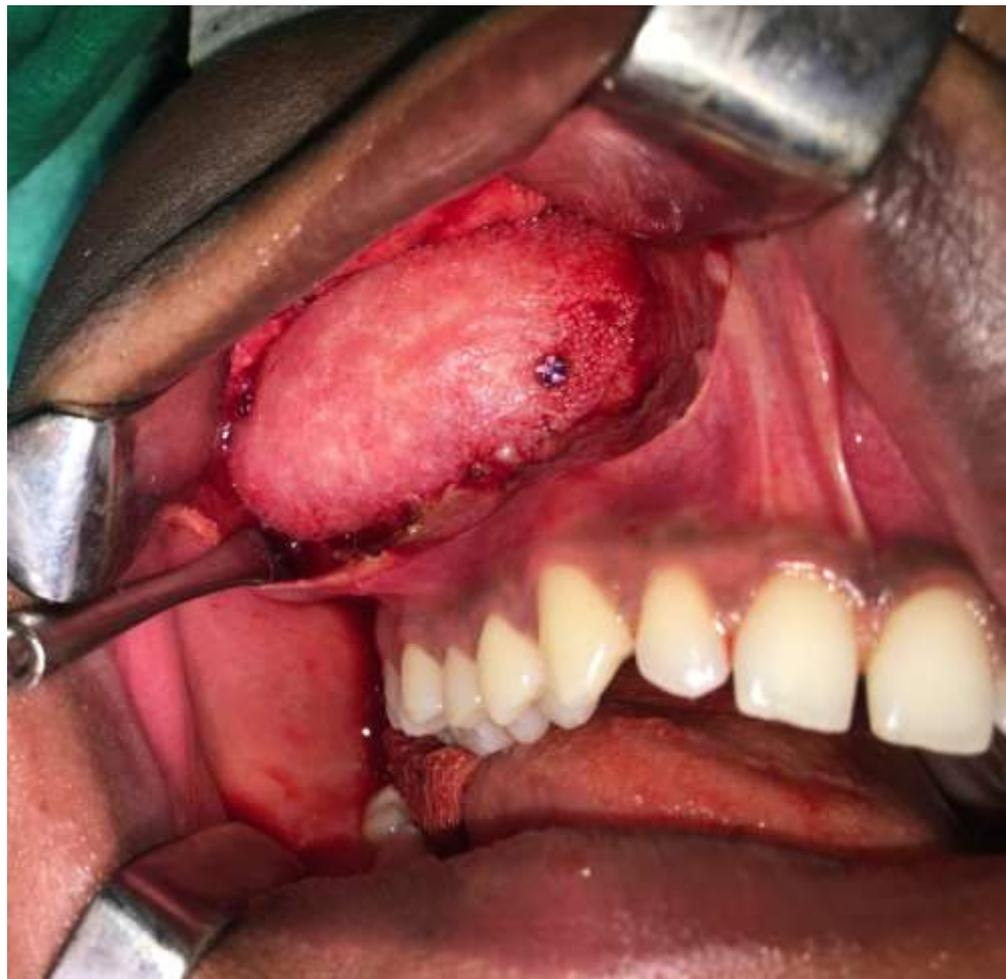

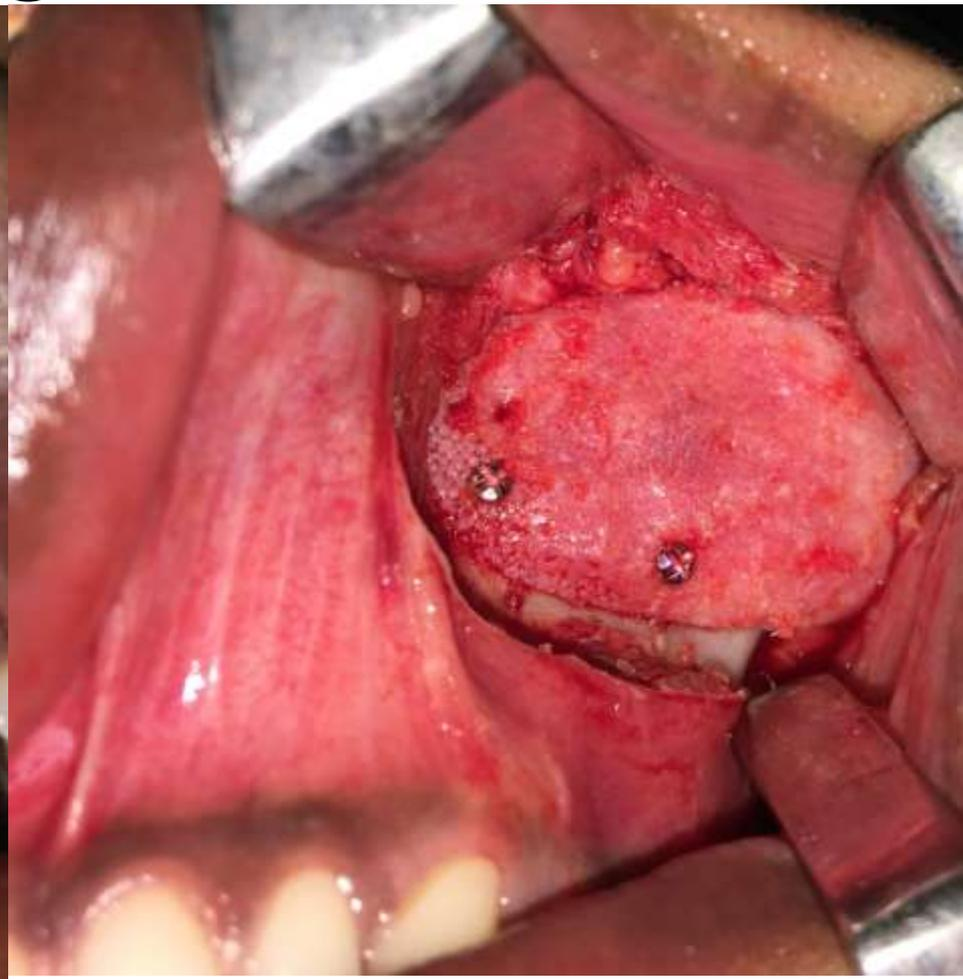

Patient name: Mrs. Shyamala
45/M

Preoperative



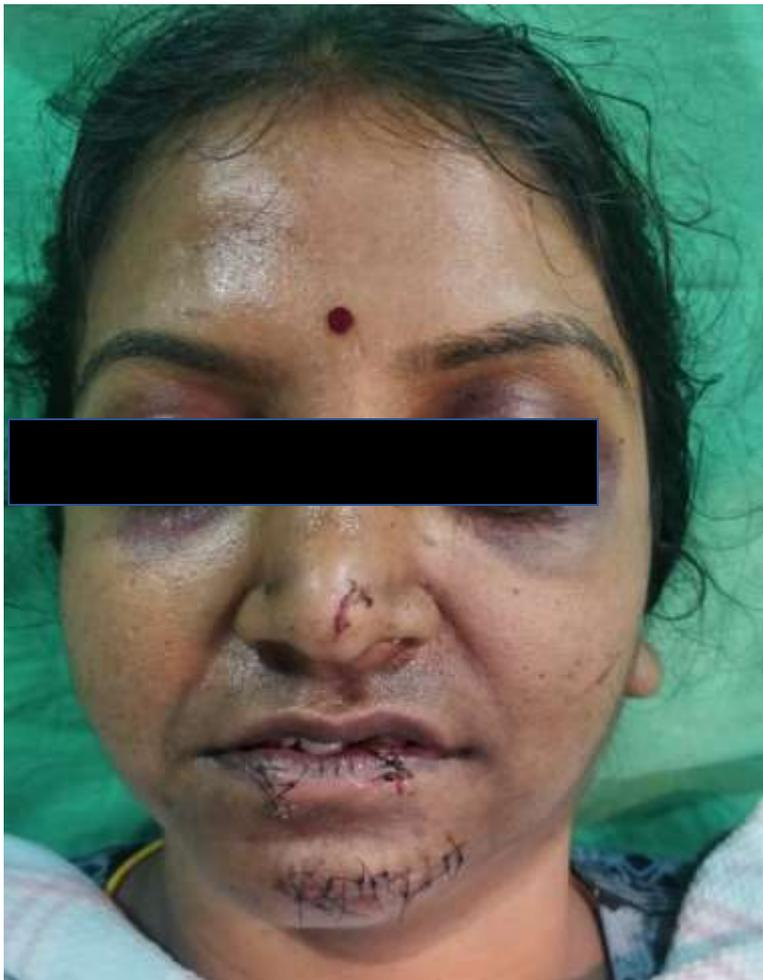

Immediate Postoperative



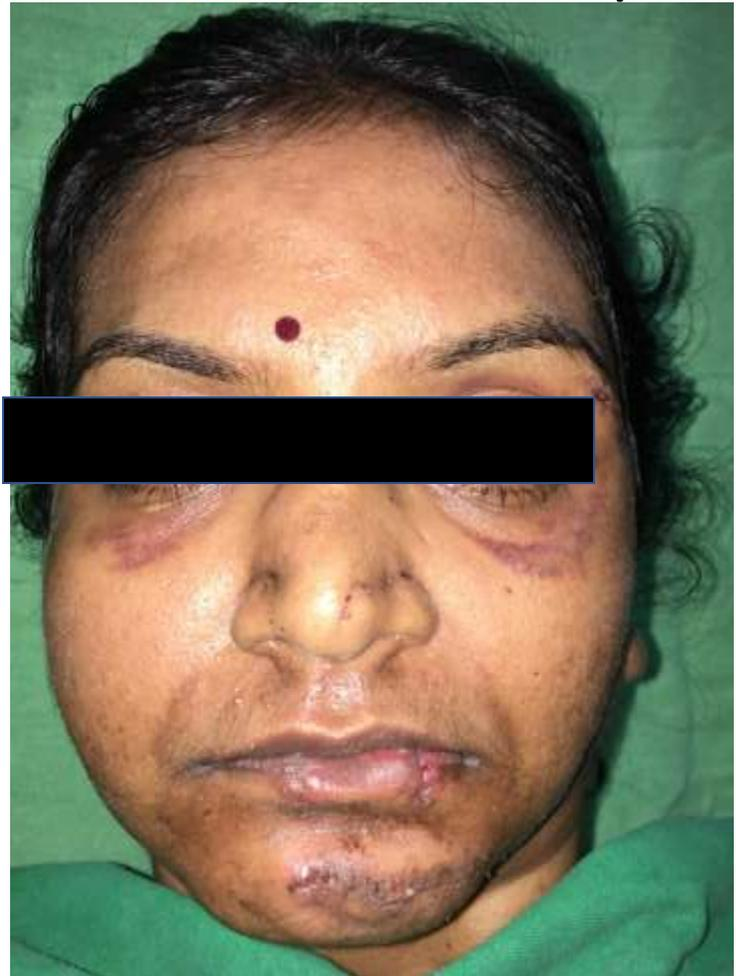

Postop 1 month



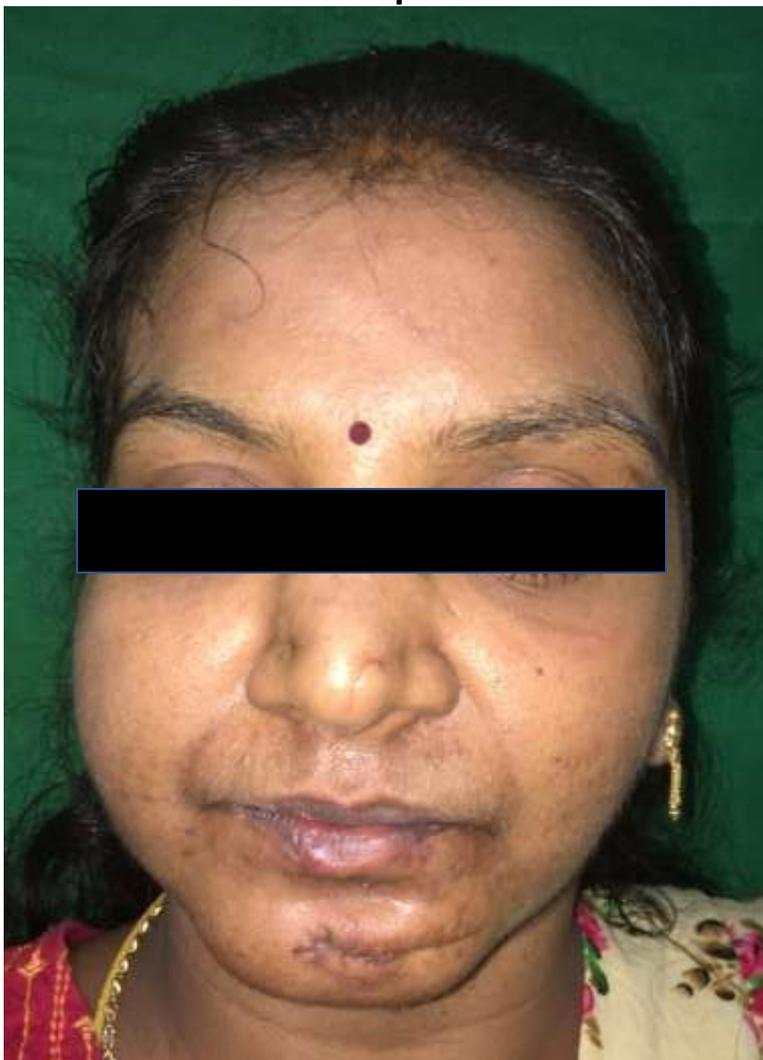

postop 3 months

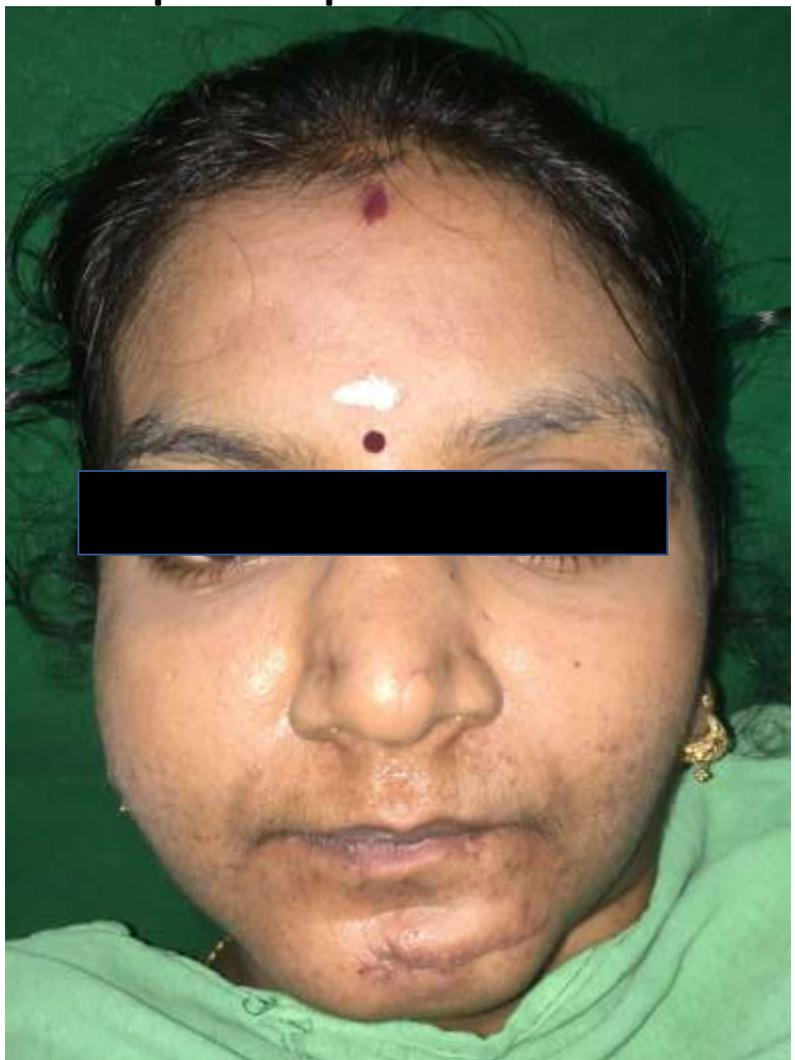

Frontozygomatic suture

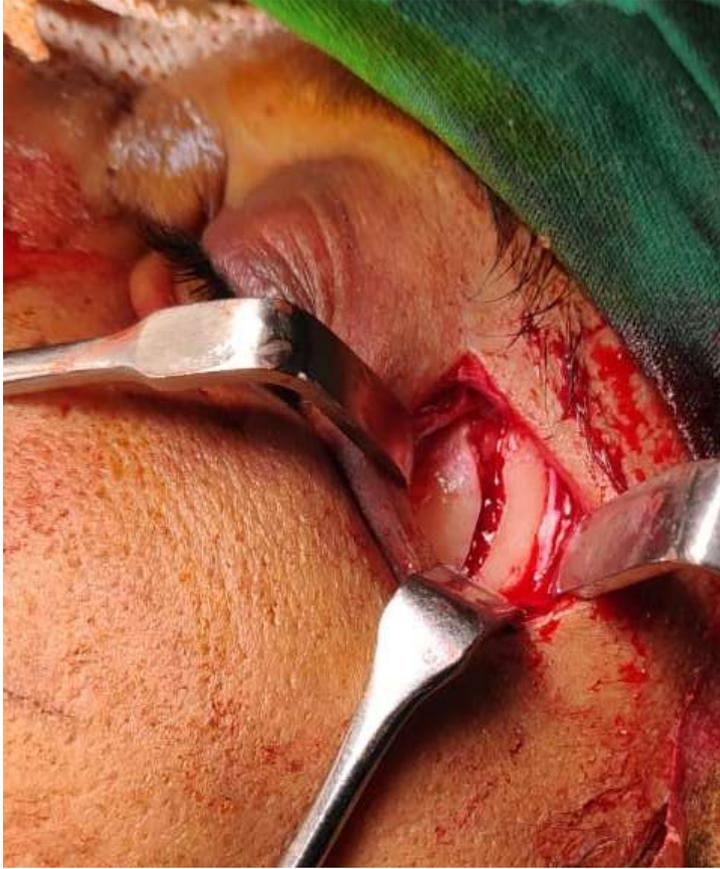

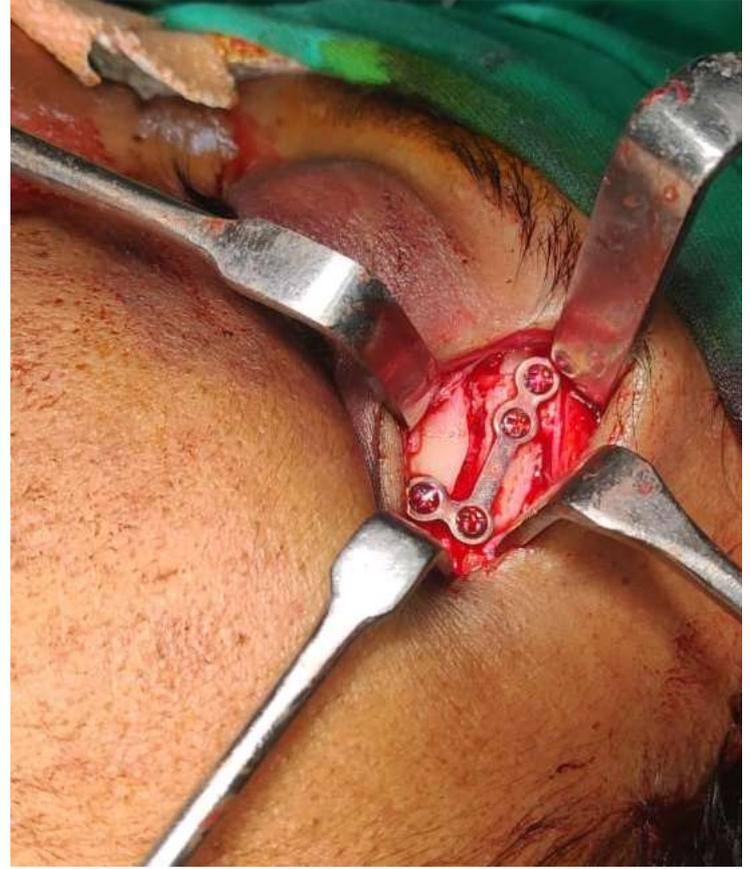

Lefort I





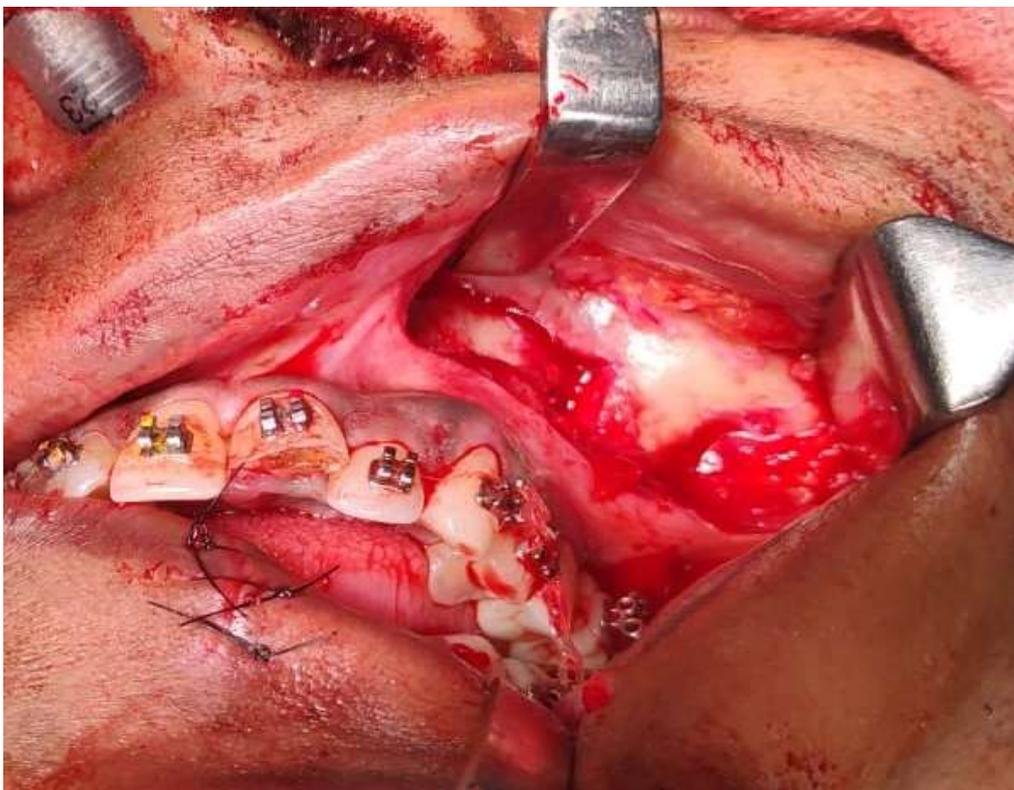

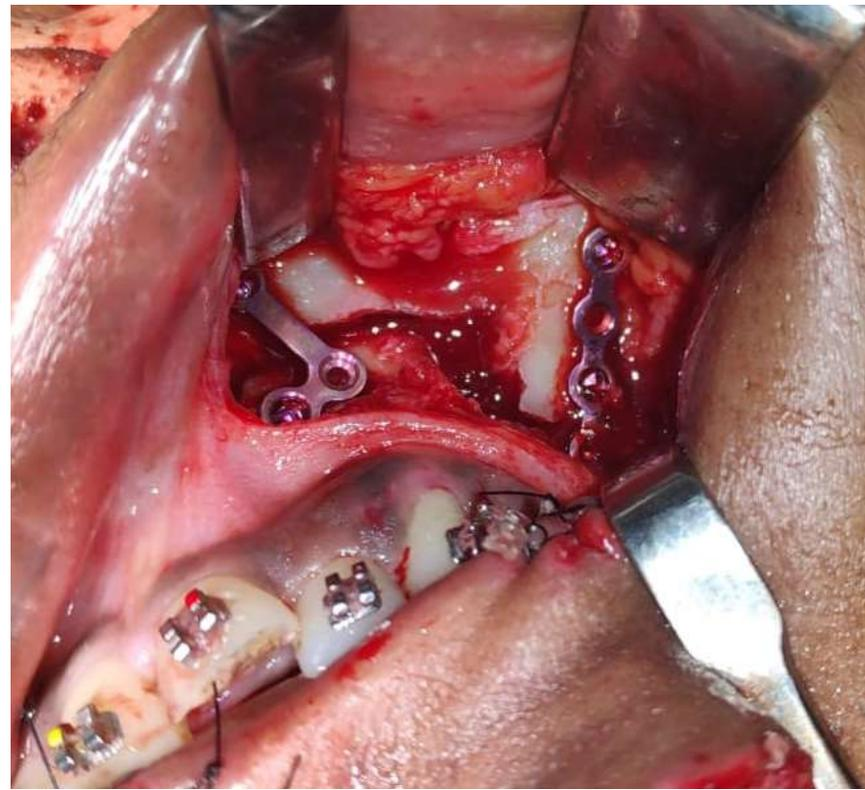

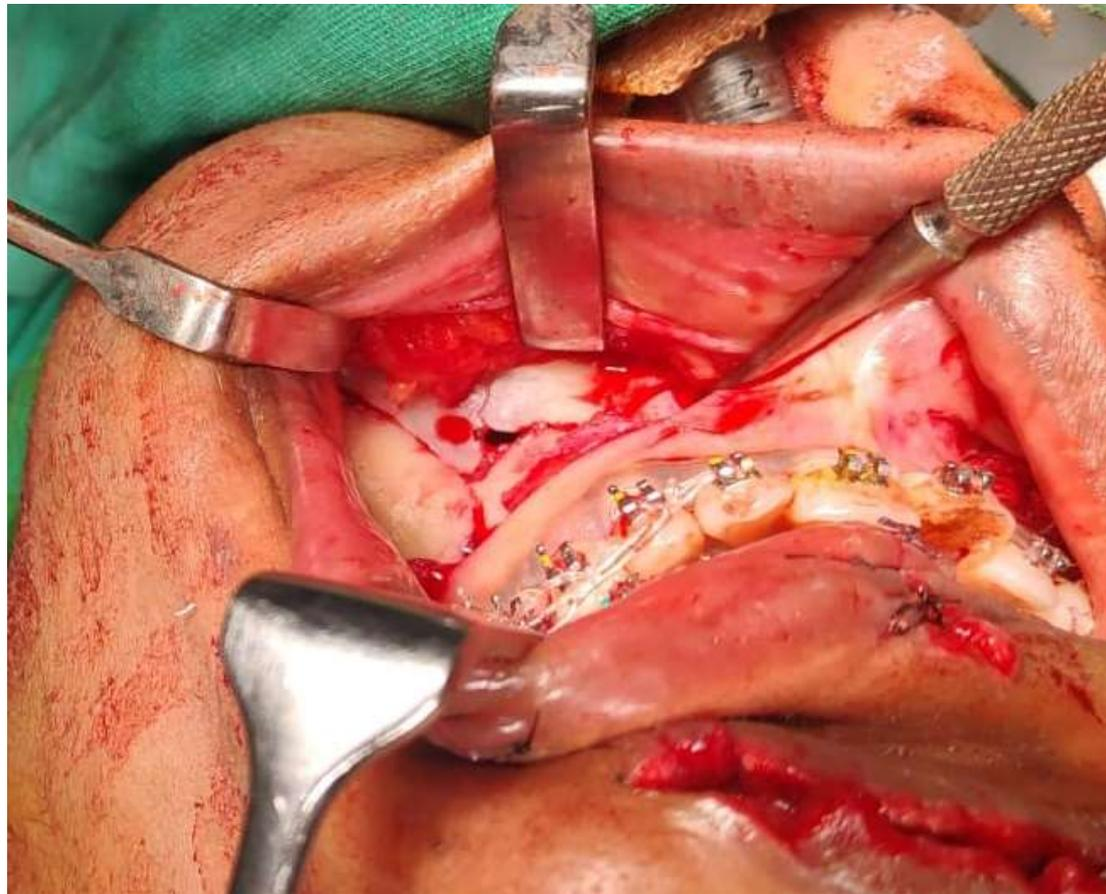

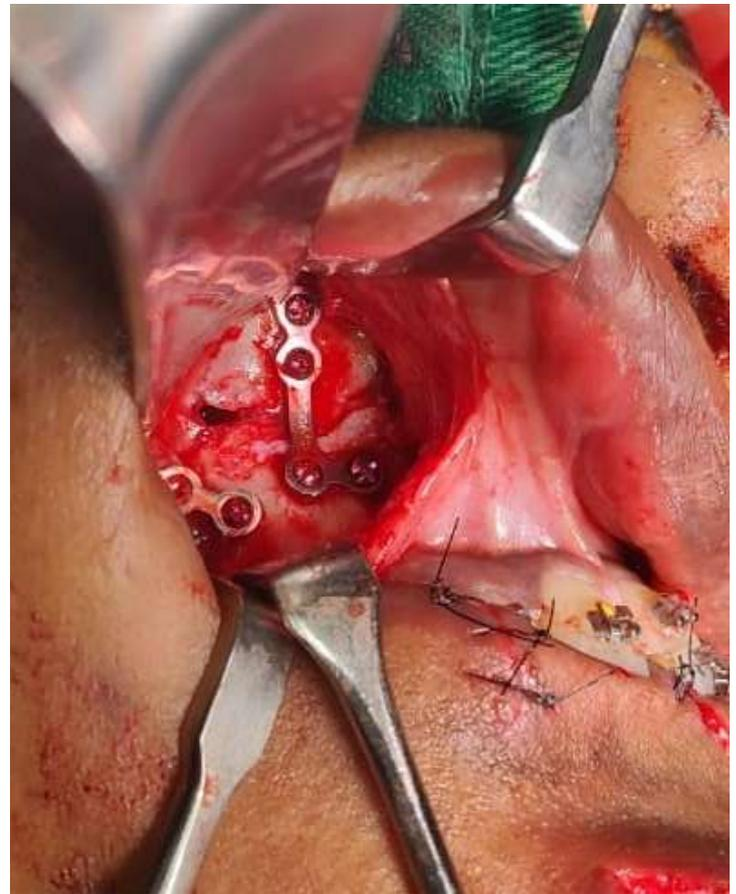

Symphysis



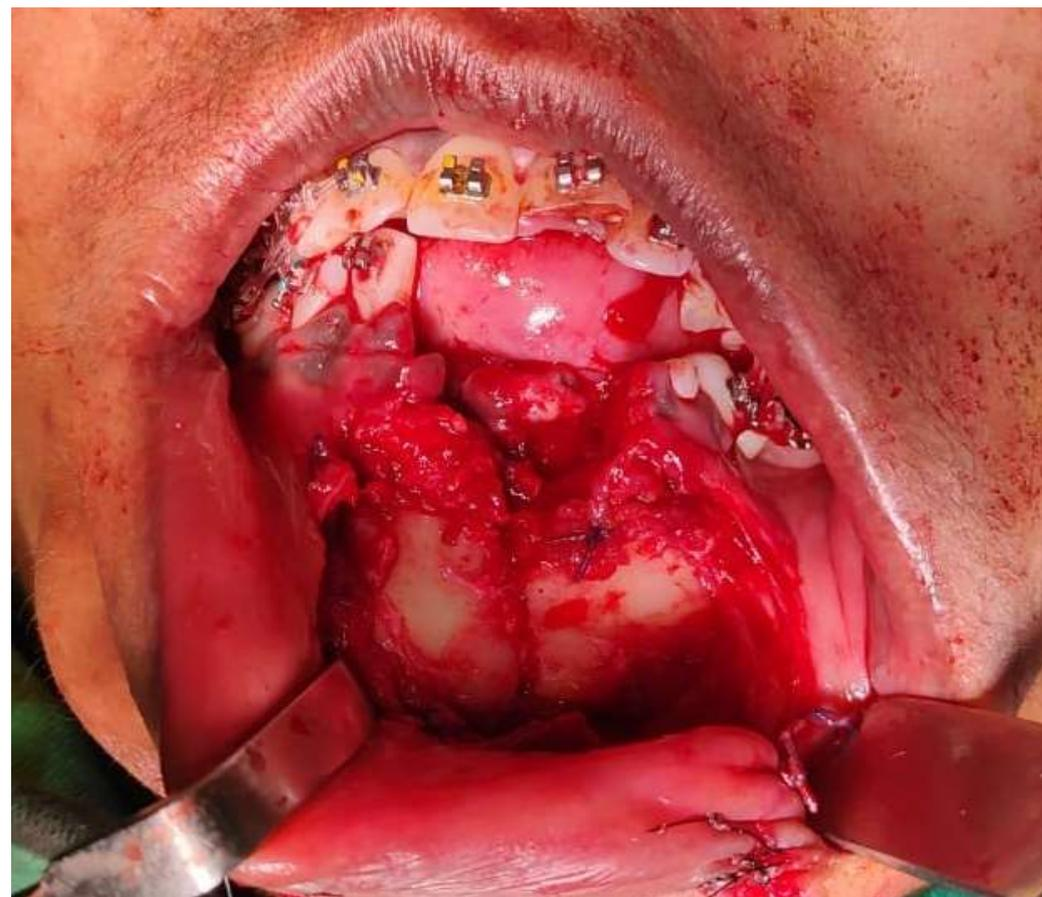

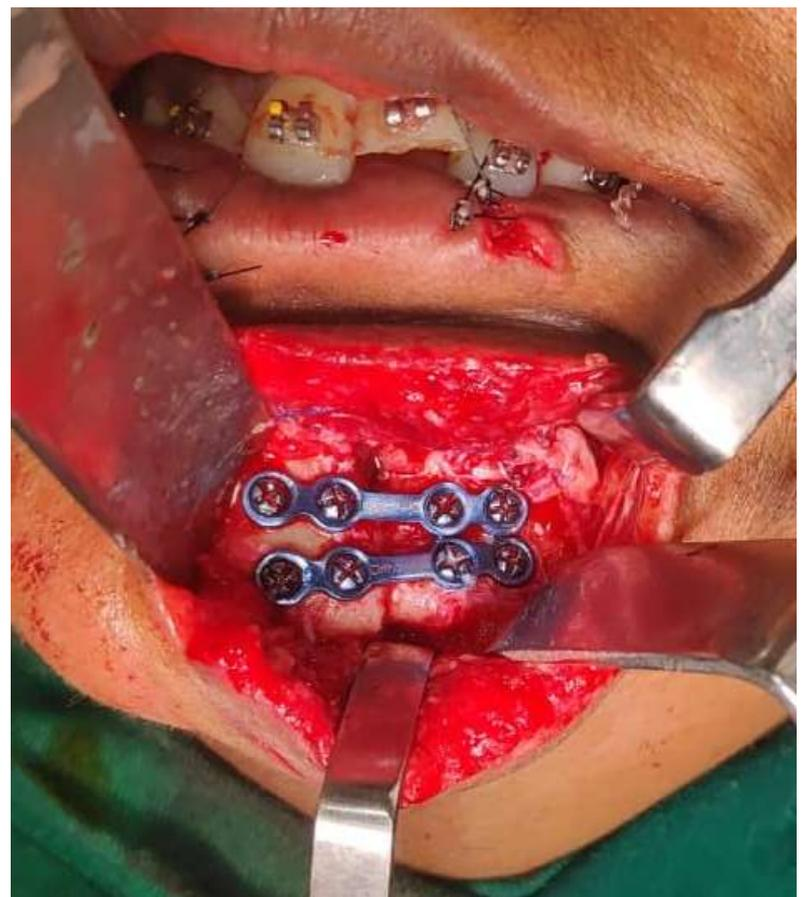

Patient name : Mr. Arunageethayan
35/M

Periapical cyst in relation to 21

Preoperative



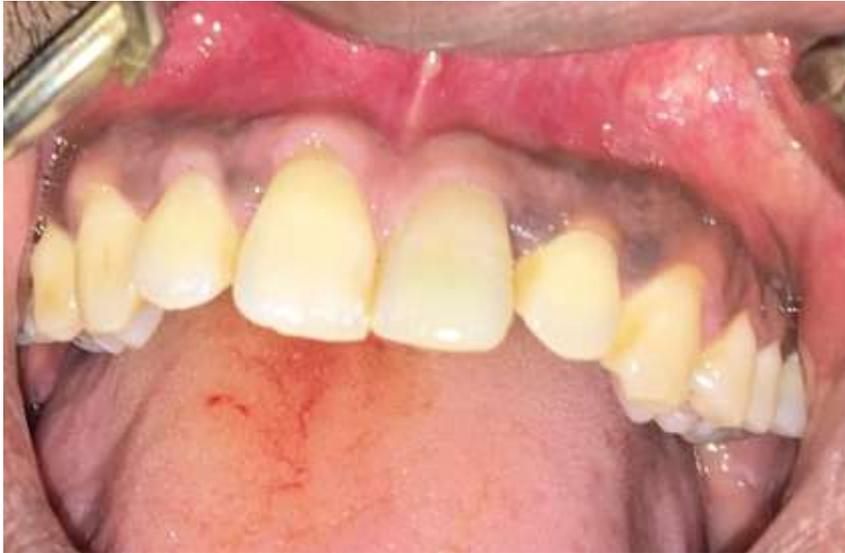

Incision



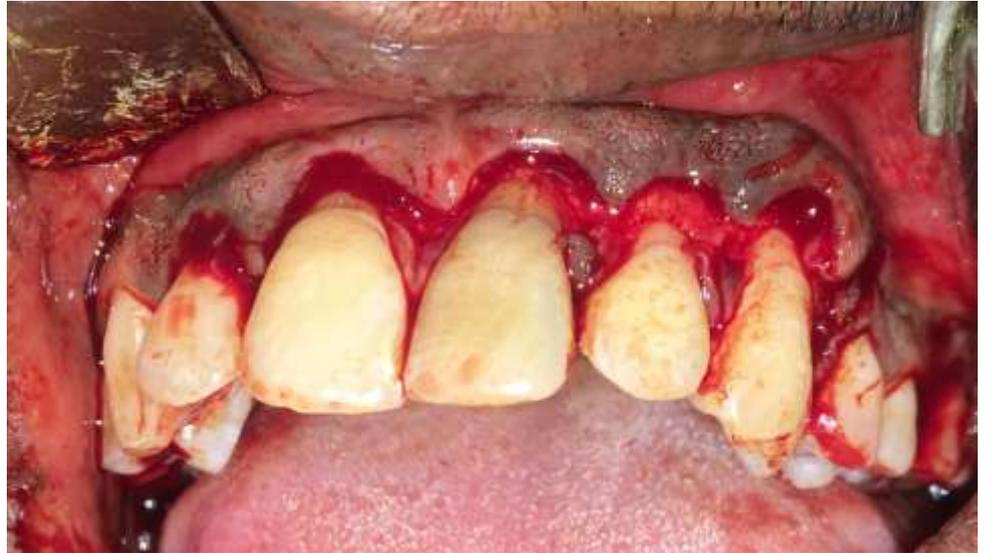

Mucoperiosteal flap



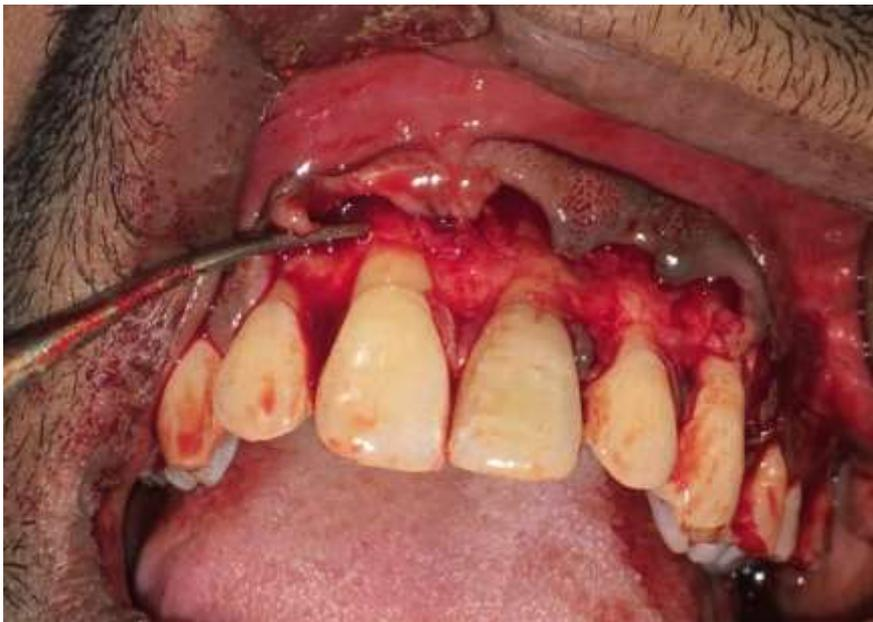

Exposure of cyst



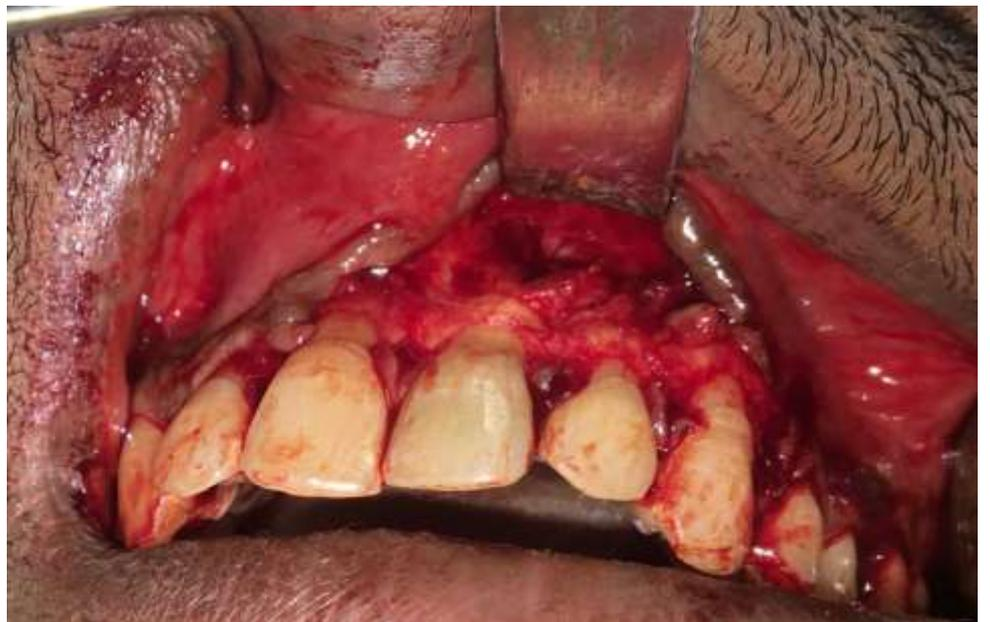

Enucleation



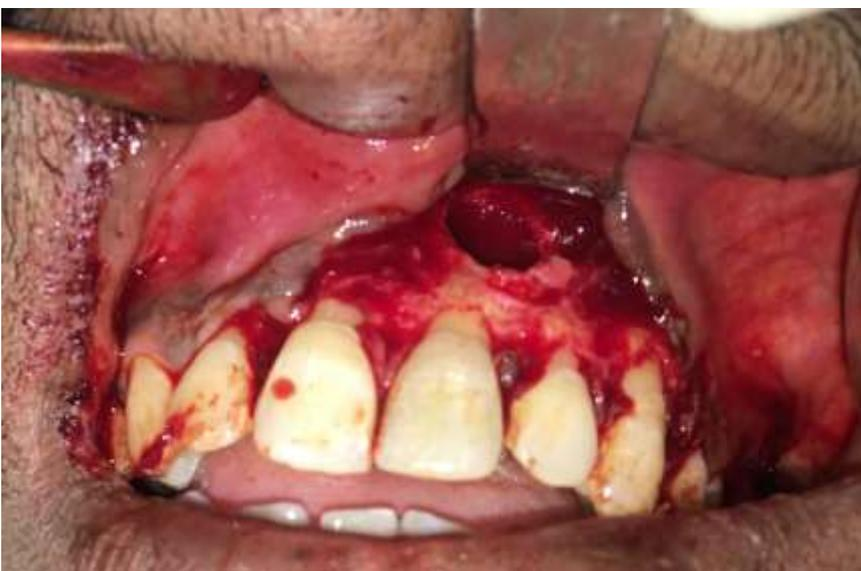

Closure

