




E – Learning Report for Theory and Practical Classes for BDS II Year

Date	23.06.2020
Subject	Microbiology
Department	Department of Microbiology
Time	8:30AM
Name of the Faculty	Dr Preethi V
Topic of the webinar	Needle stick injury & Post exposure prophylaxis
No of students attended	96
E-Resource Platform	
Meeting ID	493 677 3461
Password	12134
Video Link	https://drive.google.com/file/d/113pUY6NhfgKq536FvQW9PRl8cCm2FjwX/view?usp=drivesdk

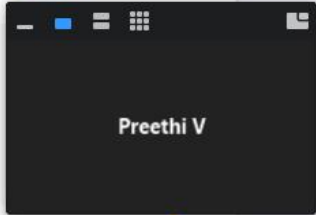


You are viewing Preethi V's screen


View Options ▾


NEEDLE STICK INJURY & POST-EXPOSURE PROPHYLAXIS


Dr. V.Preethi
Asst. Professor,
Microbiology, CHRI




Preethi V


 Unmute ^


 Stop Video ^

 97
Participants

 Chat

 Share Screen

 Record

 Reactions

Leave


Information icon | You are viewing Preethi V's screen | View Options

What is occupational exposure?

- Percutaneous injury (e.g., needle or sharp)
- Contact with the mucous membrane of eye/mouth
- Contact with non-intact skin (abraded or dermatitis)
- Contact with intact skin when duration prolonged (e.g., several minutes or more)


Preethi V





Unmute | Start Video | Participants (97) | Chat | Share Screen | Record | Reactions | Leave

  You are viewing Preethi V's screen View Options ▾

Preethi V

Three blood-borne viruses which are most commonly involved in occupational transmission:
Human immunodeficiency virus (HIV)
Hepatitis B virus (HBV) and
Hepatitis C virus (HCV)

 Unmute  Start Video

 96 Participants  Chat  Share Screen  Record  Reactions  Leave

Participants (97)	Participants (97)	Participants (97)	Participants (97)
Find a participant	Find a participant	Find a participant	Find a participant
SR Swethaa Ravichandran (Me) [Muted] [Video]	G Chet Gokulakannan Ravi [Muted] [Video]	J Janani J [Muted] [Video]	L Lakshmi Priya [Muted] [Video]
MC Microbiology Chettinad ... (Host) [Muted] [Audio]	D Danie Rajasekar [Muted] [Video]	JK Janani K [Muted] [Video]	LJ Lincy Jenisha [Muted] [Video]
Afreen Hassan [Muted] [Video]	DN DEEPA NAGAPPAN [Muted] [Video]	J Jay ram [Muted] [Video]	Lisha Krishnasamy [Muted] [Video]
Akarna R [Muted] [Video]	Deepika Balamurugan [Muted] [Video]	J Joshini.M [Muted] [Video]	LS Lovisha Seles [Muted] [Video]
AR Akshya Ramanujam [Muted] [Video]	GP Gayathri P [Muted] [Video]	Kamalesh Kamalesh [Muted] [Video]	MR Malavika Raja [Muted] [Video]
AK AlaguPriyadarshni Kasinaathan [Muted] [Video]	Gayathri Sathiyamoorthy [Muted] [Video]	k Kansitha Kannan [Muted] [Video]	Marajitha Devi M [Muted] [Video]
AN Ameer Nisha [Muted] [Video]	G Gladson Samuel [Muted] [Video]	KS Karthick Sharan [Muted] [Video]	Max Million [Muted] [Video]
AS Anandh S [Muted] [Video]	GK Govartheni K A [Muted] [Video]	KK kaviya Kv [Muted] [Video]	Monica Anbarasan [Muted] [Video]
A Anandhi Arunachalam [Muted] [Video]	HR Haritha R [Muted] [Video]	KT Kavya T [Muted] [Video]	NA Nathashri A [Muted] [Video]
AK Anandhi K [Muted] [Video]	HN Harshini N [Muted] [Video]	k keerthigaa ponnusamy [Muted] [Video]	N Niranzan N [Muted] [Video]
A aravind [Muted] [Video]	HR Harshithaa R [Muted] [Video]	KS Kiruthika sri [Muted] [Video]	P PadmaPriyadarshine [Muted] [Video]
A Ashifa.s [Muted] [Video]	HE Hyma Edward [Muted] [Video]	KC Krithika G [Muted] [Video]	Pavithra .M [Muted] [Video]
Ashish Suresh [Muted] [Video]	IK Imra Kaleel [Muted] [Video]	L Lakshana Dhyaneswaran [Muted] [Video]	PI Perarivalan I [Muted] [Video]
BP Bhavana Priyanka reddy [Muted] [Video]	Janani Ck [Muted] [Video]	LS Lakshikha Sree [Muted] [Video]	a Pon Aruna R [Muted] [Video]
Invite Unmute Me Raise Hand	Invite Unmute Me Raise Hand	Invite Unmute Me Raise Hand	Invite Unmute Me Raise Hand

Participants (97)

Q Find a participant

P	Priskilla		
PV	Prithivraj V		
PD	PRIYA DHARSHINI.C		
P	Priya Sriram		
	Raghul P		
R	Raja Rajeswari		
R	Rakshana		
R	Rekha Dillibabu		
R	Ria Parashar		
RB	Rishi Bala		
RT	Riyukta Talupur		
RK	Rohini Karthikeyan		
RR	Roshni Ramesh		
S	S.Priyadharshini		

Invite Unmute Me Raise Hand

Participants (97)

Q Find a participant

S	S.Shahnaz Fathima		
S	Sandhya		
SS	sandhya selvakumar		
S	Sangetha Mahendran		
SN	Sanjna Narendran		
S	Saraswathy Selvam		
SL	Sathyapriya L		
SS	Shirin Sumaya		
	Shreya Subramanian		
SS	Sindhuja Sri		
SR	Sinduja R		
SP	siva priya B		
	Sneha M.S.		
S	Sneha Pinky		

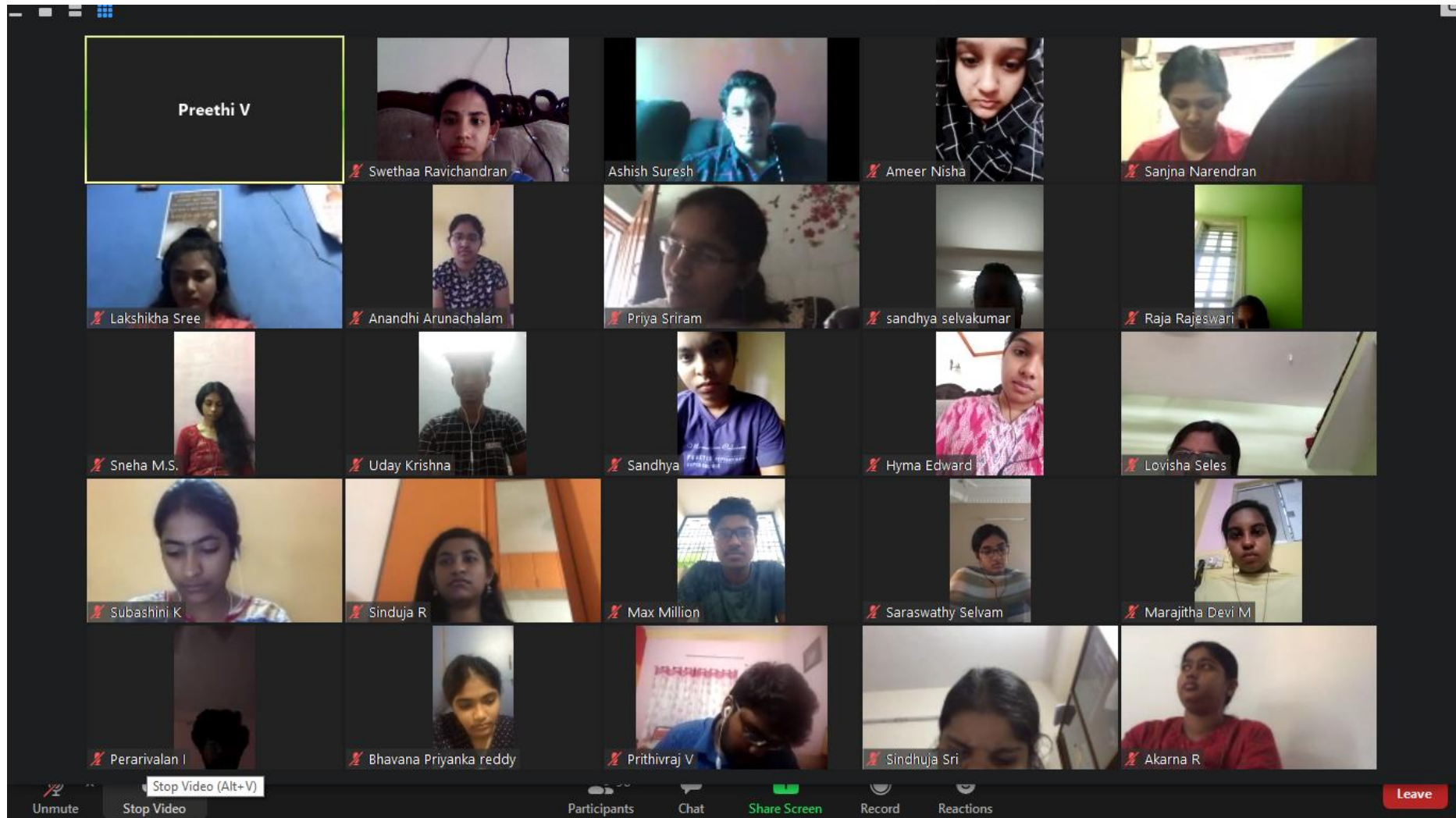
Invite Unmute Me Raise Hand

Participants (97)

Q Find a participant

S	Sneha Pinky		
SK	Sobana Kuppuraman		
ST	sriram T		
S	Subashini K		
SR	Sugi Rathna		
	Sujith Supradeep		
S	Sushanthika		
SK	Suweadha K		
SS	Swetha S		
U	Uday Krishna		
US	Udhmal Shabika S		
UG	Umacharan G B		
	Ashish Suresh		
	Pooja Ravi		

Invite Unmute Me Raise Hand



Preethi V

Swethaa Ravichandran

Ashish Suresh

Ameer Nisha

Sanjna Narendran

Lakshikha Sree

Anandhi Arunachalam

Priya Sriram

sandhya selvakumar

Raja Rajeswari

Sneha M.S.

Uday Krishna

Sandhya

Hyma Edward

Lovisha Seles

Subashini K

Sinduja R

Max Million

Saraswathy Selvam

Marajitha Devi M

Perarivalan I

Bhavana Priyanka reddy

Prithivraj V

Sindhuja Sri

Akarna R

Unmute

Stop Video (Alt+V)

Participants

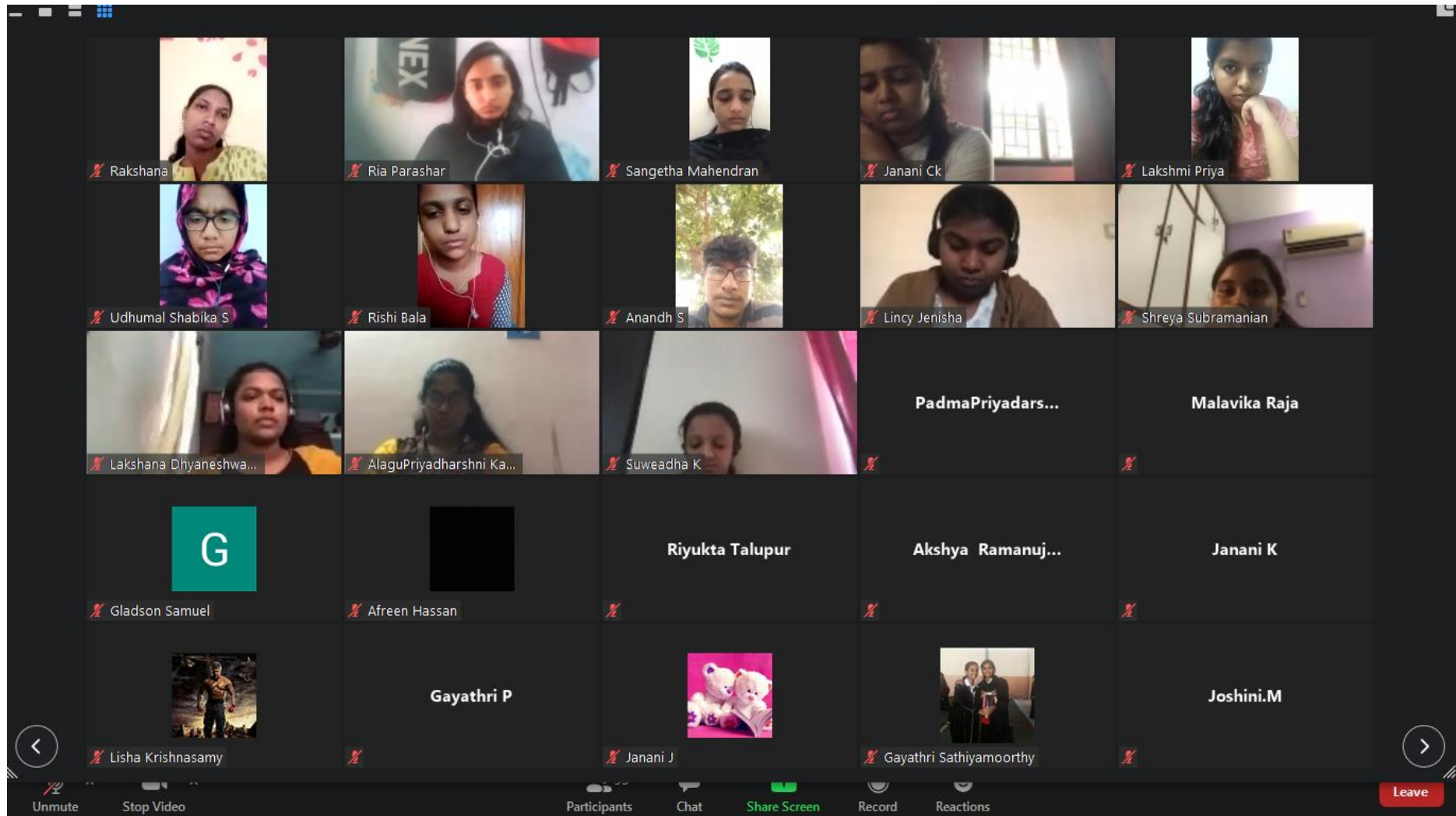
Chat










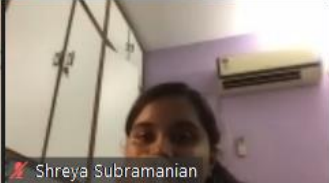















Share Screen

Record

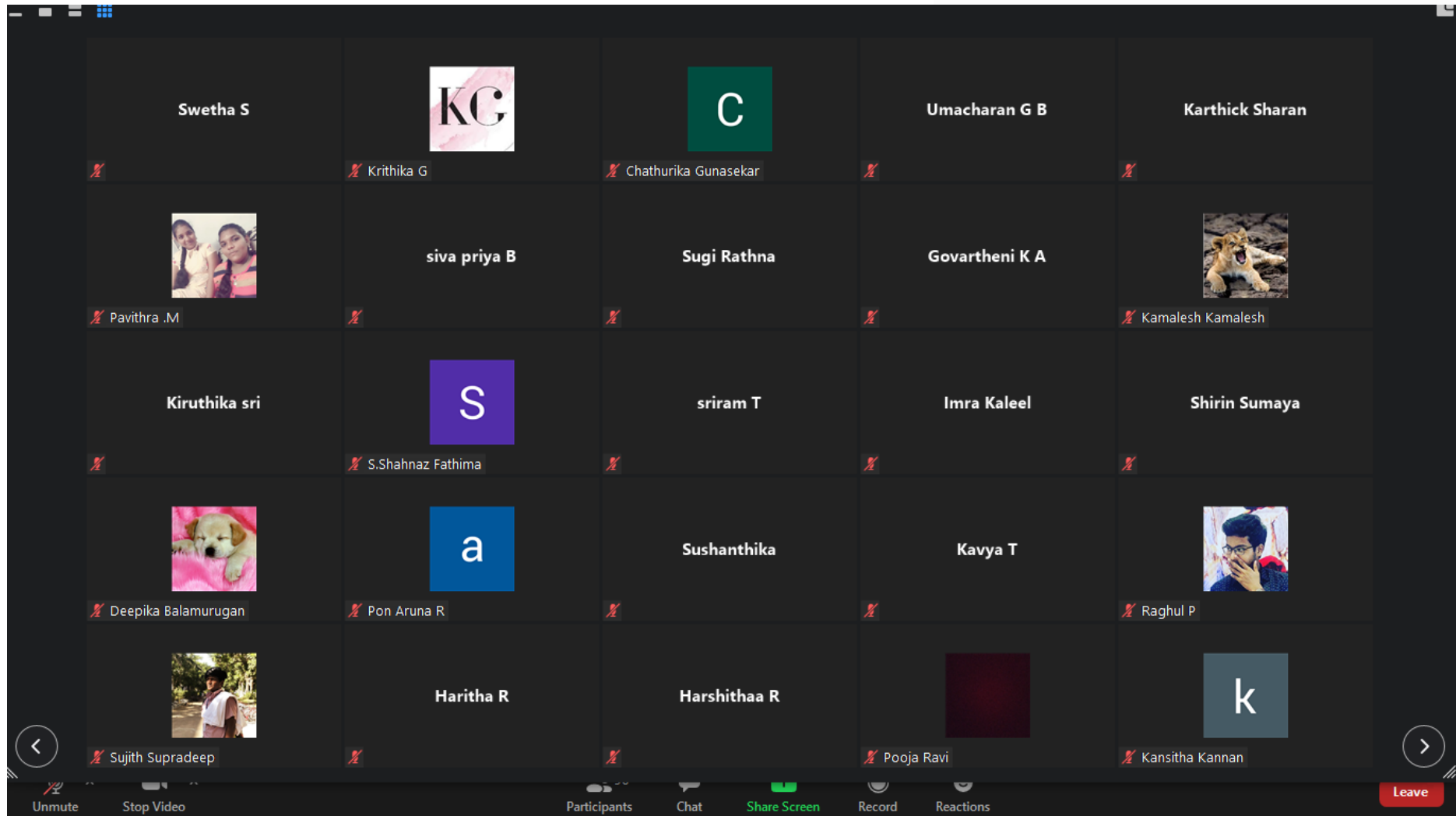
Reactions

Leave



 Rakshana	 Ria Parashar	 Sangeetha Mahendran	 Janani Ck	 Lakshmi Priya
 Udhuma Shabika S	 Rishi Bala	 Anandh S	 Lincy Jenisha	 Shreya Subramanian
 Lakshana Dhyaneswari	 AlaguPriyadharshni Ka	 Suweadha K	 PadmaPriyadarsini	 Malavika Raja
 Gladson Samuel	 Afreen Hassan	 Riyukta Talupur	 Akshya Ramanujam	 Janani K
 Lisha Krishnasamy	 Gayathri P	 Janani J	 Gayathri Sathiyamoorthy	 Joshini.M

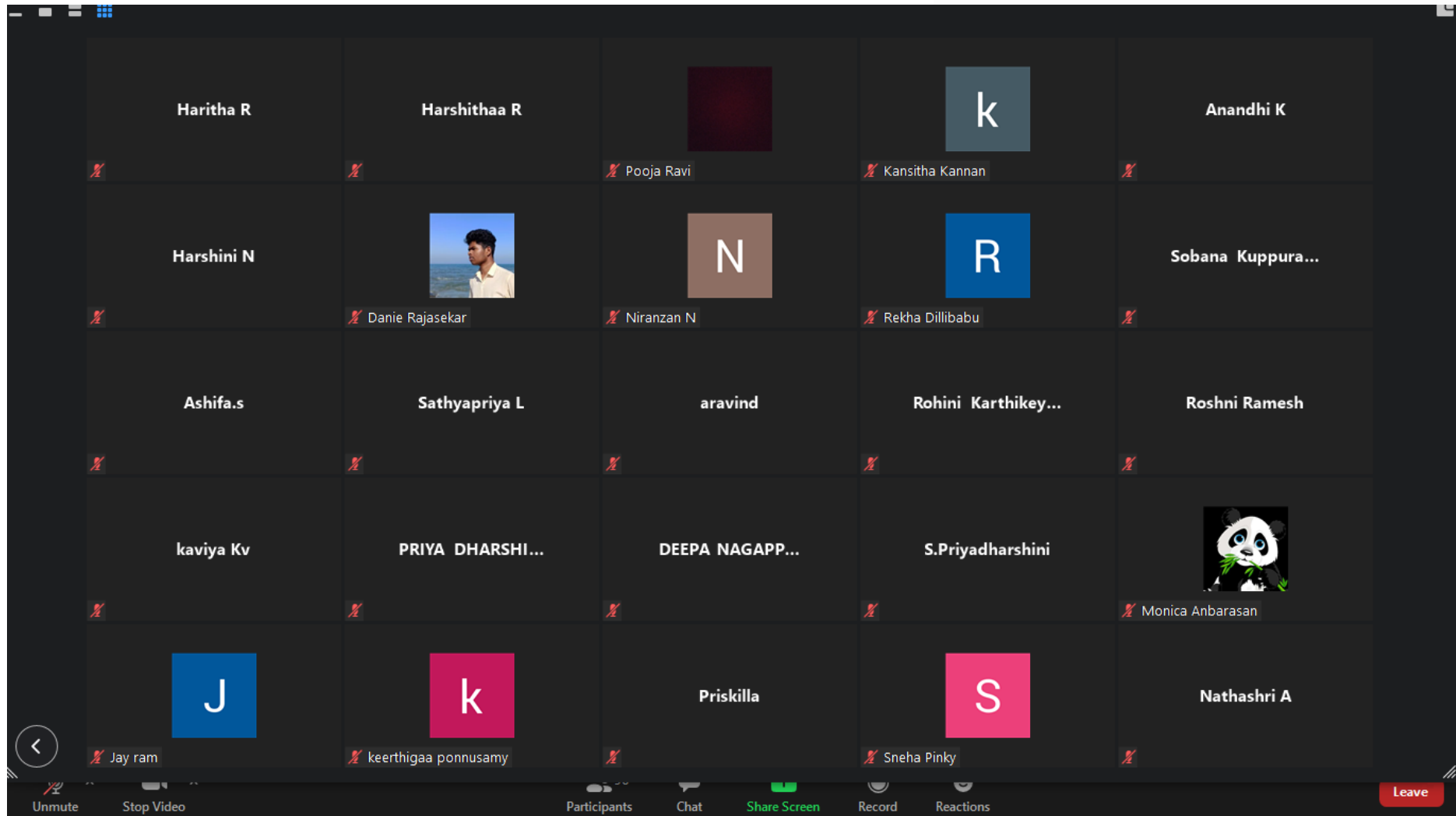
Unmute Stop Video Participants Chat Share Screen Record Reactions Leave



A Zoom meeting grid displaying 20 participants in a 4x5 layout. Each tile shows a participant's name, a small profile picture or initials, and a red microphone icon indicating they are muted. Navigation controls are visible at the bottom.

Participant	Initials/Profile Picture	Muted
Swetha S	None	Yes
Krithika G	KG	Yes
Chathurika Gunasekar	C	Yes
Umacharan G B	None	Yes
Karthick Sharan	None	Yes
Pavithra .M	Profile picture of two women	Yes
siva priya B	None	Yes
Sugi Rathna	None	Yes
Govartheni K A	None	Yes
Kamalesh Kamalesh	Profile picture of a lion	Yes
Kiruthika sri	None	Yes
S.Shahnaz Fathima	S	Yes
sriram T	None	Yes
Imra Kaleel	None	Yes
Shirin Sumaya	None	Yes
Deepika Balamurugan	Profile picture of a dog	Yes
Pon Aruna R	a	Yes
Sushanthika	None	Yes
Kavya T	None	Yes
Raghul P	Profile picture of a man	Yes
Sujith Supradeep	Profile picture of a man	Yes
Haritha R	None	Yes
Harshithaa R	None	Yes
Pooja Ravi	None	Yes
Kansitha Kannan	k	Yes


Unmute Stop Video Participants Chat Share Screen Record Reactions Leave



Haritha R	Harshithaa R	Pooja Ravi	k	Anandhi K
Harshini N	Danie Rajasekar	Niranzan N	R	Sobana Kuppura...
Ashifa.s	Sathyapriya L	aravind	Rohini Karthikey...	Roshni Ramesh
kaviya Kv	PRIYA DHARSHI...	DEEPA NAGAPP...	S.Priyadharshini	Monica Anbarasan
Jay ram	keerthigaa ponnusamy	Priskilla	Sneha Pinky	Nathashri A

Unmute Stop Video Participants Chat Share Screen Record Reactions Leave

E – Learning Report for Theory and Practical Classes for BDS II Year

Date	24.06.2020
Subject	Microbiology
Department	Department of Microbiology
Time	9:30AM
Name of the Faculty	Dr Nirupa
Topic of the webinar	Sexually transmitted disease
No of students attended	92
E-Resource Platform	
Meeting ID	493 677 3461
Password	12134
Video Link	https://drive.google.com/file/d/1c_CvdK-y8vkBdRDnBaN8QMO5Xz3gSdnB/view?usp=drivesdk https://drive.google.com/file/d/1_ThimjFJ2KIMlfWtdyQdx3GsHtlfJ6wk/view?usp=drivesdk

SEXUALLY TRANSMITTED DISEASES



Dr. S. Nirupa
Professor in Microbiology
CHRI

www.pptinfo.com

SEXUALLY TRANSMITTED DISEASES

STDs - > 20 different infections that are transmitted through sexual intercourse & usually involves the organs involved alone

STIs – also includes other infections like HIV, HBV, etc. that may be transmitted during the

Microbiology C...

Causes

Bacteria :

- Neisseria gonorrhoeae
- Chlamydia trachomatis
- Ureaplasma urealyticum
- Calymmatobacterium granulomatis
- Treponema pallidum
- Haemophilus ducreyi
- Gardnerella vaginalis



www.pptinfo.com

Causes

Viruses

- HSV
- HPV
- Pox like viruses

Fungi

- Candida albicans

Microbiology C...

DONOVANOSIS-Lab diagnosis

- Biopsy material obtained from edge of the base of the ulcer is crushed & stained by Wright's or Giemsa stain- **bipolar staining rods within cystic spaces inside macrophages**



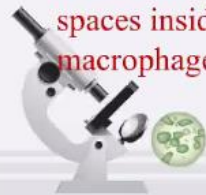

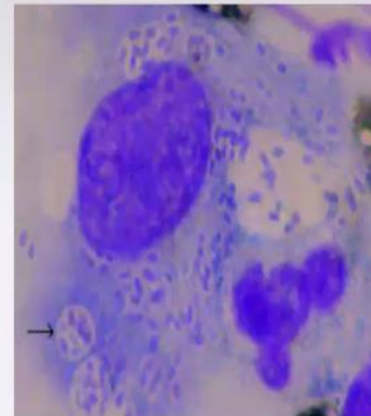

www.fppt.info

LYMPHOGRANULOMA VENEREUM

- Caused by Chlamydia trachomatis L1,2,3
- Primary lesion – unnoticed
- Secondary lesion- inguinal bubo in men



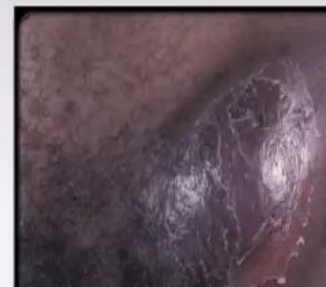

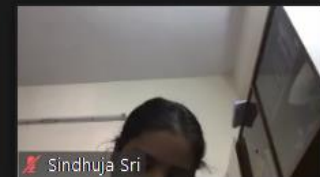

Sindhujha Sri

Participants (93)

Find a participant

SR

Swethaa Ravichandran (Me)

MC

Microbiology Chettin... (Host)

Afreen Hassan

Akarna R

AR

Akshya Ramanujam

AK

AlaguPriyadharshni Kasinaathan

AN

Ameer Nisha

AS

Anandh S

A

Anandhi Arunachalam

AK

Anandhi K

A

aravind

A

Ashifa.s

BP

Bhavana Priyanka reddy

C

Chathurika Gunasekar

Invite

Unmute Me

Raise Hand

Participants (93)

Find a participant

DN

DEEPA NAGAPPAN

Deepika Balamurugan

GP

Gayathri P

Gayathri Sathiyamoorthy

GK

Govartheni K A

HR

Haritha R

H

Harshini N

HR

Harshithaa R

HE

Hyma Edward

IK

Imra Kaleel

Janani Ck

Janani J

JK

Janani K

J

Jay ram

Invite

Unmute Me

Raise Hand

Participants (93)

Find a participant

J

Joshini.M

Kamalesh Kamalesh

k

Kansitha Kannan

KK

kaviya Kv

KT

Kavya T

k

keerthigaa ponnusamy

KS

Kiruthika sri

KC

Krithika G

L

Lakshana Dhyaneswaran

LS

Lakshikha sree

Lakshmi Priya

LJ

Lincy Jenisha

Lisha Krishnasamy

LS

Lovisha Seles

Invite

Unmute Me

Raise Hand

Participants (93)

Find a participant

MR

Malavika Raja

Marajitha Devi M

Max Million

Monica Anbarasan

Nandhini Devi

NA

Nathashri A

N

Niranzan N

P

PadmaPriyadarshine

Pavithra .M

PI

Perarivalan I

a

Pon Aruna R

PV

Prithivraj V

PD

PRIYA DHARSHINI.C

P

Priya Sriram

Invite

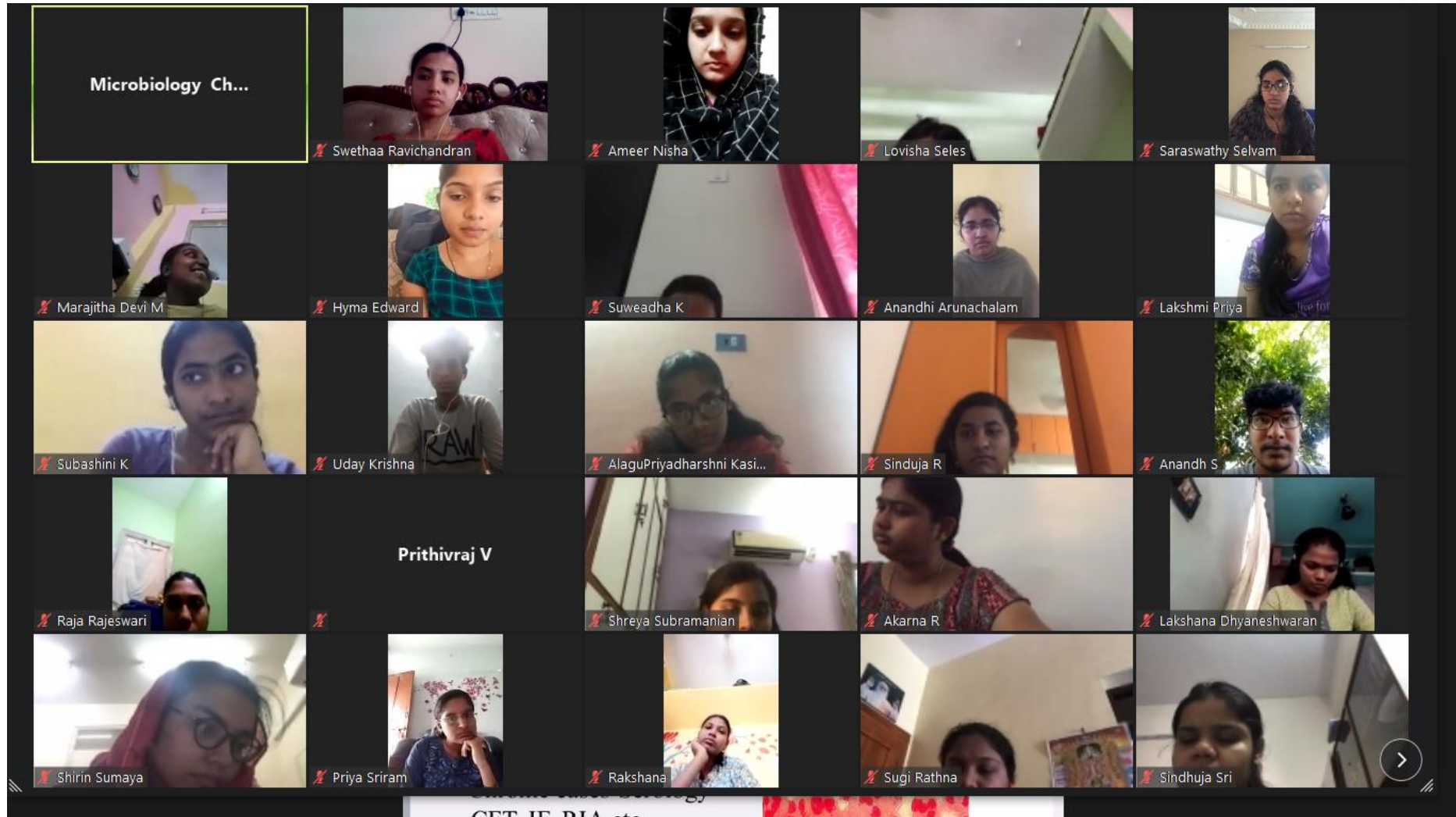
Unmute Me

Raise Hand









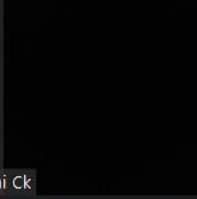

The image displays three side-by-side screenshots of the Zoom 'Participants' window, illustrating the state of a group of 93 participants. Each window has a search bar at the top and a list of participants below, each with a profile picture, name, and status icons (mute, video, hand).










- Left Screenshot:** All 12 visible participants are muted (red slash icon) and have their hands raised (hand icon).
- Middle Screenshot:** All 12 visible participants are unmuted (speaker icon) and have their hands raised (hand icon).
- Right Screenshot:** All 12 visible participants are muted (red slash icon) and have their hands raised (hand icon).












At the bottom of each window, there are three buttons: 'Invite', 'Unmute Me', and 'Raise Hand'.



A screenshot of a Zoom meeting grid. The top-left tile is a title slide for 'Microbiology Ch...'. The grid contains 25 participant tiles, each with a video feed and a name label. The participants are arranged in a 5x5 grid. The names are: Swethaa Ravichandran, Ameer Nisha, Lovisha Seles, Saraswathy Selvam, Marajitha Devi M, Hyma Edward, Suweadha K, Anandhi Arunachalam, Lakshmi Priya, Subashini K, Uday Krishna, AlaguPriyadharshni Kasi..., Sinduja R, Anandh S, Raja Rajeswari, Prithivraj V, Shreya Subramanian, Akarna R, Lakshana Dhyaneswaran, Shirin Sumaya, Priya Sriram, Rakshana, Sugi Rathna, and Sindhuja Sri. A navigation arrow is visible in the bottom-right corner of the grid.

 Ameer Nisha	 PadmaPriyadarshine	 Max Million	 Lincy Jenisha	 Ria Parashar
 Perarivalan I	Sanjna Narendran	Malavika Raja	Rohini Karthikey...	Roshni Ramesh
 Janani J	Sandhya Selvaku...	Bhavana Priyank...	 Rekha Dillibabu	 Kamalesh Kamalesh
 S.Shahnaz Fathima	Lakshikha sree	Swetha S	Nathashri A	kaviya Kv
S.Priyadharshini	Udhumal Shabik...	 Monica Anbarasan	 Janani Ck	 Pavithra .M

 Pavithra IM	Akshya Ramanuj...	Riyukta Talupur	Rishibala	 Ashish Suresh
 Krithika G	Sobana Kuppura...	Imra Kaleel	 Sneha M.S.	 Harshini N
Govartheni K A	 Kansitha Kannan	Harshithaa R	 Deepika Balamurugan	 Chathurika Gunasekar
Kavya T	Gayathri P	Janani K	 Niranzan N	 Pon Aruna R
 Afreen Hassan	Haritha R	Karthick Sharan	aravind	DEEPA NAGAPP...

 Niranzan N	 Pon Aruna R	 Afreen Hassan	Haritha R	Karthick Sharan
aravind	DEEPA NAGAPP...	PRIYA DHARSHI...	 Raghu P	 Gladson Samuel
Sathyapriya L	Joshini.M	Ashifa.s	 Jay ram	 Sujith Supradeep
 keerthigaa ponnusamy	 Sneha Pinky	 Lisha Krishnasamy	 Gayathri Sathiyamoorthy	Sushanthika
Anandhi K	sriram T	 Nandhini Devi	Sandhya	Kiruthika sri