

**Department of Conservative Dentistry &
Endodontics**

**Classes held from 18th to 20th May 2020 for
BDS IV Year**

Clinical Posting Discussion

Sl No	Date	Topic	Faculty Name	No of Participants
1.	01-06-2020	IA Exam	-	
2.	02-06-2020	IA Exam	-	
3.	03-06-2020	Retro filling	Dr Sadasiva	14
4.	04-06-2020	IA Exam	-	
5.	05-06-2020	IA Exam	-	
6.	06-06-2020	Bleaching	Dr Anupama	14

THEORY

Sl No	Date	Topic	Faculty Name	No of Participants
1.	02-06-2020	IA Exam	-	-
2.	04-06-2020	IA Exam	-	-

Department of Conservative Dentistry & Endodontics

Attendance Report

Date: 03.06.2020

IVB.D.S. (2016-17Batch)

Staff: Dr K Sadasiva.

Timings: to 11.00 AM -12.00 Noon

Sadasiva is inviting you to
a scheduled Zoom meeting.

Posting Discussion –IVB.D.S.

<https://us04web.zoom.us/j/78460737952?pwd=Z21KRDFIUzMyZ3lnTStlK0lsU1VwQT09>

Meeting Id: 784 6073 7952

Password: 4Fuve2

No of students participated: 14



Chettinad
Dental College & Research Institute





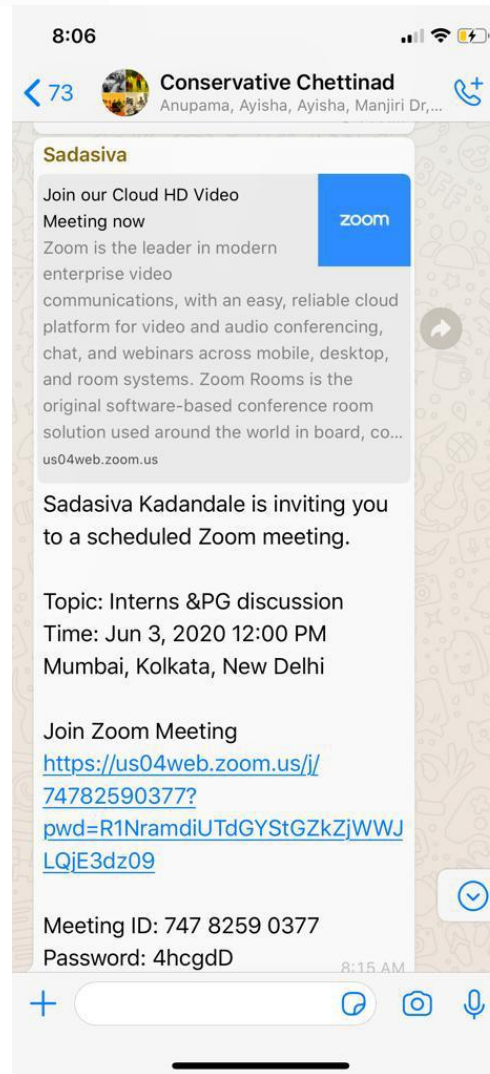

Chettinad
Dental College & Research Institute



Chettinad
Dental College & Research Institute

Retrofilling

Dr.K.Sadasiva
Professor,
Dept of Conservative Dentistry & Endodontics

00:03:24



Rakshanaa J...



Shweta Ranjith



Santra Joseph



Shindhuja N



Sadasiva Kadan...



Ram Prasath



Chettinad
Dental College & Research Institute

Participants (18)

Find a participant

	Ayisha Siddiqua		
	Manjiri Honap		
	Rakshanaa Jeevan		
	Ram Prasath		
	Ramu		
	Ranjani Srinivasan		
	sanjana		
	Santra Joseph		
	Sathiya Ganesan		
	Shindhuja N		
	Shivani Sivaramakrishnan		
	shruthi priya		
	Shweta Ranjith		
	Sneha D		
	Sreeram		

Invite

Unmute Me

Raise Hand



Chettinad
Dental College & Research Institute

Participants (18)

Find a participant

Participant Name	Audio Icon	Video Icon
Sai Aditiya (Me)		
Sadasiva Kadandale (Host)		
Anupama R		
Ayisha Siddiqua		
Manjiri Honap		
Rakshanaa Jeevan		
Ram Prasath		
Ramu		
Ranjani Srinivasan		
sanjana		
Santra Joseph		
Sathiya Ganesan		
Shindhuja N		
Shivani Sivaramakrishnan		
shruthi priya		

Invite Unmute Me

Windows taskbar: 11:39 03-06-2020

8:07

E- BATCH (ENDODONTICS)
Anupama, Manjiri Dr, Manu Unnikrishnan, S...

+91 99404 71383 ~Shweta ❤️


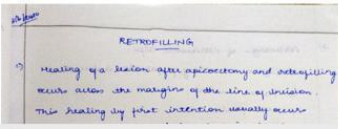

Healing of a lesion after apicoectomy and retrofilling occurs along the margins of the line of resolution. This healing by first intention usually occurs.

pdf Shweta Ranjith osce.pdf
2 pages • 1.2 MB • pdf 3:56 PM

+91 96008 98747 ~Ramu ❤️


Healing of a lesion after apicoectomy and retrofilling occurs along the margins of the line of resolution. This healing by first intention usually occurs. It depends on the whole system.

pdf ramu endo test.pdf
2 pages • 538 KB • pdf 4:15 PM

+91 79047 09521 ~sindhu

3-4-2020
Retrofilling
1. Apicoectomy = root end surgery - endodontic surgical procedure in which root apex is cut, root end cavity prepared and filled with root end filling material.
2. Clinical healing is based on the presence of signs and symptoms such as pain, sinus tract, swelling, apical periodontitis, tenderness on palpation or percussion.

pdf Shindhuj.N endo9.pdf
2 pages • 566 KB • pdf 4:22 PM

+91 70102 96327 ~Shivani

8:07

OBJECTIVE STRUCTURED CLIN...

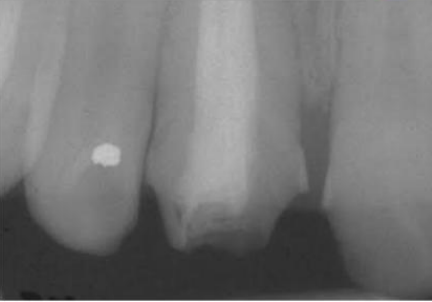

Case scenario 3: What are the advantages of ultrasonic tips in retro preparation .Add a note on microendodontic surgery for using the same.

3 | Page

8:07



OBJECTIVE STRUCTURED CLIN...



OBJECTIVE STRUCTURED CLINICAL
EXAMINATION
TOPIC – ROOT END FILLING/
RETROFILLING

CASE SCENARIO-1

1) How does the lesion heal after apicoectomy & retrofilling?
What are the advantages of retrofilling?



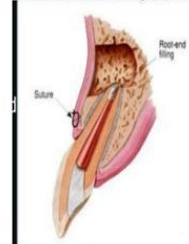

CASE SCENARIO 2 – Kindly make the interpretation of the radiograph. Enumerate the findings and comment about the radioopaque structure in the apex.





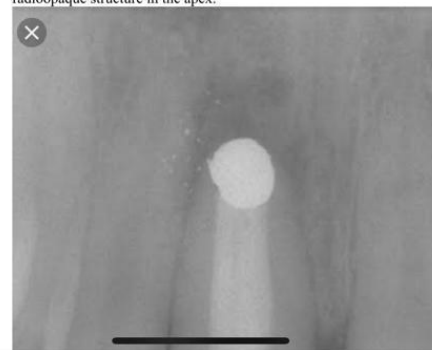

Recording

You are viewing Sadasiva Kadandale's screen
Less than 1 minute

View Options

00:39:23

Speaker View

Exit Full Screen

Post-Op



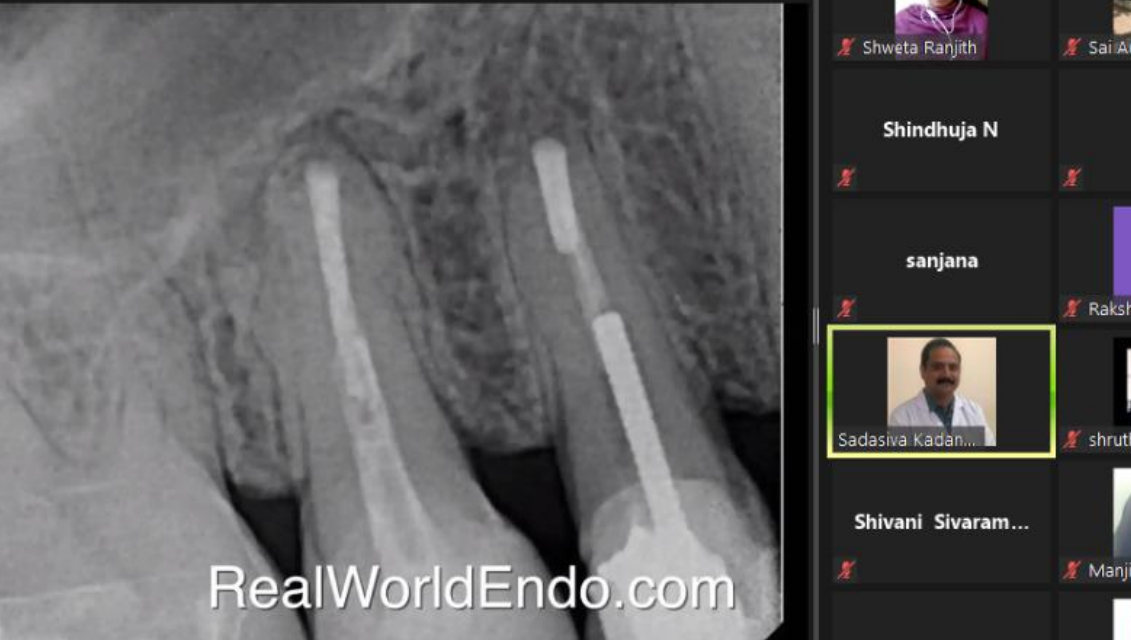

RealWorldEndo.com

Shweta Ranjith

Sai Aditiya

Ram Prasath

Shindhuja N

Ramu

Sathiya Ganesan

sanjana

Rakshanaa J...

Santra Joseph

Sadasiva Kadan...

shruthi priya

Ayisha Siddi...

Shivani Sivaram...

Manjiri Honap...

Anupama R

Sreeram

Sneha D

Ranjani Srinivasan

Leave

Unmute

Start Video

Participants 18

Chat

Share Screen

Record

Reactions



Chettinad
Dental College & Research Institute

Recording

00:27:40

Apicoectomy with retro preparation and Biodentine obturation.

  **PERFENDO**
BLOGSPOT.COM



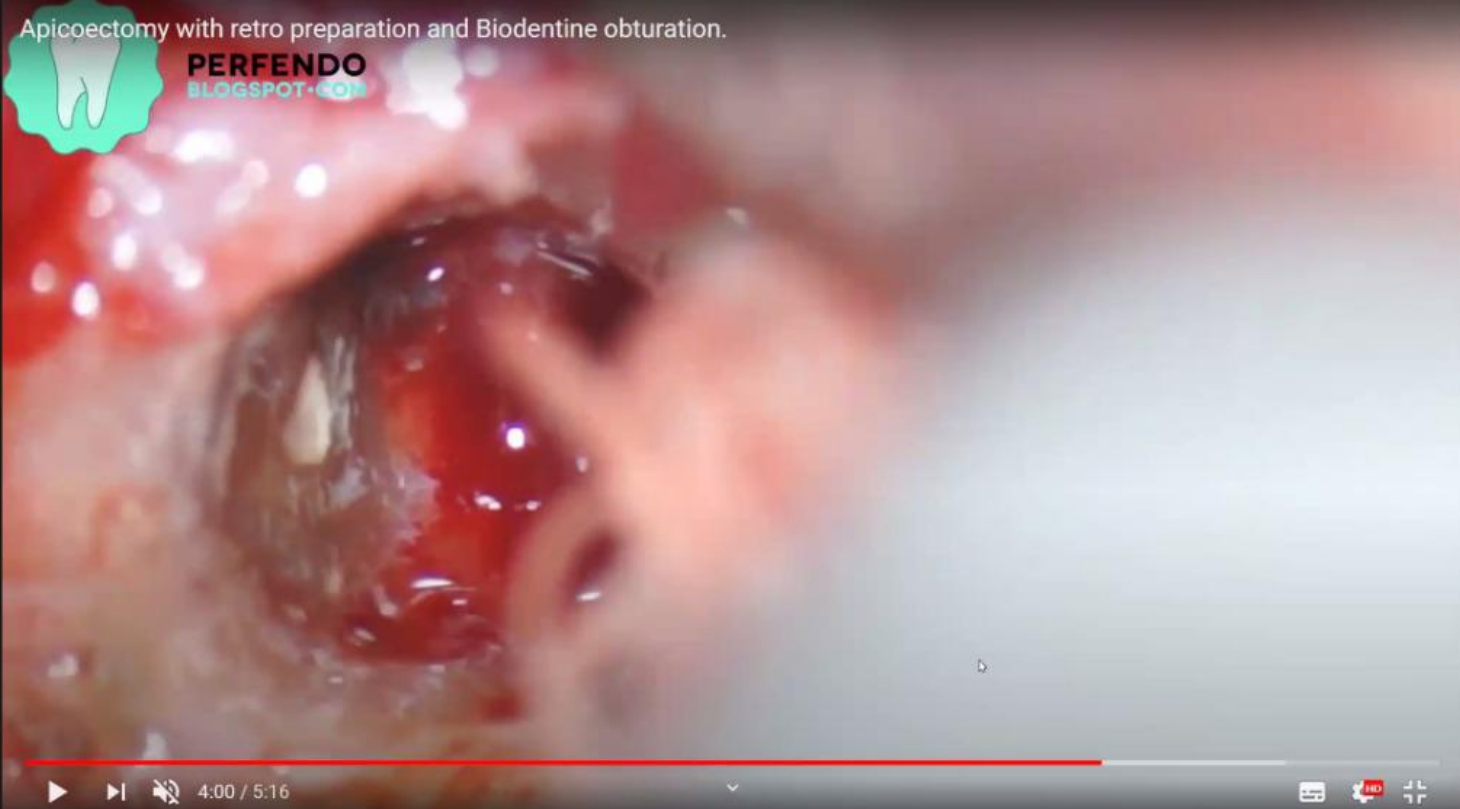

4:00 / 5:16



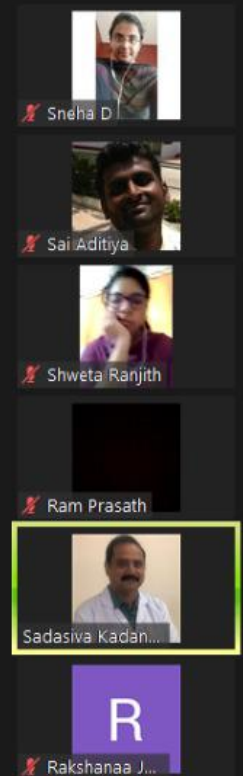

-   Sneha D.
-   Sai Aditya
-   Shweta Ranjith
-   Ram Prasath
-   Sadasiva Kadan...
-   Rakshanaa J...



Chettinad
Dental College & Research Institute

Recording

You are viewing Sadasiva Kadandale's screen

View Options

00:06:22

Show Self View

Speaker View

Exit Full Screen

Sequence in Retro filling/ Root end filling

Retro filling

Apicoectomy

Root canal treatment

Rakshanaa J...

Shweta Ranjith

Jesus Loves You

Santra Joseph

Shindhuja N

Sadasiva Kadan...

Ram Prasath

Unmute

Start Video

Participants 18

Chat

Share Screen

Record

Reactions

Leave





Recording

You are viewing Sadasiva Kadandale's screen

View Options

00:08:41

Show Self View

Speaker View

Exit Full Screen

ENDODONTIC SURGERY



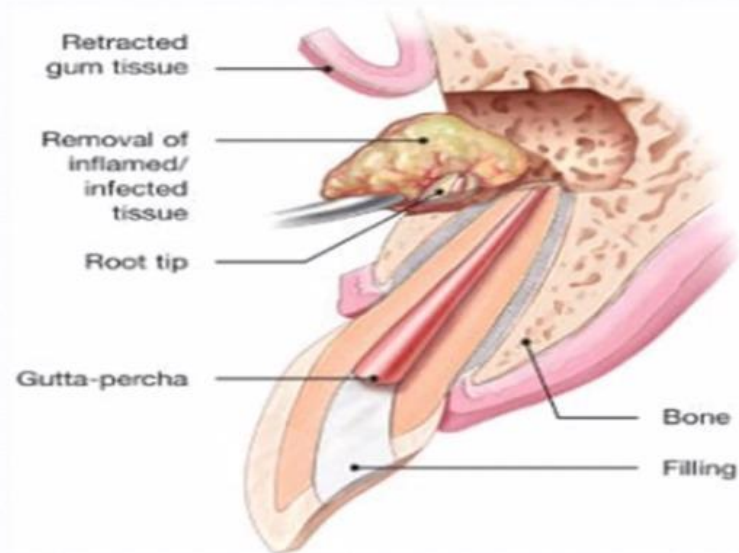

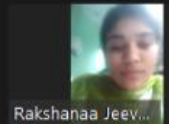

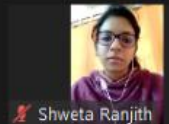

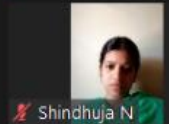

Unmute

Start Video

Participants 18

Chat

Share Screen

Record

Reactions

Leave



Chettinad
Dental College & Research Institute



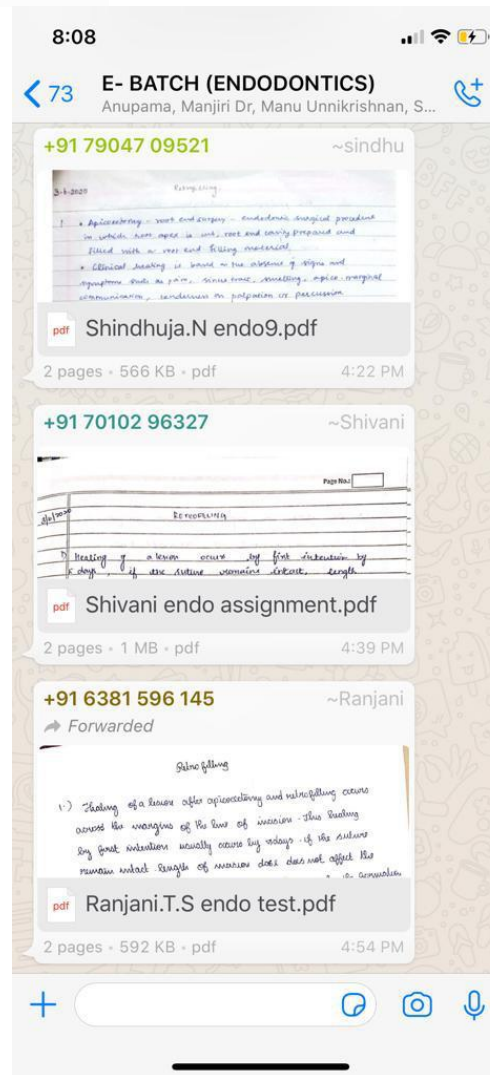

E – Learning Report for Practical Classes for BDS IV Year

Date	06-06-2020
Subject	Conservative Dentistry & Endodontics
Department	Conservative Dentistry & Endodontics
Time	11: 15 AM
Name of the Faculty	Dr Anupama R
Topic of the webinar	Bleaching
No of students attended	12
E-Resource Platform	

Meeting ID	610 703 8974
Password	809176
Zoom Link	https://us04web.zoom.us/j/6107038974?pwd=TUZRR2xRQWdiOTlCc3NnNFRCbEovQT09

INTRINSIC TOOTH DISCOLLORATION: (causes & colours)

Intrinsic Factor	Colours
Dentinogenesis Imperfecta	Yellow or grey-brown
Amelogenesis Imperfecta	Yellow-brown
Dental Fluorosis	Opaque white-yellow-brown patch
Sulphur Drugs	Black staining
Tetracycline	Grey-brown to yellow-brown
Ochronosis	Brown
Hyperbilirubinemia	Yellow-green to blue-brown & grey
Erythropoietic porphyria	Red or brown

Extrinsic Tooth Discolouration: causes & colours

Extrinsic Factors	Characteristics
Chromogenic bacteria stains	Green, black-brown & orange
Tobacco	Black, brown
Amalgam	Black, grey
Medicaments	Silver-nitrate: Grey black Stannous-fluoride: Black brown Chlorhexidine: Black brown
Food & Beverages	Coffee, tea, wine etc.; colour of food items
Iron	Black cervical discolouration



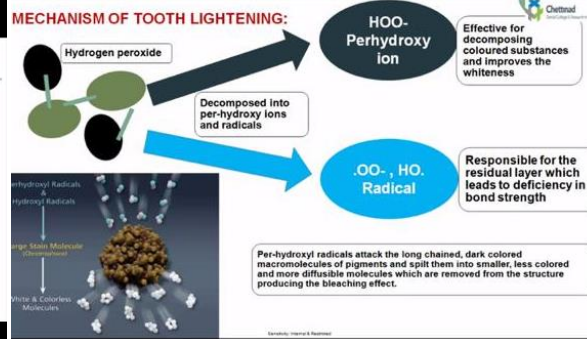

Close Participants (19)

Search

- S Sreeram (me)
- Anupama R (Host)
- Anupama R
- a Ayisha Siddiqua
- Manjiri Honap
- MU Manu Unnikrishnan
- R Rakshanaa Jeevan
- Ram Prasath
- R Ramu
- RS Ranjani Srinivasan
- Sadasiva Kadandale

Invite

11:20 4G

[Close](#) **Participants (19)**

- Ram Prasath
- Ramu
- Ranjani Srinivasan
- Sadasiva Kadandale
- Sai Aditiya
- sanjana
- Santra Joseph
- Shindhuja N
- Shivani Sivaramakrishnan
- shruthi priya
- Shweta Ranjith
- Sneha D

[Invite](#)

